



3 1761 04012 5072

Handle with

EXTREME CARE

This volume is damaged or brittle
and **CANNOT** be repaired!

- photocopy *only if necessary*
- return to staff
- *do not* put in bookdrop

Gerstein Science Information Centre

QM

141

B52

1902

c. 1

BMED

EX-LIBRIS


A. C. HENDRICK

M.A., F.R.C.S.E.

A & P.
#13.

~~59~~
29

LIGAMENTS



Digitized by the Internet Archive
in 2008 with funding from
Microsoft Corporation

A. C. Henderson

LIGAMENTS

THEIR

NATURE AND MORPHOLOGY

BY

J. BLAND-SUTTON

Third Edition

LONDON:

H. K. LEWIS, 136 GOWER STREET, W.C.

1902

SEEN BY
PRESERVATION
SERVICES



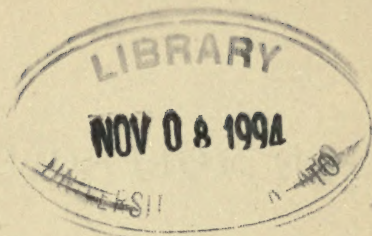

PRINTED BY
H. K. LEWIS, 136 GOWER STREET
LONDON, W.C.



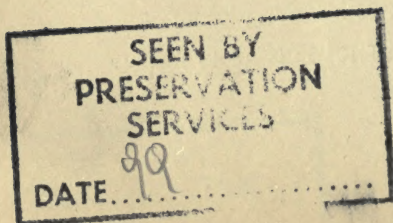

PREFACE.

WHEN considering the desirability of issuing a second edition of this little book I sought the advice of some anatomical teachers whose judgement I valued; they assured me that students find it useful and recommended me to keep it in print. The soundness of their opinions is shown by the necessity for a third edition.

It is a fact of very great interest to me that many ligaments and apparently useless fibrous structures could be compelled to testify concerning man's mammalian kinship and descent. One candid friend assures me that the only fault he can find with the book, is that it inveigles students from the study of practical human anatomy. This means metaphorically that I induce him "to play with the sweets instead of seriously partaking of the solids at the feast." If this be so the fault rests with the teachers rather than with me.

J. BLAND-SUTTON.

June, 1902.



CONTENTS.

CHAPTER I.

	PAGE
THE NATURE OF TENDONS AND LIGAMENTS	I

CHAPTER II.

ANOMALOUS MUSCLES IN RELATION TO LIGAMENTS	9
--	---

CHAPTER III.

THE MORPHOLOGY OF APONEUROSES AND FASCIAE	16
---	----

CHAPTER IV.

MIGRATION OF MUSCLES IN RELATION TO LIGAMENTS	24
---	----

CHAPTER V.

THE LIGAMENTS OF THE KNEE JOINT	31
---	----

CHAPTER VI.

THE ANTERIOR ANNULAR LIGAMENTS OF THE ANKLE	38
---	----

CHAPTER VII.

THE LIGAMENTS OF THE PECTORAL GIRDLE	48
--	----

CHAPTER VIII.

THE LIGAMENTS OF THE PECTORAL GIRDLE (<i>continued</i>)	56
---	----

CHAPTER IX.

THE LIGAMENTS OF THE HIP JOINT AND PELVIS . . .	PAGE 66
---	------------

CHAPTER X.

THE LIGAMENTS OF THE LARYNX	78
---------------------------------------	----

CHAPTER XI.

THE LIGAMENTS OF THE VERTEBRAL COLUMN	85
---	----

CHAPTER XII.

THE LIGAMENTS OF THE VERTEBRAL COLUMN (<i>continued</i>) . . .	94
--	----

CHAPTER XIII.

EXAMPLES OF METAMORPHOSIS AND REGRESSION OF MUSCLES FROM LOWER VERTEBRATES	98
---	----

LIGAMENTS:

THEIR

NATURE AND MORPHOLOGY.

CHAPTER I.

THE NATURE OF TENDONS AND LIGAMENTS.

JOINTS and ligaments have long been a dry study with students, but the following pages will serve to show that some of the most important processes of evolution may be inculcated by an earnest study of these apparently uninteresting bands. The more important ligaments of the body are derived from the metamorphosis and regression of muscles; others are due to the degeneration of osseous and cartilaginous tissues.

Morphological problems of the greatest interest may centre around a band of fibrous tissue, whilst in the immediate neighbourhood, ligaments abound of functional value, but of no interest to the morphologist.

To sort out from among the enormous heap of structures known as ligaments, those which can boast a noble descent, and trace the history of their downfall, is the object of the present treatise. Attention will also be devoted to those tracts of fibrous and tendinous tissues known as aponeuroses.

Metamorphosis of muscle.—Anyone dissecting an amphibian or reptile for the first time, will be impressed with the small amount of tendon entering into the compo-

sition of the muscles. This becomes more marked when the muscular system of an amphibian is compared with that of a high mammal. Muscle and tendon have too long been regarded as distinct tissues; the arrangement of the fibres in tendon strongly recalls those of the fasciculi in the belly of a muscle. It is very difficult to determine how the muscle and tendon are joined, or by what means the union is brought about, for the parts become insensibly blended. The formation of tendon from muscle may be traced in the psoas magnus, for in the infant it is almost devoid of tendon. Ledwich pointed out that the omohyoid has no intermediate tendon until the twentieth year.

The position of tendons has an important bearing on this question:—As a rule they are situated at the extremities of muscles where contractile tissue has little opportunity of exerting itself advantageously, *e.g.*, the long tendon of the biceps at the shoulder, the elongated tendons of the flexors and extensors of the fingers and toes. When a tendon develops in the centre of a muscle, as in the digastric of man, it is usually in a situation where muscular tissue would be of little avail. When a muscle is so situated that its contractile power can be brought into play throughout its whole length, it may remain muscular in structure from origin to termination, as in the case of the intrinsic and extrinsic muscles of the tongue. If one or both extremities of a muscle fail to act to full advantage, the reason for the existence of such a tissue fades, and the ends metamorphose into tendons to play an important part nevertheless as passive agents. Physiologists agree that voluntary muscle fibre is to be regarded as one of the master-tissues of the animal body. To maintain such highly specialised structure in good condition the frequent exercise of its function is necessary. Parts frequently used are, as a rule, abundantly supplied with blood, for healthy performance of function depends on the organ being adequately nourished. If these premises be

correct then the conclusions which must necessarily follow are these:—The ends of certain muscles are badly situated to exert their full contractile power, or, on account of modification in the creature's habits, portions of, and in some cases whole muscles become rarely used or rendered inoperative. Loss of function leads to diminished blood supply, decrease in the amount of nutrition ends in degradation of tissue. The converse of this leads to hypertrophy. The ends of muscles, when compared with the central portions, are passive; they need little blood supply, and become in consequence, *metamorphosed into tendon*. The active central parts are often called into play, are well nourished and increase in size and quality. A very good illustration of this presents itself in the biceps flexor cubiti.

If the muscle to which the tendon belongs is one frequently exercised as in the case of the gastrocnemius and soleus, the attached tendon contains a very large amount of elastic tissue. Whole muscles may be replaced by tendon, *e.g.*, the *flexor sublimis muscle* in the mole is represented by an enormous tendon, thicker than the ulna: the auriculo-ventricular valves are muscular in the embryo, but later metamorphose into tendinous tissue. The right ventricle of the bird's heart contains a muscular valve, and in a mammal, the echidna, the same condition prevails. Ogle observed a patch of muscular tissue in the anterior segment of the mitral valve of a man's heart. This patch was about a centimetre in diameter and resembled under the microscope the natural tissue of the heart.

Regression of muscle.—When a muscle degenerates either from morphological or pathological causes, the amount of contractile tissue is diminished, and the parts take on the character of fibrous tissue and become ligament. This change may conveniently be referred to as *regression*.

These two processes *metamorphosis* and *regression*, assisted by a singular change of position in muscles known as

migration, which will be considered in detail later, have been most active in providing ligaments in the limbs.

The view that tendon results from the metamorphosis of muscle receives great support from the fact that nerves terminate in them by end-organs something like those of muscle. These curious terminations have been especially studied by Golgi. They seem to be most numerous near the muscular insertion. They may form peculiar reticulated plates of primitive fibrillæ, or end in structures recalling the end-bulbs found in the conjunctiva.

The question of the relation of muscles, tendons, ligaments and nerves has a practical bearing, inasmuch as it affords an anatomical explanation of the knee-jerk phenomenon so familiar to school boys, which when used by the physician becomes an example of "philosophy in sport made science in earnest."

Degeneration of osseous and cartilaginous tissues.—Ligaments arising by this method occur with greatest frequency in the axial skeleton and pectoral girdle. As a very large portion of what is to follow in the succeeding chapters is devoted to the consideration of this question, it will be unnecessary to give many illustrations in this chapter, but it may be mentioned as a further inducement to those who are inclined to prosecute the further study of this question, that the inquiry will carry the investigator into some of the most fascinating regions of morphological science, and convince them that "morphology is the very soul of anatomy."

As examples of ligaments arising from the degeneration of bone or cartilage, the following are furnished by the human skeleton:—

1. The supra-condyloid foramen.
2. The supra-trochlear foramen.
3. The biceps foramen.
4. The supra-scapular notch.
5. The stylo-hyoid ligament.

6. The speno-mandibular ligament.

1. *The Supra-Condylod Foramen*.—In many carnivora, rodents, lemurs, &c., there exists above the internal condyle (epitrochlea) of the humerus, a bony tunnel known as the supra-condylod foramen. This transmits, as a rule, the median nerve and the brachial artery.

In the young lion at birth, as in the foetal cat, the foramen is in part formed by an outgrowth from the diaphysis, as well as by an upgrowth from the epiphysis, as in fig. 1*b*. In man the most frequent condition of this



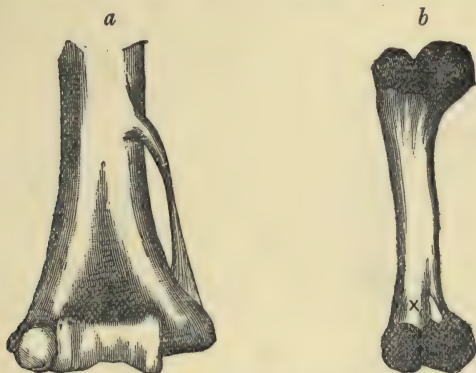

FIG. 1.—*a*. The supra-condylod process and ligament of the humerus. *b*. The humerus of a lion at birth; *x*, the supra-condylod foramen.

foramen when existing, is to have the upper part of the ring formed by an osseus outgrowth from the humeral shaft, named the supra-condylod process; the lower part of the ring is completed by a band of fibrous tissue extending to the internal condyle. From this ligament the uppermost fibres of the *pronator radii teres* muscle arise (fig. 1*a*).

2. *The Supra-Trochlear Foramen*.—The olecranon and coronoid fossæ of the humerus are usually separated from each other by a thin translucent septum of bone. Not infrequently this septum presents a central circular per-

foration in macerated specimens. This hole is known as the supra-trochlear foramen. When the parts are studied in unmacerated specimens, the foramen is filled with a firm fibrous diaphragm. As the supra-trochlear foramen is constant in many mammals, *e.g.*, the dog, the student can easily verify for himself the presence of this diaphragm.

3. *The Biceps Foramen*.—In man the long tendon of the biceps plays in a groove at the upper end of the humerus; in him, as in some carnivora (lion, tiger, puma, bear) this groove is arched over between the greater and lesser



FIG. 2.—Upper end of the humerus of a Gibbon showing the biceps foramen (Brodie).



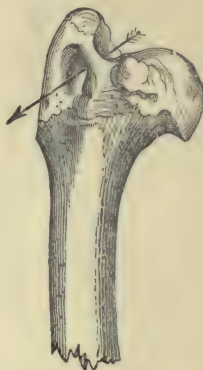

FIG. 3.—Upper end of the humerus of *Moschus* showing the biceps foramen (Brodie).

tuberosities by a broad band of fibrous tissue, the transverse humeral ligament (fig. 2). In the musk deer (*Moschus moschiferous*) this ligament is replaced by a bridge of bone (fig. 3). In the mole (*Talpa europæa*) the biceps tendon is lodged in a completely osseous tunnel (Austin Freeman).*

4. *The Supra-Scapular (Coraco-Scapular) Foramen*.—The notch in the upper border of the scapula which transmits

* *Journal of Anatomy and Physiology*, vol. xx., p. 206.

the supra-scapular nerve and occasionally the artery, is usually converted into a foramen by a band of fibrous tissue known as the transverse ligament of the scapula. This band is frequently replaced by bone, a condition characteristic of sloths (fig. 4).

I have been able to study the formation of the complete bony foramen in the young ant eater (*Myrmecophaga jubata*). In this mammal the foramen is composed in part by the body of the scapula and completed by the coracoid process, thus affording an example in the limbs of the formation of a nerve foramen by two centres of ossification, a condition of things almost constant in the skull.

As the supra-scapular notch is formed in part by the

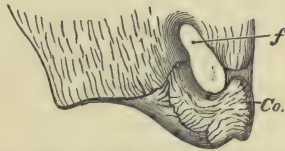

FIG. 4.—The glenoid portion of the scapula of an immature Sloth. To show the morphology of the coraco-scapular or supra-scapular foramen. *f*. Coraco-scapular foramen; *Co.* Coracoid (after Howes).

scapula and coracoid process in man and other mammals, it would be far more convenient to refer to it by the name it bears in comparative anatomy—the coraco-scapular foramen.

5. *The Stylo-Hyoid Ligament.*—This structure stretches from the styloid process to the lesser cornu of the hyoid bone: it results from the degeneration of the cartilage forming the hyoid bar. The proximal end becomes the incus and the styloid process, the distal fuses with the thyroid bar to form the basi-hyal. The stylo-hyoid ligament represents the long epi-hyal of ruminants, &c.

6. *The Spheno-Mandibular Ligament.*—This, commonly known as the “long internal lateral ligament of the lower

jaw" is the persistent representative of the Meckelian (mandibular) cartilage.

The clavicle which is in man composed of dense bone, becomes in some mammals almost reduced to a fibrous band. In some the extremities persist as bone; in others the central piece is bone, but the extremities are represented by ligament.

Among birds, a similar condition may be noticed, and in some parrots (*Platycercus*) the clavicle or furcula is represented by ligament with a small process of bone at the coracoid extremities.

The morphological identity of tracts of fibrous tissue in one vertebrate with bone in another may be illustrated by the following examples:—

Among reptilians we find a curious anomaly, for some turtles have the temporal fascia, so conspicuous in man, replaced by a layer of stout bone, and many students on examining a turtle's skull for the first time have been puzzled by the extensive compartment on each side of the true skull, which lodges the temporal muscle. A similar condition exists in the frog (*Pelobates cultripes*). The only mammal in which a similar arrangement exists, is the singular African rodent (*Lophiomys*).

In man, bones which are, as a rule, well formed, may be replaced by fibrous bands. Several examples have been reported in which the fibula has been in part (and in some entirely) replaced by a stout ligament from which muscles took origin. Many specimens have been observed in which the shaft of the first rib was replaced by a fibrous band extending from near the neck of the rib to the sternum.

CHAPTER II.

ANOMALOUS MUSCLES IN RELATION TO LIGAMENTS.

THE study of anomalous muscles has occupied the attention of many able anatomists, and the enormous number of recorded observations may be arranged in two groups:—

I. Supernumerary muscles.

II. Morphological variations in existing muscles.

I. **Supernumerary muscles.**—These are occasionally represented by bands of fibrous tissue. Of these the more easily observed examples are:—

1. The epitrochleo-anconeus.
2. The muscles of the coccyx.
3. The abductor of the fifth metatarsal.
4. The azygos pharyngis.
5. Flexor carpi radialis brevis.

In determining whether or no a given band of fibrous tissue represents a degenerate muscle it is necessary to satisfy the following rules:—

1. It must correspond with its presumed representative in origin and insertion.
2. The muscle should occasionally reappear as an anomaly in the human subject and replace the fibrous tissue.
3. Failing Rule 2, the muscle should assume a functional importance in other animals.

If Rules 1 and 2 be satisfied, the assumption that a given fibrous band represents the muscle is reasonable; if the third rule be sustained, the evidence is then very strong, and becomes almost a certainty.

When Rules 1 and 2 are not satisfied, the notion of representation should be entertained with caution.

1. *The Epitrochleo-Anconeus*.—This muscle well illustrates these rules. It is an occasional muscle in man; arising from the back part of the internal condyle of the humerus; it is inserted into the inner side of the olecranon process, and completes the tunnel for the ulnar nerve (figs. 5 and 6).

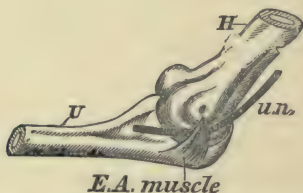

FIG. 5.—The epitrochleo-anconeus muscle of man. H. Humerus. U. Ulna. u. n. Ulna Nerve.

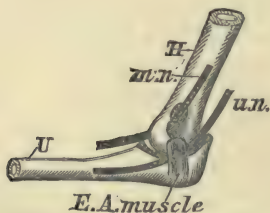

FIG. 6.—The epitrochleo-anconeus muscle of a Virginian Opossum. H. Humerus. U. Ulna. m. n. Median nerve. u. n. Ulnar Nerve.

When not represented by muscle a piece of fascia occupies its place. Gruber considered the *epitrochleo-anconeus* to be the most frequent muscular abnormality in the body.

The *epitrochleo-anconeus* is present in very many mammals from marsupials upwards.*

2. *The Muscles of the Coccyx*.—The horse in common with

* J. C. Galton, *Journal of Anatomy and Physiology*, vol. ix., p. 169.

other mammals possessing a flexible tail, is furnished with muscles enabling it to raise and depress the tail, as well as muscles to move it from side to side. Such muscles are useless when the caudal vertebræ are reduced to the vestigial condition characteristic of man and the tailless apes; nevertheless the positions of these muscles are well represented in man by the bands known as the sacro-coccygeal ligaments. It is also well established that two at least of these ligaments are occasionally replaced by muscle.

Morrison Watson* has described and figured the occurrence of the *Curvatores coccygis* muscles in man. They arose from the anterior surface of the sacrum between the third and fourth sacral foramina, also from the anterior surface of the body of the fifth sacral vertebra. They were inserted into the front surface of the body of the second, third and fourth coccygeal vertebræ. Watson relates that Albinus† had noted the muscles in three subjects, but that in others they were replaced by ligamentous or tendinous fibres.

The posterior sacro-coccygeal ligaments are sometimes replaced by muscles the attachments of which are thus described by Hyrtl:‡—"The muscles are found between the hinder surface of the sacral vertebræ and the last piece of the coccyx. They are a pair of tendinous muscles—repetitions of muscles which appear in most mammals—*sacro-coccygeus posticus seu extensor coccygis*."

3. *The Abductor of the Fifth Metatarsal Bone*.—This is often known as Wood's muscle (*abductor ossis metatarsi quinti*). It arises from the outer tubercle of the calcaneum and the plantar fascia, and is inserted into the prominence at the base of the fifth metatarsal bone. In my dissections it was so frequently present that I am in the habit of teach-

* *Journal of Anatomy and Physiology*, vol. xiv., p. 407.

† *Historiæ Musculorum*, 1734, p. 336.

‡ *Lehrbuch der Anatomie*, 14th auflage, 487.

ing that the first layer of the sole consists of four muscles, thus regarding Wood's muscle as of normal occurrence. When no muscular fibres represent it, a stout fibrous band invariably occupies its place. Flower and Murie* found this fibrous band in the Bushwoman dissected by them. The muscle was present in the feet of two chimpanzees I dissected; and it exists in many monkeys.

4. *The Azygos Pharyngis*.—This muscle arises from the pharyngeal tubercle on the under surface of the basi-occipital. It is inserted into the median raphe of the pharynx superficial to the insertion of the superior and middle constrictors of the pharynx. It is a rare muscle in man, but is often represented by a firm fibrous band. The muscle is present in the pharynx of several mammals.

5. *The Flexor Carpi Radialis Brevis*.—This muscle arises from the anterior surface of the radius above the *pronator quadratus*, to the outer side of, and below the *flexor longus pollicis*. Its insertion is variable; when the muscle is well-developed the tendon passes under the anterior annular ligament of the wrist to be inserted into the base of the middle metacarpal bone; sometimes it spreads out and blends with the fibrous tissues covering the carpal bones, or it may end in the anterior annular ligament.

The upper part of this muscle is often represented by a firm fibrous band. Gruber and Testut† have each detected a fasciculus of tendinous fibres occupying the position of this muscle which they name the *radio-carpal*.

Normal muscles are occasionally replaced by fibrous and tendinous bands. Bruce Young found the subclavius muscle entirely replaced by fibrous tissue. Professor Sir William Turner in one case could not find the *extensor carpi ulnaris*, but on careful dissection a narrow band could be detected in the deep surface of the aponeurosis of the forearm, somewhat stronger and more opaque than the rest,

* *Journal of Anatomy and Physiology*, vol. i., p. 204.

† *Anomalies Musculaires*, p. 501.

extending longitudinally down the limb, parallel with the ulna. Above the styloid process the band became isolated from the fascia, and entered the groove on the back of the ulna in which the tendon of the *extensor carpi ulnaris* ought to have been lodged; finally it became attached to the base of the fifth metacarpal bone.

Turner regards this as an example of the conversion of a muscle into fibrous tissue, and refers to a similar case recorded by Gruber.*

The interest of the case is this:—when a muscle is found wanting in a subject in which normally it exists, search should be made for its fibrous representative. Doubtless many instances of muscular variations and absence of muscles receive explanation in this way.

This view is supported by our knowledge of a small muscle belonging to the thenar group known as the *interosseous primus volaris* (Henle). This muscle arises from the palmar aspect of the base of the first metacarpal, and is inserted into the ulnar sesamoid, blending with the inner head of the *flexor brevis pollicis*. It is frequently represented by a firm band of fibrous tissue.

II. Morphological variations in existing muscles.—This subject is well illustrated by the *coraco-brachialis*. The morphology of this muscle was carefully investigated by Wood,† who demonstrated its triple constitution. The muscle arises from the tip of the coracoid process of the scapula in company with the short head of the biceps, with which it is united for some distance, and is inserted into the inner border of the humerus near its middle. Some of the higher fibres are attached to a fibrous loop extending from the coracoid process to the lesser tuberosity of the humerus. The muscle is usually pierced near its insertion by the musculo-cutaneous nerve.

The variations of this muscle observed in man and the

* Virchow's *Archiv*, bd. xcix., s. 478.

† *Journal of Anatomy and Physiology*, 1867, vol. i., p. 44.

information furnished by comparative myology enable us to describe its three parts thus :—

1. The portion represented by the fibrous band (fig. 7*c'*) sometimes develops as a distinct muscle which is known as the *Rotator humeri*.

2. The middle portion is the coraco-brachialis of human anatomy (fig. 7*c''*).

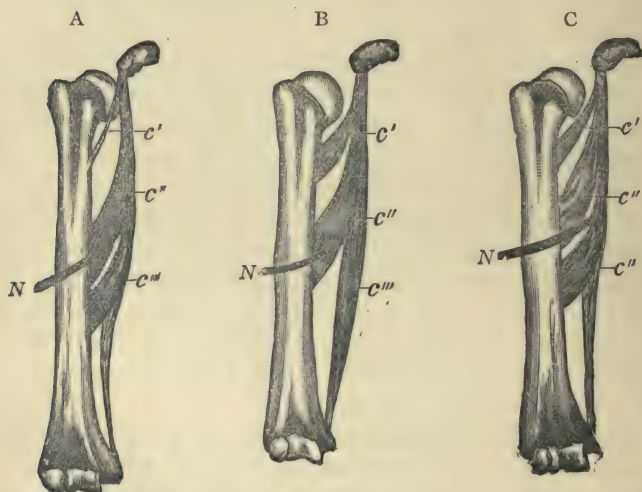

FIG. 7.—Three drawings exhibiting the chief variations of the coraco-brachialis muscle of man. *c'* Coraco-brachialis brevis. *c''* Coraco-brachialis medius. *c'''* Coraco-brachialis longus. *N*. The musculo-cutaneous nerve.

3. The third piece (fig. 7*c'''*) may exist as a muscular belly extending from the common tendon to the internal condyle ; this, however, is rare, but its position is usually indicated by a thin tendon attached to the internal condyle. When a supra-condyloid process is present this portion of the muscle is inserted into it.

The three parts of the muscle are sometimes named coraco-brachialis brevis, medius and longus, the musculo-cutaneous nerve indicating the line of separation between the medius and longus. The disposition of this muscle

recalls in a striking manner the adductor brevis, longus and magnus muscles in the thigh.

Many variations exist among mammals in regard to the development of the various parts of the coraco-brachialis. In some the *rotator humeri* alone is present; in others only the middle segment. A few possess the second and third portions as well-developed muscles. In some mammals the coraco-brachialis is unrepresented. According to Parsons, the African polecat (*Ictonyx*) an insectivore (*Gymnura*), and the Vizcacha (*Lagostomus*) are without traces of this muscle.

In considering the morphology of the third part of the coraco-brachialis in its degenerate form, it is necessary to remember that the stout band which usually represents it near the elbow, was named by Struthers the "internal brachial ligament." However, a study of the composition of this band of tissue indicates that it is in part formed by another vestige known as the *Latissimo-condyloideus* or *Dorso-epitrochlearis*, a climbing muscle very conspicuous in most arboreal mammals, especially apes, and occasionally present in man. It occurs as a muscular slip given off at right angles from the tendon of the latissimus dorsi at the axilla, and is inserted into the long head of the triceps, or into the internal intermuscular septum. Rarely it extends as far as the internal condyle.*

* For good figures of this muscle in man, see Perrin, *Journal of Anatomy and Physiology*, vol. v., Plate X.

CHAPTER III.

THE MORPHOLOGY OF APONEUROSSES AND FASCIÆ.

IN the last chapter examples were given of tendinous and fibrous bands replacing muscles. Evidence will now be offered of the formation of extensive membranes and aponeuroses as a result of the metamorphosis and regression of muscles; it will be considered in relation with:—

1. The palmar and plantar fasciæ.
2. The interosseous membranes.
3. The deep fasciæ of the limbs.
4. The lumbar aponeurosis.

1. **The palmar and plantar fasciæ.**—These structures are so well known to the student of human anatomy that it would be tedious even to recapitulate the details relating to their anatomy. It is sufficient for the purposes of morphology to remember that the palmar fascia is connected superiorly with the anterior annular ligament, whilst the middle, strongest portion of the fascia, is directly continuous with the tendon of the *palmaris longus*. This muscle may be absent without in the least impairing the utility of the limb. Usually it consists of a definite belly with a rounded tendon, occasionally two bellies are present with a tendinous intersection; the muscle may end in the fascia of the forearm, or may be wholly represented by ligament.

In many animals, *e.g.*, the armadillo and the cape ant-bear (*Orycteropus*),* the *palmaris longus* is large and important; muscular throughout its whole extent, sending

* Galton, *Trans. Linnean Society*, vol. xxvi., p. 567.

slips to all the digits, and serving as one of the chief agents in flexing them.

That the palmar fascia arises from the degeneration of the distal end of the palmaris longus muscle, admits of no doubt, for it occasionally happens that portions of the fascia reassume their lost character and present themselves as slips of muscle. This occurs most frequently in connection with the strips of fascia going to the thumb. There is good reason to believe that the abductor pollicis and abductor minimi digiti are derived from the distal end of this once extensive muscular sheet, of which the sole representatives, in a muscular form beside them, are the palmaris longus and the palmaris brevis muscles.

The Plantar Fascia.—The disposition of this fibrous sheet in the sole of the foot exactly repeats that seen in the hand, and the same arguments will be used to show that in this case the fascia results from the regression of the *plantaris*. This muscle, like the palmaris longus, is vestigial in man, and like such structures in general is liable to all kinds of variations. Normally it is inserted into the inner side of the tendo Achillis, but it may join the deep fascia, the internal annular ligament, or the plantar fascia; occasionally it is absent.

These vagaries alone are sufficient to indicate that the muscle has an interesting ancestry. Turning to lower forms we find that in the armadillo the plantaris muscle instead of being, as in man and many mammals, chiefly represented by a long, thin, and straggling tendon, is larger than the gastrocnemius. The muscle arises as usual from the back part of the external condyle of the femur, it then expands into a large fleshy belly extending the whole length of the calf; at the heel it forms a tendon which glides in a well formed groove on the back of the calcaneum, and spreads out as the plantar fascia, slips of which pass to the hallux, second, and third toes, extending even to the terminal phalanges.

As many of the short muscles belonging to the thumb and fifth digit may have arisen from portions of the original palmaris longus, so may some of the short muscles in the first layer of the sole be considered as detached portions of the plantaris. An exception must be made in the case of the abductor hallucis, which is probably a migratory muscle.

2. The interosseous membrane of the forearm and leg.—Passing between the radius and ulna is a flat fibrous membrane, known as the interosseous membrane of the forearm. Its fibres are directed for the most part obliquely downwards from the radius to the ulna, the membrane commences a little below the bicipital tubercle. On the posterior aspect small bundles of fibrous tissue intersect the direction of the main fasciculi at right angles. Lying on the membrane are the anterior interosseous nerve and artery. Careful dissection shows that small bands of tissue, intimately connected with the membrane, arch over and thus enclose the nerve and artery in a fibrous tunnel. In the leg a similar interosseous membrane exists, the fibres of which pass more or less horizontally from the fibula to the tibia and are intersected by fibres passing obliquely between the two bones in different directions. The anterior tibial nerve and artery bear the same relation to the membrane as is the case in the forelimb.

In the iguano, gecko, menopoma, sphenodon, chameleon, and the like, a muscle exists, the fibres of which arise from the fibula to be inserted into the tibia, thus occupying the position of the interosseous membrane so common among mammals. The muscle in question has been named the peroneo-tibial and it exists in a well developed form in the hind leg of the wombat. The anatomical relations of the muscle may be studied most completely among the lizards.

If the interosseous membrane in the leg of man were not

originally derived from a peroneo-tibial muscle, it is at least the morphological representative of that structure. As the muscle occurs within the mammalian circle, it is not unreasonable to regard the membrane as a degenerated muscle. If this view be accepted for the forearm, then the anterior interosseous artery and nerve are to be regarded as originally ministering to this remarkable muscle. The fibrous tunnel in which they lie is formed as a consequence of the degeneration of the muscle.

It is quite possible that the popliteus is a remnant of the original peroneo-tibial muscle; also the rotator fibulæ of the gibbon.

3. The deep fasciæ of the limbs.—On comparing the limbs of a lizard or a bird with that of man or any of the higher mammals, we shall be struck with the fact that in the latter forms the muscles are invested by strong aponeuroses known as the deep fasciæ, and separated one from the other by fibrous intermuscular septa. Not so in the Sauropsida (birds, lizards, crocodiles).

Careful inquiry, by means of dissection will force an impartial worker in the end to the conclusion, that the deep fasciæ and the intermuscular septa are in reality the result of the metamorphosis and regression of muscular tissue, at least so far as the fore- and hind-limbs of most mammals are concerned.

An attempt is made in Chapter XIII. to show that there is good ground for believing that the broad band of fascia continuous with the biceps femoris tendon, and extending thence to the external annular ligament of the ankle, may be traced to a large and functional muscle in lizards, crocodiles, and birds.

It is commonly recognised that the thickening of the fascia lata known as the ilio-tibial band is the degenerate representative of that portion of the tensor fasciæ femoris muscle which in some animals extends to the knee.

There can be little doubt that the larger portion of the

fascia lata on the posterior aspect of the limb is derived from degeneration of the distal portion of the gluteus maximus muscle. This muscle in man consists of a superficial part inserted into the fascia lata, and a deep part inserted into the gluteal ridge; thus his gluteus maximus is a compound of two muscles. When the gluteal ridge is well marked it is called the gluteal (or third) trochanter.

The gluteal muscles in birds are very numerous, as many as four are present in some species. In others (especially the hornbill *Bucorvus*) some of these muscles are entirely represented by tracts of fibrous tissue or fascia.

If the dissector wishes to find the external cutaneous nerve in the thigh he has to seek it in a tunnel formed in the fascia lata. When dealing with the interosseous membrane of the forearm it was shown that the artery and nerve were enclosed in a tunnel in consequence of the degeneration of the muscle to which they originally ministered. Comparative anatomy supports the view that the external cutaneous nerve of man lies in a tunnel, in consequence of the muscle which it supplied having undergone regression and burying the nerve and artery in fibrous tissue.

The same line of argument applies to the deep fascia of the arm. I have seen an instance in which the bicipital expansion was replaced on both sides by a thin sheet of muscular tissue, much broader than the fan-shaped arrangement of fibrous tissue which it replaced.

4. **The lumbar aponeurosis.**—Under this name human anatomists have found it convenient to describe three stout layers of fascia ensheathing the erector spinæ and quadratus lumborum muscles.

The *posterior layer* springs from the spines of the lumbar vertebræ and the posterior part of the iliac crest. After closely investing the erector spinæ, it joins with the middle layer of the aponeurosis at the outer border of that muscle.

The *middle layer* springs, by strong fibrous bundles, from the tips of the transverse processes of the lumbar vertebræ; and, passing between the erector spinæ and quadratus lumborum muscles, blends with the posterior layer, as already described, and forms a strong tendon of origin for the transversalis abdominis muscle.

The *anterior layer* of the lumbar aponeurosis is attached to the front of the transverse processes of the lumbar vertebræ, covers the anterior surface of the quadratus lumborum muscle, and blends with the middle layer of fascia. Thus the anterior blends with the middle layer at the outer border of the quadratus lumborum, whereas the posterior and middle layers of the aponeurosis blend at the outer border of the erector spinæ muscle.

The *posterior layer*. This probably arises from the metamorphosis of the lower fibres of the *latissimus dorsi* muscle, for in many animals this fascia is wholly replaced by muscle fibres continuous with the latissimus dorsi.

The *middle layer*. When the structure in the ilio-costal space are removed down to the quadratus lumborum care being taken not to injure its investing fascia, there will be seen arising from the tips of the transverse processes of the three upper lumbar vertebræ a fan-shaped arrangement of fine fasciculi composed of fibrous tissue, but more elastic in character than the rest of the aponeurosis, and strongly recalling in appearance the nacreous-looking fibres of origin of the serratus posticus inferior muscle. These fan-shaped masses have a direction downwards and outwards, the apices being attached to the tip of the transverse process exactly like a *levator costæ*, and there can be little doubt that the thickenings in the middle layer of the lumbar fascia are the degenerate remains of a set of muscles in continuation of the *levatores costarum*. These fan-shaped collections of tissue in the middle layer of the transversalis aponeurosis may be demonstrated in any dissecting room subject.

In bodies possessing a lumbar rib, however small, the fan-shaped ligament attached to the twelfth thoracic vertebra is replaced by a functional muscle.

The *anterior layer*. This is in all probability derived from the regression of that portion of the transversalis muscle lying nearest the spine.

An examination of the cœlom (pleuro-peritoneal cavity) of lizards leads me to believe that in a typical condition the abdominal and thoracic parietes may be conceived as possessing in their lateral and ventral aspects three muscular strata.

1. The external oblique sheet intersected in a part of its course by the ribs, giving rise to the external intercostal muscles.

2. An internal oblique stratum, also partially interrupted by the ribs forming the internal intercostal muscles.

3. The transversalis sheet immediately subjacent to the serous lining of the pleuro-peritoneal cavity.

Mammals are distinguished from lower vertebrata in the possession of a complete diaphragm. This singular structure probably represents that portion of the transversalis sheet which covers, in lizards, the inner aspect of the ribs. The thickenings known as the ligamentum arcuatum, internum and externum, are to be regarded as tendinous intersections between its thoracic and abdominal segments.

The original extension of this muscular stratum into the thorax is indicated by the occurrence of the sub- or infra-costal muscles which are found most frequently near the angles of the ribs on their inner aspect, and the *triangularis sterni* which is directly continuous with the transversalis.

The origin of three layers of the lumbar aponeurosis may be briefly stated thus.

- (a) The *posterior* layer results from the metamorphosis of the lower fasciculi of the *latissimus dorsi* muscle.
- (b) The *middle layer* contains vestiges of the lower representatives of the *levatores costarum* muscles.

(c) The *anterior* layer is the result of the metamorphosis of the vertebral portion of the transversalis muscle.

In that man possesses in the posterior and anterior regions of the trunk (for there can be little doubt that the aponeuroses of the obliqui and transversalis muscles are the result of the metamorphosis of the fasciculi of these muscles), large sheets of tissue composed of minute glistening tendons, he contrasts markedly with amphibians, lizards, and ophidians, in whom these aponeurotic tracts are represented by sheets of well developed muscular tissue.

CHAPTER IV.

MIGRATION OF MUSCLES IN RELATION TO LIGAMENTS.

MIGRATION of a muscle may be defined as the changing of its situation by alteration of its attachments.

The following examples from the limbs will be considered in this chapter.

1. The peroneus longus.
2. The adductor magnus.
3. The extensor longus digitorum.
4. The extensor brevis digitorum.
5. The deep extensors of the forearm.
6. The gastrocnemius.
7. The interossei.

1. **The peroneus longus.**—Every student engaged in dissecting a knee joint must have had his attention arrested by the beautiful, rounded, cord-like condition of the external lateral ligament. The notion of it being, or rather that at some time it had been, the tendon of a muscle seems irresistible, and this suspicion is strengthened on occasionally finding in young subjects, a synovial sheath investing it. The ligament really represents a former origin of the peroneus longus muscle from the femur. In the opossum, and the ox, the fibres of this muscle arise directly from the ligament; even in man the muscle fibres of the peroneus longus often have a considerable origin from it. In the gibbon (*Hylobates leuciscus*) I found the tendon of the peroneus longus arising from the external condyle of the femur, and replacing the ligament; the tendon having no attachment to the head of the fibula.

2. **The adductor magnus.**—The tendon of this

muscle terminates at a tubercle on the internal condyle of the femur. In young subjects the fibres of the tendon may be traced into the internal lateral ligament of the knee joint. In two young orangs which I dissected the adductor magnus muscle was directly continuous with the ligament.

A broad study of the relations of this muscle to the internal lateral ligament indicates that the adductor magnus muscle was originally inserted into the head of the tibia.

3. **The extensor longus digitorum.**—This muscle in man arises from the fibula, and its upper fibres takes origin from the external tuberosity of the tibia; in many mammals it arises from the external condyle of the femur, *e.g.*, hyrax, pig, horse, hare, and the orang.

4. **The extensor brevis digitorum.**—The history of this muscle has been unravelled by Ruge.* He has shown that in the Monotremata it belongs to the peroneal group, and arises entirely from the fibula. Ascending the scale of mammalian forms we find the muscle passing down tendon by tendon until it reaches the condition presented in the foot of man.

The koala (or native bear as it is called in New Zealand) presents an intermediate condition, for we find two tendons on the dorsum of the foot, whilst the remainder still retain an attachment to the fibula.

In very many mammals and even quadrumana we find two muscles arising from the fibula, and gaining the dorsum of the foot by passing behind the external malleolus. They are known as the peroneus quartus and peroneus quinti digiti muscles. They are really the representatives of the slips from the *ex. brevis digitorum* muscle to the fourth toe and the peroneus tertius muscle.

The peroneus tertius muscle is regarded as a muscle exclusively human, but it is simply the most external slip of the short extensor of the digits, which has failed to

* *Morph. Jahrbuch*, 1878.

migrate when its companions passed downwards from the leg to the dorsum of the foot.

5. **The deep extensors of the forearm.**—The posterior interosseous nerve, after supplying twigs to the deep layer of muscles on the extensor aspect of the forearm, terminates in a collection of fibrous tissue on the dorsum of the carpus. An inquiry into this singular mode of termination has had the effect of throwing some light on the nature of the tissue in which the nerve ends.

When the extensor muscles of man's forearm are compared with those of the majority of *Quadrumana*, we at once observe that man is distinguished from them in the absence of a second extensor for the *medius* and *annularis*, whereas most monkeys possess a complete double set of extensors. We may distinguish the muscles in question by the name of the finger to which each belongs, thus:—

MAN.	MONKEYS.
Ex. secundus.	Ex. secundus.
„ indicis.	„ indicis.
	„ medius.
	„ annularis.
„ minimus.	„ minimus.

The deep extensors originally arose as a common muscle from the external condyle of the humerus and adjacent parts of the olecranon, its discrete tendons joining those of the common extensor; each part of this second extensor muscle had a small belly but a long tendon, and received the nerve supply near its origin, the posterior surface of the ulna being practically unoccupied. This primitive condition, which may be studied in kangaroos and phalangers, became disturbed by the migration of the *ext. sec. internod. pollicis* from the condyle to the ulna; gradually the *indicis* followed, and acquired a new attachment to the ulna below the *secundus*; in the same way the *medius*

and *annularis* migrated from the external condyle to the ulna below the *indicis*; the *annularis* acquiring an attachment below the *medius*. As far as I can ascertain, the *minimus* retains its old attachment to the humeral condyle in all forms.

In man the *medius* and *annularis* are not normally represented, but when they appear as anomalous muscles they are in most cases attached to the lower end of the ulna. When these two muscles are not functional a band of fibrous tissue may be often detected containing numerous strands of tendon, arising from the lower third of the dorsal surface of the ulna below the *extensor indicis*, and becoming lost on the carpus. In one case I could trace the tendon in the fascia until it was lost in the belly of the *extensor minimus*. This fibrous tissue is probably the degraded representative of the *medius* and *annularis* muscles; and what is equally significant, the posterior interosseous nerve ends in this tissue.

If man be descended from ancestors normally supplied with an *extensor medius* and an *extensor annularis*, we ought to find these muscles very frequently in a functional condition, and more so, as these two muscles are so constantly represented in the group of mammals zoologically so closely allied to man as the Anthropomorpha. This is actually the case, for the *medius* and *annularis* muscles are recognised as common muscular anomalies in anatomical textbooks. In some cases these muscles are only represented in part, usually the distal portion. It is not unusual to find the anomalous muscle designated *extensor brevis digitorum manus*.

More briefly summarised, the matter stands thus:—

1. The *extensor secundus*, *indicis*, and *minimus* are the remnants of a second long extensor, which originally arose from the external condyle of the humerus and corresponding surface of the olecranon.

2. The *ext. minimus* maintains its old attachments, the remaining slips having migrated down the ulna.

3. The *ext. medius* and *annularis* slips have regressed into fibrous tissue, but not infrequently they appear as functional muscles.

4. As these muscles *migrated* from the neighbourhood of the elbow, they carried with them the branch of the musculo-spiral nerve which supplied them; this subsequently became the posterior interosseous nerve. Its apparently meaningless termination on the back of the carpus is probably due to its being involved in the regression of the *medius* and *annularis* muscles.

5. The *ext. primi internodii pollicis* may be regarded as a segment of the long extensor, which has been *supplanted* by the *ext. secundus*.

The translocation of nerves in consequence of the migration of a muscle, or part of a muscle, is a fact of considerable interest, and one concerning which we know very little. Indeed, the only case known to me, beside that of the posterior interosseous nerve, is the instance described by Dr. St. John Brooks,* in which he seeks to explain in a measure those not infrequent cases in which the ulnar nerve supplies the radial head of the flexor brevis pollicis muscle.

6. **The gastrocnemius.**—In the hind limb of the horse, a strong ligament passing from the posterior surface of the calcaneum to the cuboid and head of the rudimentary external metatarsal bone may be readily dissected. This fibrous band is known as the calcaneo-metatarsal ligament. Near the origin of this ligament from the calcaneum, the tendo Achillis or combined insertion of the gastrocnemius and soleus muscles is attached. In the foetal horse and foetal deer, the tendo Achillis and the calcaneo-metatarsal ligament form a continuous structure. It would be most illogical to urge that because the tendon and ligament were one structure in a limb so peculiarly modified as that of the horse, the same source of the liga-

* *Journal of Anatomy and Physiology*, vol. xx., p. 641.

ment could be maintained for the long and short plantar ligaments of man's foot, unless other evidence exists. If a human foetus, even as late as the sixth month of intra-uterine life, be examined by a vertical section carried through the tendo Achillis, calcaneum and cuboid, the ligament and tendon will be seen to form a continuous band, and the attachment of the tendon to the under surface of the calcaneum is of the loosest kind. After the seventh month of intra-uterine life the tendon is gradually divided by extra growth occurring at the posterior extremity of the calcaneum, the inferior portion becoming the long and short plantar ligaments, the other gaining a permanent attachment to the lower border of the calcaneum. If in the adult, the origin of the muscles composing the third layer of the sole of the foot be dissected, they will be found, with the exception of the transversus pedis, to be thoroughly incorporated with the plantar ligaments. When the corresponding parts are dissected in the foot of a seal the anatomist will quickly come to the conclusion that the adductor hallucis, flexor brevis hallucis, flexor minimi digiti, long plantar ligaments, tendo Achillis, gastrocnemius, and soleus muscles, have been derived from a muscular layer which in lower primitive forms was a continuous muscular stratum.

The conclusion is inevitable, that the long and short plantar ligaments are degenerated muscular tissue.

7. **The dorsal interossei.**—Ruge has made some admirable observations on the remarkable change of position which these muscles undergo in the foot.

In the early embryo the dorsal interossei are plantar in position and the metatarsals are in contact with each other, gradually the metatarsals separate and the interossei make their way between them, eventually appearing on the dorsum of the foot. In their earliest stage these muscles possess one head, it is only in their new position that they become bipenniform.

It is also important to remember that the varying positions these muscles pass through, indicate stages which are permanent in lower vertebrates. Thus, the first stage is characteristic of the majority of mammals and may be conveniently studied in the dog. In others, the second stage is represented; whilst the third stage is probably never so completely attained in any mammal as in man.

CHAPTER V.

THE LIGAMENTS OF THE KNEE JOINT.

THE general relations of the fibro-cartilages of the knee joint in man are familiar to every student of human anatomy. It must sound somewhat startling to him, however, to learn that they are metamorphosed muscles and tendons. The history of the mode by which they have acquired so remarkable a position is replete with interest.

The interarticular fibro-cartilages.—If one of the tailed batrachians be examined, and *Menobranchius lateralis* will serve as an excellent example, we shall find the knee joint deficient in crucial ligaments and interarticular fibro-cartilages, so that this animal forms a very good starting point.

On looking closely into the myology of these amphibians, a curious fact at once becomes evident; in mammals, and in man especially, the muscles destined for the pes take origin, with very few exceptions, from the tibia and fibula; in amphibians they arise almost exclusively from the femur. This is significant, and clearly indicates that it is in the forms filling up the gap between Urodele batrachians and the lowest mammals that we must seek for an explanation of the change.

In our first ascensive step we are encountered by the frogs, who startle us with the richness of the musculature of their limbs, for in many respects myological differentiation in them surpasses that of man.

On examining the knee joint of a frog, it will be found to possess interarticular fibro-cartilages and crucial liga-

ments, but these structures differ in a very important manner from those of mammals.

In the first place, the interarticular fibro-cartilages are directly continuous with the tendons of muscles. The inner cartilage is in direct continuity with a muscular mass corresponding to the semi-membranosus; this muscle is usually described as being inserted into the back of the tibia, but the main mass will be found inseparably associated with the cartilage. The external fibro-cartilage is not well formed, and seems rather to be a continuation of the inner one than as representing a discrete element of the knee joint, such as we find in higher forms.

The question at once suggests itself—Why should so much difference prevail in the anatomy of this joint in animals so closely related as the tailed and tailless batrachians?

Gadow* explains matters thus:—"We must remember that the change of an aquatic animal, which used its limbs simply like paddles, into a semi-aquatic and partly terrestrial, and therefore crawling, creeping and running creature, involved a complete change of its muscles, and at a later period of bony framework. In swimming animals, such as ceratodus and menobranchus, the longitudinal axis of the whole limb is nearly straight, whilst a terrestrial life necessitates the bending of a limb at several angles, and the development of more or less complicated joints."

It is this flexion which explains how tendons outside the joints in animals whose limbs are nearly straight, get drawn into them when the limbs are acutely bent.

When the leg is extended, the anterior surfaces of the femur and tibia are in the same plane; when the leg is flexed, the broad upper extremity of the tibia is brought into contact with the distal part of the posterior surface of the femoral shaft, and immediately in relation with the

* *Journal of Anatomy and Physiology*, vol. xvi., p. 501.

tendons of origin of the muscles destined for the foot, and in many cases with muscular tissue.

Therefore in menobranchus, the axis of whose hind limb is nearly straight, the tendons are excluded from the joint, and arise from the femur. In the frogs, whose limbs are flexed, the tendons of origin of many of the leg muscles intruding upon the joint get drawn between the opposed surfaces of the tibia and femur, constituting fibro-cartilages, crucial or lateral ligaments, as the case may be.

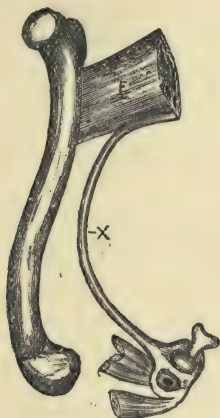

FIG. 8.—The femur, with the femoro-caudal muscle, F., of an iguana. Its long tendon x passes downwards to the interarticular cartilage of the knee joint. The cut ends of the muscles are those of the biceps, semi-membranosus, &c.

The lizards furnish the strongest possible evidence that the interarticular fibro-cartilages arise in this way. The iguana may be selected as a type.

In the thigh we find a very remarkable muscle known as the femoro-caudal (fig. 8). It is exceedingly large and arises from the infero-lateral aspect of the caudal vertebræ; it is inserted by a large, broad, and strong tendon into the base of the trochanter on its extensor aspect. A little space before its insertion the muscle gives off, at

right angles to its lower border, a long, thin, and delicate tendon, which passes down the thigh, on the inner side of the great sciatic nerve, to the popliteal region, where it passes between the fibula and tibia to blend with the outer part of the interarticular fibro-cartilage of the knee joint.

This would seem to show that in lizards, at least, the interarticular cartilages are the modified tendons of muscles which have become interarticular, during the modifications the joint has passed through in its evolution. For further information concerning the morphology of this extraordinary muscle, consult this reference.*

An extended survey of the relation of these parts in animals from the lizards onward to man, leaves little doubt that the fibro-cartilages in the human knee joint are survivals of the distal termination of the femoro-caudal and associated muscles.

The crucial ligaments.—It is fairly conclusive that the muscles in the region of the knee joint have been affected by very considerable disturbance. For example, in primitive forms, like lepidosiren, the muscular layers pass from the trunk and invest the limbs without any transverse segmentation occurring. In frogs, lizards, and crocodiles, a gap occurs in the muscular sheet, the proximal segments attaching themselves to the tibia, the distal muscles arising from the lower end of the femur. In this way the quadriceps extensor, sartorius, gracilis, the hamstring group, and the adductor magnus, become inserted into the tibia; whilst the extensors and flexors of the digits, the peroneal group, gastrocnemius, plantaris, tibialis anticus and posticus, arise from the femur.

Many of the muscles have shifted their insertion from the tibia and formed new attachments to the femur, *e.g.*, the adductor magnus. On the other hand, many have left their acquired origin from the femur and descended

* *Journal of Anatomy and Physiology*, vol. xx., p. 39.

to new attachments on the tibia and fibula (migration). Hence, it is necessary to decide whether a given ligament of the knee joint had its origin from one of the thigh muscles shifting its insertion, or a leg muscle migrating to the tibia or fibula from the femur.

Both these processes have been in operation, and in Chapter IV. evidence was adduced to support the view that the external lateral ligament was originally the tendon of the peroneus longus, which muscle migrated from the femur to the fibula; whilst the internal lateral ligament results from the adductor magnus muscle withdrawing its point of insertion from the tibia to the femur. Keith, who has investigated the origin and nature of these ligaments, points out that the crucials are directly continuous with the posterior part of the capsule, and he thinks they came to occupy a position within the joint as the femoral condyles grew backwards.

The synovial membranes.—In the beaver the arrangement of the synovial membranes of the knee joint is after this fashion. There is a distinct synovial pouch for the patella and the patellar surface of the femur. The cavity for the articular surfaces of the femur and tibia is divided into two parts by the crucial ligaments and a septum of connective tissue, thus making three synovial membranes in all: one for the patella, and one for each femoral condyle and the corresponding articular surface on the head of the tibia.

In man, however, this septum disappears, save a few strong fibres in the middle line, which pass from the lower border of the patella to the intercondyloid notch immediately below the patellar facet. This band of tissue, with its lateral fringes, adipose and fibrous in structure, is denominated in human anatomy the *ligamentum mucosum* and the *ligamenta alaria*. In reality they are simply vestiges of the sac wall of the bursa, originally developed between the patella and the femoral condyles.

Examine a human foetus at the third month, by dividing the knee joint vertically (fig. 9), the synovial membrane will be found arranged as follows:—The proper cavity ends on a level with the upper border of the articular cartilage of the femur. Immediately above this, and lying behind the quadriceps extensor muscle, is a large bursa, whose sac communicates with that of the knee joint proper by a small opening in its lower part. After birth, however, the diaphragm between the two cavities quickly disappears; the synovial membrane of the joint and the bursa blend to form one common cavity. Thus it



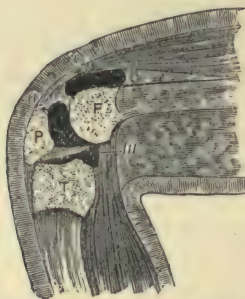

FIG. 9.—Vertical section through the knee joint of a human foetus at the third month. F. Femur. P. Patella. T. Tibia. I. Quadriceps bursa. II. Patellar bursa. III. Knee joint proper.

follows that the large cul-de-sac of synovial membrane extending under the extensor muscles of the thigh is due to secondary causes; it has also been shown that this has occurred in connection with the patella, so that the knee joint, as seen in man, is made up of its own synovial membrane reinforced by two very considerable bursæ.

Viewed in full light, the evolution of the structures concerned in man's knee joint may be considered as resulting from the changes produced by the metamorphosis, regression and migration of muscles to provide it with ligaments and interarticular fibro-cartilages; and, lastly, the annexa-

tion of bursæ to extend the dimensions of its synovial territory.

For convenience, the origin of the various structure of the knee joint are arranged in a tabular form :—

Lateral Ligaments.

Internal	.	.	.	Tendon of the adductor magnus muscle.
External	.	.	.	Tendon of the peroneus longus.

Fibro-Cartilages.

Internal—External	.	{	Modifications of the femoro-caudal, biceps and semi-membranous muscles.
-------------------	---	---	---

Crucials.

Anterior and Posterior	{	There are no certain facts as to which muscles they originally belonged.
------------------------	---	--

Synovial Membrane.

The great cul-de-sac	.	{	Original bursa between the quadriceps extensor and the femur.
----------------------	---	---	---

Middle portion	.	.	The original patellar bursa.
----------------	---	---	------------------------------

Lig. mucosum and alaria	.	.	.	{	The remains of the sac wall of the patellar bursa.
-------------------------	---	---	---	---	--

CHAPTER VI.

THE ANTERIOR ANNULAR LIGAMENTS OF THE ANKLE.

THE structures included under the above title are two in number, one is placed at the lower end of the leg, and is simply a transverse band of fibrous tissue passing from the tibia to the fibula and serving to retain the vertical portion of the extensor tendons. Although it is a structure very general, from amphibians to man, it has apparently no morphological significance. The other ligament arranged

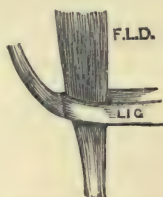

FIG. 10.—The sling ligament of the ankle joint of a monkey.
F.L.D., extensor longus digitorum muscle.

in the form of a loop, is attached to the calcaneum at the outer end of the deep groove which lodges the interosseous ligament; the contiguous fibres of these two ligaments blend. The loop of this ligament is traversed by the tendons of the extensor longus digitorum and peroneus tertius muscles. From the inner limb of the pulley a fibrous cord passes beneath the extensor proprius hallucis and tibialis anticus muscles to be attached to the internal malleolus.

By studying the relations of this structure in a large

number of mammalian forms, it turns out that the loop which encircles the extensor longus digitorum is the essential portion of the ligament (fig. 10), but the fibrous cord passing to the internal malleolus is entirely secondary, and exhibits an extreme vagary in the way it disports itself with regard to the extensor hallucis and tibialis anticus muscles.

It is impossible to deal satisfactorily with the annular ligament of the ankle joint without taking into consideration the condition these ligaments present in birds, and as the inquiry has led me deeply into the subject of the development of the tarsus in the feathered tribe, it will be necessary to go systematically into the matter.

THE AVIAN TARSUS AND ANNULAR LIGAMENTS.

The tibia, or more correctly *tibio-tarsus*, of birds is a bone very characteristic of the class. It is a cylindrical bone, usually about half as long again as the femur. The proximal extremity presents two somewhat concave articular surfaces for the femoral condyles; in front it is produced into a prominent cnemial crest or process, which in a few cases (*struthio* and *rhea*) is ossified as an epiphysis. The distal end of the bone is terminated by a trochlear, or pulley-like, articular surface. Not unfrequently there is an oblique bar of bone on the anterior face, just above the trochlea; this osseous loop transmits some of the extensor tendons (fig. 11). The true composition of this bone will be considered when dealing with its development. The fibula of birds is usually imperfect, and presents itself as a slender osseous rod attached to the outer side of the tibio-tarsus. Its proximal end articulates with the outer condyle of the femur, being received in the fibular fossa; the distal end gradually thins and fuses with the tibio-tarsus.

Although as a rule the fibula is shorter in the adult bird than the tibia, yet it may be of the same length as in some of the penguins.

The segment beyond the tibio-tarsus is a compound of certain bones of the tarsus and metatarsus, hence it may be correctly referred to as the tarso-metatarsus; the various metatarsals which compose it, fuse to form a single bone.

As the proximal part of the tarsus becomes confluent with the tibia, and the distal portion fuses with the metatarsus, it thus comes about that the joint between the tibio-tarsus and the tarso-metatarsus is in fact a meso-



FIG. 11.—The ligaments of the ankle joint of a fowl.
I. The superficial. II. The deep ligament.

tarsal articulation, really corresponding with the medio-tarsal joint of man, which exists between the calcaneum and astragalus as its proximal elements, and the navicular and cuboid as the distal bones.

The above statements are warranted by an appeal to the development of the parts. Gegenbaur proved that the distal end of the tibia, which in the young bird is separated from the main bone by a suture, is not an epiphysis, for the cartilage in which it ossifies is separate; this individuality in the cartilaginous state distinguishes it as an element, *an epiphysis being a distinct ossification in a continuous cartilage.*

In order that the true nature of the parts shall be correctly comprehended, it will be safer to give in brief outline the development of the bird's leg, which has been worked out by Gegenbaur, Rosenberg, Baur, and Miss Johnson.*

In the limb of a chick, five days old, the tissue is condensed axially into a single mass, and the skeleton of the limb is produced by the subsequent elongation and segmentation of the mass.



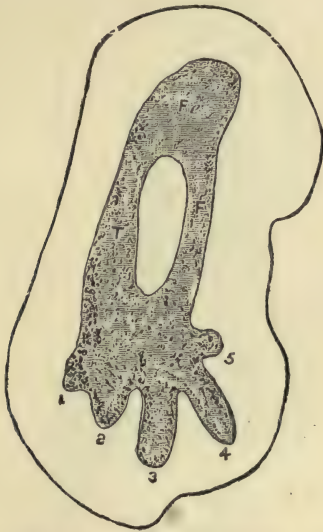

FIG. 12.—Leg of a chick at the fifth day of incubation (after Miss Johnson).
Fe. femur; T. Tibia; F. Fibula. The numerals refer to the digits.

At this stage the limb presents the condition represented in figure 12. All the chief elements may be recognised, though they are completely continuous. The tarsus is continuous with the tibia and fibula above and with the metatarsals below. Five metatarsals are present.

* "Development of the Pelvic Girdle in the Chick," *Quar. Jour. Mic. Science*, vol. xxiii. (This paper contains numerous references of value).

At the eighth day all the elements of the tarsus are at their most distinct and independent stage, though they are still united with one another, as well as with the tibia, fibula, and the metatarsals, by the condensed tissue of the groundwork of the tarsus (fig. 13).

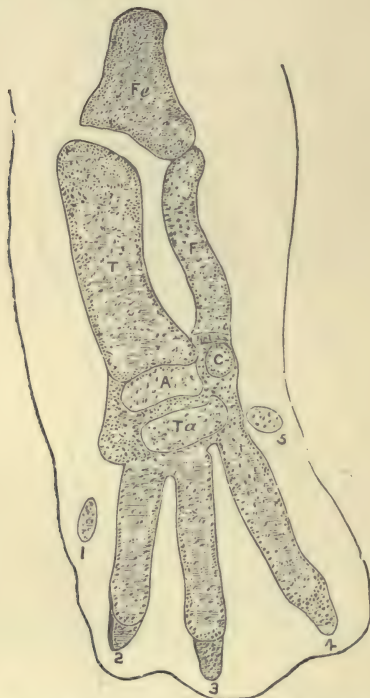

FIG. 13.—The leg of a chick at the eighth day of incubation (after Johnson). Fe. Femur; T. Tibia; F. Fibula; A. Astragalus (tibiale); C. Calcaneum (fibulare); Ta. Tarsalia. The numerals refer to the digits.

Later, the distal and proximal parts of the tarsus become separated, and the two proximal elements fuse together. Next, the proximal parts fuse with the tibia, which has

grown more than the fibula, so that the latter no longer reaches the tarsus. The posterior lower edge of the tibia first becomes continuous with the proximal tarsal cartilage while the anterior face of the latter gives off an upward process, the so-called "ascending process" of the astragalus, which fits into a groove in the tibia, and remains for a long time separate from it. At about the same time the distal part of the tarsus fuses with the metatarsals, first with the second, next with the fourth, and lastly with the third. All these processes take place while the tarsus

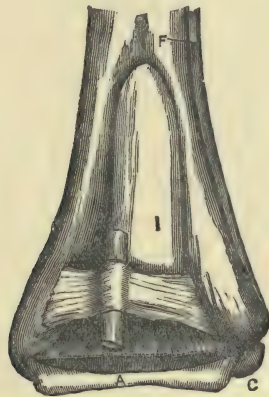

FIG. 14.—The distal end of the tibio-tarsus of an ostrich chick. A. Astragalus; C. Calcaneum; I. The so-called ascending spike of the astragalus (intermedium) F. Fibula.

is still cartilaginous. In the chick two ossific nuclei later make their appearance in the proximal piece of cartilage, the inner one representing the astragalus, the outer and smaller piece the calcaneum. The distal piece of cartilage represents the tarsalia.

In the majority of birds the astragalus sends up a long osseous "spike," which fits into a groove on the anterior surface of the tibia, as shown in figure 14, and is commonly

referred to as the ascending process of the astragalus. This spike has been shown by Morse* to have an independent ossific centre, and he considers it to correspond with the intermedium of the typical tarsus. The question is one so full of interest, and as I wish to give an account of some observations of my own on the subject, it is well to refer in detail to Morse's paper.

It appears that Professor Wyman sent a note to Morse, to the effect that he had found in the tarsus of an embryo heron, a long style-shaped bone, broadest at its distal extremity, lying in front of and at the distal end of the tibia, which he believed to represent the so-called ascending process of the astragalus, but which had an independent centre of ossification, and remained free from the other tarsal bones until the young had left the egg. Morse had previously shown that as the proximal series of bones become united, the fibula diminishes in size proportionally with the rapid increase of the tibia, becoming finally a splint-like bone with its attenuated distal end far removed from the tarsus; the tibia, on the contrary, enlarges, so that its distal extremity equals in transverse diameter the two proximal tarsal bones.

The intermedium, while occupying its proper position between the tibiale and fibulare, and finally uniting with them, becomes displaced, so to speak, by standing in front of the tibia. As proving the correctness of this assumption, it may be mentioned that the bone may be found occupying its true position in the tarsal series, and between the distal extremity of the tibia and fibula in the embryos of those birds in whom it is represented.

An examination of the tarsus in the embryos of the Tern (*Sterna hirundo*), Petrel (*Procellaria pelagica*), Sea Pigeon (*Uria grylle*), Eider Duck (*Somateria mollissima*), Herring

* *Anniversary Memoirs of the Boston Society of Natural History*, 1880, Morse, *On the Identity of the so-called Ascending Process of the Astragalus with the Intermedium*.

Gull (*Larus argentatus*), and in the Great Auk (*Aptenodytes pennanti*), showed that in these birds the intermedium is present as a separate bone. It lies at first in a line with the proximal row of tarsal bones, opposite the space between the tibia and fibula. As the tibiale and fibulare coalesce the intermedium is crowded upwards and outwards so as to occupy a position in front of the tibia. It is the last bone to unite with the confluent tibiale and fibulare.

Since reading Morse's paper, I have had an opportunity of investigating the condition of the ascending process of the astragalus in a cygnet of *Cygnus mutis*, and in an ostrich and an emu chick. In the cygnet the "bony spike" was present as a separate ossification, exactly as Morse figures it. In the case of *Struthio* and *Dromæus* the process was just in the act of uniting with the astragalus; on making a longitudinal section through the lower end of the tibio-tarsus the line of separation was clearly visible. These three specimens have convinced me that the ascending process of the astragalus is an independent element.

I felt it was necessary to enter minutely into the details of the ossification of the bird's tarsus for two reasons:—(1) To show that the bony bridge on the lower edge of the tibio-tarsus is an "adventitious" ossification, and (2) to prove its relationship with the tarsus.

In order to show that a great deal of misconception prevails as to the nature of this oblique bar of bone, I will make the following extract from Mr. Parker's paper, "On the Osteology of *Balaniceps rex*" (*Trans. Zool. Soc.*, vol. iv.):—"The inferior or distal end of the tibia is developed from a distinct osseous centre in young birds, which piece forms all the articular parts and sends upwards a wedge-shaped process in front, the seat of the ossification which makes the large, wide, oblique, tendon-like bridge."

Morse finds that this oblique tendon-like bridge in the

heron and many other birds has no relation with the intermedium, and I am convinced, from the examination of a very large number of birds, that the pulley in question is really the homologue of the loop which in mammals binds down the tendon of the extensor longus digitorum, and has its main attachment to the proximal row of tarsal bones. It is, therefore, an adventitious ossification and not an intrinsic element of the bird's tarsus.

So far as the anterior annular ligaments of the bird's leg are concerned, it must be clear to anyone who has followed the preceding account that the two structures differ very considerably in their mode of origin and in their relation to each other. It must also be very evident that the upper ligament, which involves all the extensor tendons, is the homologue of the superior ligament of the mammalian ankle joint, but the deep or inferior band, ossified in some birds, which transmits the extensor longus digitorum tendon, is the avian representative of the loop attached to the calcaneum in most mammals, including man. It may perhaps be advisable to state that the fact of it often undergoing ossification in birds is no objection to it being considered as the homologue of a purely fibrous structure (and, so far as one knows, always so in mammals) for in the West African Lemur (*Perodicticus potto*) the anterior annular ligament of the wrist joint (which arises as the result of regression of certain portions of the short muscles of the hand) contains an osseous nodule, thus completing a bony tunnel for the flexor tendons, comparable in a certain measure to the osseous loop at the lower end of the bird's tibio-tarsus.

Admitting then that the ligaments in the legs of birds and mammals are homologous, it necessarily follows that the question be asked:—How do these structures arise, and what is their nature?

A full discussion of the mode of evolution of these two ligaments, would lead us far beyond the scope and inten-

tion of this little work, the enthusiastic student is referred to the author's original paper dealing with this particular question. The principles involved are of great interest.*

Briefly the ancestry of the anterior annular ligaments may be stated thus:—

1. The upper or vertical band arises from thickening of fibrous tissue, the result of long continued strain.
2. The lower one represents an old attachment of the extensor longus digitorum muscle as seen in the iguano and Parson's chameleon. As far as my dissections have extended, this is a structure peculiar to birds and mammals.

The meso-tarsal joint of many birds contains a wedge-shaped interarticular fibro-cartilage. The base of the wedge is directed backwards. This fibro-cartilage is very large in the ostrich, rhea and emu.†

The fibrous sling on the tarsus for the extensor longus digitorum and peroneus tertius tendons has been carefully investigated by Barclay Smith,‡ he points out that it was described by Retzius§ and termed, from its sling-like form, *ligamentum fundiforme tarsi*. Like Retzius I was struck by its likeness to the tarsal pulley and the biceps sling of birds (Chap. XIII.). No one who has dissected this sling ligament in monkeys could fail to be interested in it.

* *Journal of Anatomy and Physiology*, vol. xx.

† *Ibid*, p. 65.

‡ *Ibid*, vol. xxx., p. 403.

§ Müller's *Archiv*, 1841, s. 497

CHAPTER VII.

THE LIGAMENTS OF THE PECTORAL GIRDLE.

THE term pectoral girdle is applied to those elements of the skeleton which serve the purpose of attaching the upper limbs to the trunk. The component parts of this arch or girdle in the adult, consist of the clavicles and scapulæ with their connecting ligaments. It will be necessary to briefly recapitulate the leading characters of the ligaments, in order that we may fully understand their significance when dealing with the development of the parts and their morphology.

1. THE LIGAMENTS AT THE STERNAL (VENTRAL) END OF THE CLAVICLE.

- (a) *The interclavicular.* This is a T-shaped band of dense fascia uniting the clavicles across the median line and sending a vertical slip downwards to be attached to the top of the sternum.
- (b) *Capsular ligaments.*
- (c) *An interarticular fibro-cartilage*, interposed between the sternum and the clavicle. Occasionally a cartilaginous, or an osseous nodule may be found in the lower end of these ligaments, named the epi-sternal bone.

2. THE LIGAMENTS OF THE ACROMIAL END OF THE CLAVICLE.

- (a) *The capsular*, an insignificant structure.
 - (b) *An interarticular cartilage*, this is occasionally absent.
3. The clavicle is connected with the costal cartilage of

the first rib by the *rhomboid* ligament, and with the coracoid process of the scapula by means of the *conoid* and *trapezoid* ligaments.

4. Closely connected with the preceding group are two ligaments passing from the scapula to the humerus; one the *coraco-humeral* lying *outside* the capsule of the shoulder joint, the other the *gleno-humeral* which may be *inside* the joint, but in man is usually situated *between* the capsule and the synovial membrane.

5. The *coraco-acromial ligament*; a very strong band of

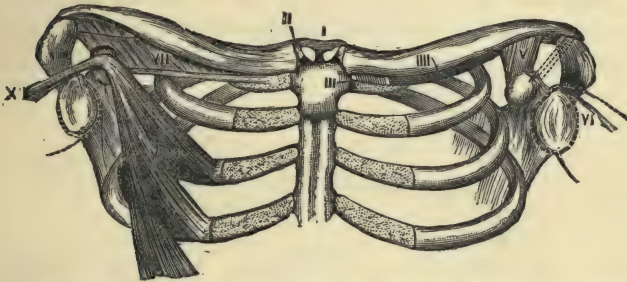

FIG. 15.—A general view of the clavicular ligaments and associated structures. I. The interclavicular ligament; II. Interarticular fibro-cartilage; III. Rhomboid ligament; IV. The subclavius muscle; V. The conoid and trapezoid; VI. The gleno-humeral ligament; VII. The costo-coracoid membrane and ligament; VIII. The minor pectoral muscle; X. Its tendon as the coraco-humeral band. The dotted line indicates the situation of the coraco-acromial ligament.

fascia passing from the outer side of the coracoid to the acromion process.

6. The *costo-coracoid ligament*; a dense band of tissue marking the limit of the costo-coracoid membrane and running from the tip of the coracoid to the costal cartilage of the first rib, and thence to the sternum. Frequently it contains cartilage nodules. It is stronger and more pronounced in many of the quadrumana than in man, but in him it is frequently very conspicuous.

The ligaments of the girdle when considered morphologically readily fall into two groups:—

- I. Those derived from its intrinsic elements.
- II. Those arising from the regression of muscles.

Group I includes the following ligaments:—

1. The interclavicular.
2. The interarticular fibro-cartilages.
3. The coraco-acromial.
4. The costo-coracoid.
5. The coraco-scapular (transverse) ligament (p. 7).

The origin of these ligaments is so involved in the ontogeny of the various bones and their cartilaginous precursors, that the development of the clavicle and scapula must be detailed. Before doing so, however, it



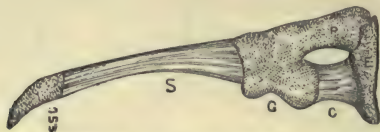

FIG. 16.—The shoulder girdle of an ostrich chick. S. Scapula; SSC. Supra-scapula cartilage; C. Coracoid; P. Precoracoid; E. Epicoracoid; G. Glenoid fossa.

will be advisable to give an account of what may be considered the typical or generalised form of the cartilaginous girdle.

This consists essentially of a bar of cartilage which may be divided into three parts:—1. A dorsal segment representing the scapula. 2. A ventral bar, the coracoid, forming with the scapula a socket for the reception of the proximal bone of the limb. 3. A rod or bar situated anteriorly to the coracoid, and named in consequence the precoracoid. These two segments agree in the circumstance that they meet the sternum ventrally and the scapula dorsally; but the precoracoid is, as a rule, excluded from the glenoid fossa (fig. 16). The bar of carti-

lage which unites the ventral ends of the coracoid and precoracoid is termed the epicoracoid.

From such a shoulder girdle as this we may derive any form, from chelonians onwards to man, by the two processes of addition and suppression, the suppressed parts being usually represented by fibrous tissue.

This type form is also valuable, when we wish to compare homologous parts of the pectoral with the pelvic girdle, for although in the adult the differences are considerable, yet in the cartilaginous state they are very similar.

From the type form, man's primitive pectoral arch differs only in this particular:—the continuity of the coracoid and precoracoid bars is interrupted. This defect in the precoracoid is due to the intrusion of the clavicle as a secondary element in the arch. In the case of the coracoid it is a consequence of partial suppression.

The ossification of the clavicle.—This bone is the first in the skeleton to ossify. It commences about the sixth week of intra-uterine life by a deposition of ossific matter at a spot corresponding to the middle of the shaft of the clavicle; it may be detected before the formation of the precoracoid cartilage, consequently it must be regarded as a membrane bone. Later, the extremities of the clavicle invade the cartilage and serve as an example of a bone originally arising in membrane becoming secondarily engrafted on cartilage and assuming a composite character.

The clavicle is completed by an additional ossification at the sternal end. The nucleus is usually detected about the eighteenth year, and unites with the shaft at twenty-two.

The interarticular fibro-cartilages at the sternal and acromial ends of the clavicle, arise from the regression of the inner and outer extremities respectively of the cartilaginous precoracoid. The nodule of bone known as

epi-sternal, is developed in this remnant of the precoracoid bar.

Carwardine* has investigated the epi-sternal bones in man, and detected a band which he names the supra-sternal ligament passing from the sternal end of the clavicle to the top of the sternum. He regards this ligament as a remnant of the precoracoid, and the epi-sternal bone as an ossification in the ligament. The epi-sternal bones are sometimes represented by tubercles at the top of the sternum.

The ossification of the scapula.—This bone is preformed in cartilage. The primary centre appears about the third month of intra-uterine life near the base of the spine, and quickly extends itself throughout the cartilage, so that at birth we only find a thin strip of cartilage, along the vertebral border; the glenoid fossa, the coracoid and acromion processes are yet unossified. In the first year after birth a nucleus appears for the coracoid, and from this centre ossific matter extends into the glenoid fossa and as far backwards as the notch in the upper border of the scapula; ossification only extends a short way into the coracoid bar, the chief portion being represented by the costo-coracoid ligament. At the fifteenth year the coracoid becomes ankylosed to the scapula and ossific nuclei appear for the acromion; the supra-scapular cartilage ossifies from two centres, one opposite the spine, the other at the inferior angle. A thin lamina is added later to the glenoid fossa, and by the twenty-fifth year the ossification of the scapula is complete.

The most remarkable feature in the development of this bone is the early appearance of the coracoid centre, and the long persistence of the strip of cartilage at the vertebral border. With regard to the coracoid, many look upon its nucleus as a primary one; even then it differs from the usual course of events, for its appearance is late,

* *Journal of Anatomy and Physiology*, vol. xxvii.

so that considering it from either point of view its development is anomalous and suggestive. This opinion is confirmed when the part is studied morphologically.*

On comparing the scapula of a human foetus at the seventh month with the type form, we shall at once see that the strip of cartilage along its vertebral border is homologous with the supra-scapular cartilage, which in batrachians persists throughout life, merely becoming impregnated with lime salts. There is substantial agreement in that the glenoid fossa is formed by the confluence of the



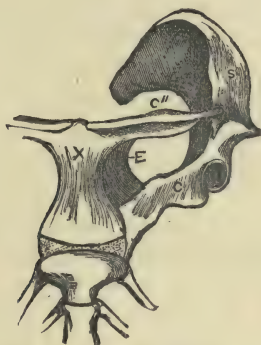

FIG. 17.—The shoulder girdle of *Ornithorhynchus*. S. Scapula. C. Coracoid. C'', Clavicle. E. Epicoracoid. X. The interclavicle.

coracoid and the body of the scapula. The coracoid differs from the type form, in the fact that it is represented by bone in only the scapular third, the sternal portion being replaced by fibrous tissue.

The interclavicular ligament.—In order to elucidate the nature of this ligament, we must study the pectoral girdle of *Ornithorhynchus*.

The complex pectoral arch of this low mammal is shown in fig. 17, where S represents the scapula, tipped with its

* Howes, "On the Coracoid of Terrestrial Vertebrata," *Proc. Zool. Soc.*, June, 1893.

thin streak of supra-scapular cartilage, C is the coracoid, which in no group of mammals other than the monotremata is prolonged as bone to the sternum. The precoracoid is represented by an osseous nodule resting on the sternum anterior to the coracoid, and as it articulates with the latter it contains also the epi-coracoid element. The clavicles, C", are supported at their inner extremities by a large T-shaped bone, of membranous origin, the interclavicle. It is certainly remarkable that in order to find a similar skeletal element we must descend to lizards.

A general survey of the pectoral girdle teaches us that fundamentally it consists of a dorsally placed scapula and two ventral segments, coracoid and precoracoid. The scapula and coracoid together form a glenoid fossa. The scapula is in relation with coracoid and precoracoid, whilst the two latter are united ventrally by a bar of cartilage, the epi-coracoid. In the majority of types the precoracoid becomes divided in its centre by the clavicle, and its extremities are invaded by the growing bone. Its median extremity is in man represented by the interarticular fibro-cartilage between the clavicle and sternum, occasionally a little cartilage or osseous nodule is present in them (the epi-sternal bones of Breschet). The scapular remnant of the precoracoid finds a representative in the interarticular fibro-cartilage between the acromion and clavicle (Parker's confusing mesoscapular segment). The coracoid in man is a stunted process, which early fuses with the scapula, but its prolonged condition in frogs, birds and monotremes, is represented by the **costo-coracoid ligament** running in the free border of the membrane of that name, and presenting chondral particles at its sternal attachment. The interclavicular ligament is the fibrous representative of the bone of that name in lizards and in monotremes.

The coraco-acromial ligament.—This structure is triangular, its apex being attached to the tip of the acromian process and its base extending along the outer

border of the coracoid process. The ligament consists of three parts:—An anterior broad band (some of its marginal fibres can be traced into the short head of the biceps muscle); a posterior narrower band reaching to the base of the coracoid, and a thin stratum of fibrous tissue bridging the interval between the two diverging limbs. When the pectoralis minor is inserted into the capsule of the shoulder joint instead of into the coracoid process, its tendon passes between the two limbs of the coraco-acromial ligament (Gordon Brodie).*

In the scapula of the two-toed sloth the acromion process sends a long hook-like piece of bone to meet the coracoid. In the foramen triosseum of very many birds the scapula joins the coracoid above as well as below the foramen, hence it would seem probable that the anterior limb of the coraco-acromial ligament represented this osseous element. Brodie has carefully investigated the morphology of this ligament and thinks it probable that it is derived from the short head of the biceps.

* *Journal of Anatomy and Physiology*, vol. xxiv., p. 247.

CHAPTER VIII.

THE LIGAMENTS OF THE PECTORAL GIRDLE (*Continued*).

WE have now to consider those ligaments arising from the regression of muscles, namely :—

1. The costo-clavicular (rhomboid).
2. The coraco-clavicular.
3. The gleno-humeral.
4. The coraco-humeral.

The rhomboid ligament.—The costo-clavicular or rhomboid ligament is attached to the cartilage of the first rib near the sternal end, and passes obliquely upwards, backwards and outwards to a rough impression on the under surface of the clavicle near its inner extremity.

The coraco-clavicular ligament.—This ligament consists of two parts, an inner fasciculus termed the conoid, and an outer the trapezoid ligament. The conoid fasciculus is attached by its base to the conoid tubercle of the clavicle, whilst the apex is inserted into the root of the coracoid process. The trapezoid portion passes from the upper surface of the coracoid to a ridge on the under aspect of the outer extremity of the clavicle. Between the two ligaments a bursa may frequently be detected.

The gleno-humeral ligament.—This ligament is usually described as an accessory band, springing from the edge of the glenoid fossa at the root of the coracoid process, and passing downwards to the lesser tuberosity of the humerus. It runs more or less parallel with the long tendon of the biceps, and may be identified in the usual conditions of the parts as a bulging into the joint, separated

from the synovial cavity by the thin serous membrane only. Occasionally the ligament is completely surrounded by synovial membrane and is as prominent a structure in the joints as the biceps tendon; indeed it then exists as a veritable *ligamentum teres*. This condition is far more frequent in the foetus than in the adult. It also exists as a strong and well defined ligament normally in a very large number of mammals. We shall return to this subsequently; the general character of the ligament is shown in figure 18, from the Beaver, *Castor canadensis*.

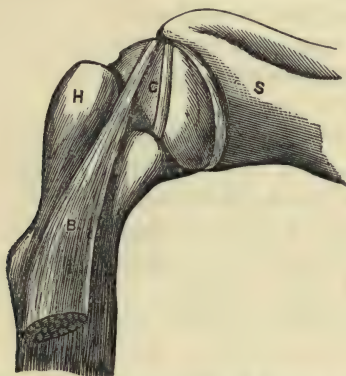

FIG. 18.—The shoulder joint of a Beaver (*Castor canadensis*), to show the large size of G. The gleno-humeral ligament; S. Scapula; H. Humerus; B. Biceps.

The coraco-humeral ligament.—This is a strong wide band passing from the root and outer border of the coracoid process to the neck of the humerus above the great tuberosity, it is intimately associated with the capsule of the joint.

The morphology of the subclavius muscle.—In man the subclavius muscle arises from the first costal arch at the junction of the rib with its costal cartilage, close to the costo-clavicular (rhomboid) ligament. The fibres pass outwards and upwards arranged in a prismatic manner to

be inserted in a groove on the under surface of the clavicle extending as far as the interval between the conoid and trapezoid ligaments lying beneath the costo-coracoid membrane.

Its most important variations are the following:—1. It may be inserted into the root of the coracoid process instead of the clavicle. 2. The muscle may divide its insertion, one part passing to the clavicle, the other ending in the root of the coracoid process. In some instances a few fibres are inserted into the conoid ligament. 3. Occasionally it is attached to the coracoid process, and a bursa exists between the tendon and the coracoid, whilst a prolongation may pass from this tendon to the humerus. Other variations are described, but these three are alone of importance at present.

Leaving man for the present and descending to the amphibia we shall find that the interesting form *Menobanchus lateralis* presents about the shoulder a very distinct muscle, having the following attachments:—

It arises from the ventral surface of the long precoracoid cartilage and passes backwards to be inserted into the head of the humerus, between the deltoid, pectoralis major and supraspinatus muscles.

St. George Mivart in his paper on the myology of this creature, identifies the muscle as the *subclavius*. Whether it deserves this name or that of *epicoraco-humeral* is a matter of little moment, but its situation and points of attachments are, for the purpose of the argument, of great importance. It is probable that this muscle is the ancestor of the subclavius of human myology.

If the shoulder joint of a carinate bird be dissected, a muscle will be found arising from the keel and median portions of the body of the sternum, as a broad flat sheet, which passing forward ends as a strong tendon, in order to traverse the foramen formed by the union of scapula, coracoid and clavicle (fig. 19); emerging from the osseous

ring it is inserted into the dorsal surface of the head of the humerus, in the immediate neighbourhood of the attachment of the pectoralis major muscle. The tendon after threading the foramen triosseum lies within the capsule of the joint. This muscle enjoys a variety of names, *e.g.*, *pectoralis secundus*, *levator humeri*, and *subclavius*.

Prof. Rolleston* proved most conclusively that this muscle, whose main function consists in raising the wing, is homologous with the mammalian subclavius and not with the pectoralis minor.

Having discussed the morphology of this muscle, an attempt will now be made to render it responsible for the

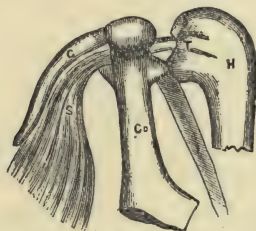

FIG. 19.—The subclavius of a bird. H. Humerus. S. Subclavius. T. Its tendon. C. Clavicle. Co. Coracoid.

rhomboid, coraco-clavicular and gleno-humeral ligaments. In many mammals the subclavius arises from the sides of the sternum and the costal cartilage of the first rib, replacing the rhomboid ligament, and it is reasonable to regard the rhomboid ligament as arising from the regression of the sternal fibres of the subclavius.

We must now consider the relation of the subclavius muscle to the coraco-clavicular ligaments. When describing the variations to which that muscle was liable, we noted that it may be inserted into the coracoid process, or partly into the coracoid and clavicle, and in some instances into the fibres of the conoid ligament; under these con-

* *Linnean Soc. Trans.*, vol. xxvi., 1868.

ditions it seems the most probable explanation that these ligaments arise from regression of a portion of the subclavius. If their relation to the gleno-humeral be examined, it will be found that the two sets come into relation at the base of the coracoid process. Seeing that the gleno-humeral ligament is closely associated with the coraco-clavicular set, and these are intimately connected with the subclavius muscle, the inference would be that *the gleno-humeral ligament is the divorced tendon of that muscle*. This is further supported by a case reported by Walsham* in which the subclavius was inserted into the coracoid process, and a tendinous expansion passed thence to the capsule of the shoulder joint. Between the tendon and the coracoid a bursa existed.

Previously the only gleno-humeral known, besides that of man, was the structure so commonly referred to as "the ligamentum teres in the shoulder joint of the frog." If the view which would regard the gleno-humeral band as originally belonging to the subclavius is correct, a gleno-humeral ligament ought to be present with tolerable frequency, especially as the subclavius is so constant in mammals, and in other forms above fishes. The examination of a very large number of mammals has shown that a gleno-humeral, as well developed as that represented in fig. 18, is present very frequently, in many instances it is as thick as the tendon of the biceps. In this condition it exists in many Quadrumana, Lemuridæ, and Insectivora, in all Rodentia, and many of the Marsupialia.

The reason for regarding the gleno-humeral ligament (or gleno-humeral band when it merely appears as a thickening in the capsule) as the divorced tendon of the subclavius muscle, may be briefly enumerated.

1. All amphibians which possess the equivalent of the subclavius—the *epicoraco-humeral* of Mivart—in a well developed form, lack the gleno-humeral ligament.

* *St. Bartholomew's Hospital Reports*, vol. xvi.

2. In birds the subclavius muscle (under the name of *levator humeri*) reaches its maximum development, and passes through the shoulder joint as a tendon to be inserted into the humerus; no gleno-humeral ligament is present.
3. In mammals the subclavius is a very constant muscle and a gleno-humeral ligament is present in a very large number of them; when not represented as a free ligament it may often be detected blended with the capsule of the shoulder joint, lying *between* it and the synovial membrane.

Viewed in the full bearings of this speculation the history of the subclavius is very instructive. Commencing with menobranchus we see it as a muscle arising from the precoracoid, and at its insertion enveloping the outer aspect of the head of the humerus, being muscular throughout.

Next we see it luxuriating in full perfection in flying birds, its distal end metamorphosed into tendon, performing the laborious and important function of raising the wing.

Lastly, in man it becomes reduced to almost insignificant proportions lying as a second rate muscle under the clavicle and representing in its retirement the middle portion only of the bird's *levator humeri*, its proximal end degenerated into a uniting band to connect the clavicle with the first costal arch, whilst its outer end is represented by the coraco-clavicular ligaments, and the small insignificant band, so far as function is concerned, known as the gleno-humeral ligament. In some cases in man the muscle may be represented entirely by the fibrous tissue.

The **coraco-humeral** must now be discussed. In man it is usual for the pectoralis minor muscle to be inserted into the upper surface of the coracoid process near its outer border; a bursa frequently intervening between the tendon and the coracoid. Frequently it happens that the tendon glides over the coracoid process and gains an

insertion into the great tuberosity of the humerus. In very many monkeys this is the normal condition. This induced some anatomists to believe that the gleno-humeral ligament was the tendon of the pectoralis minor muscle. Their view of the matter is invalidated on two points. 1. The tendon of the pectoralis minor when it takes this course lies outside the capsule, whereas the gleno-humeral ligament is situated between the capsule and the synovial membrane. 2. The tendon of the *levator humeri* is inside the capsule, and this muscle of the bird is homologous with the subclavius. Lastly the relation of the pectoralis minor to the capsule in certain cases occurring in man and monkeys, induces me to believe that the coraco-humeral ligament is the tendon of that muscle transformed into a fibrous band.

The ancestry of the various ligaments of the pectoral arch may be arranged in two categories:—Those representing skeletal elements and those derived from muscles.

1st Group.

The ventral end of precoracoid	The interarticular fibro-cartilage between clavicle and sternum and the so-called epi-sternals.
The scapular end of precoracoid	Acromial interarticular fibro-cartilage.
Coracoid	Coracoid and costo-coracoid ligament.
Interclavicular bone (lizards and monotremes)	Interclavicular ligament.

2nd Group.

Sternal end of subclavius	Rhomboid ligament.
Humeral end of subclavius	Conoid, trapezoid and gleno-humeral ligaments.
Humeral end of pectoralis minor	Coraco-humeral ligament.
Short head of biceps	Portion of coraco-acromial ligament (Brodie).

A List of Mammals which the author examined to determine the presence or absence of the Gleno-humeral Ligament.

In all the mammals enumerated in the accompanying list, the ligament was present and in all the rodents it was found as well developed as represented in the beaver (fig. 18, p. 57). The numeral refers to the number of each species specially examined.

QUADRUMANA.—*Cercopithecus cynosurus*, 8; *C. lalandii*, 7; *C. callitrichus*, 2; *C. mona*; *C. erxlebeni*; *C. campbelli*; *C. nictitans*; *C. albigena*. *Macacus sinicus*, 20; *M. cynomolgus*, 10; *M. cyclopis*; *M. nemestrinus*, 6. *Theropithecus gelada*. *Cynocephalus hamadryas*; *Cyn. anubis*, 2. *Chrysothrix sciurea*, 5. *Cebus fatuellus*; *Ceb. capucinus*, 3; *Ceb. albifrons*. *Ateles paniscus*; *A. ater*, 2. *Hapale jacchus*, 4; *H. penicillata*, 2. *Cercocebus albigena* (in this species the ligament is thin). *Semnopithecus leucopymnus*. *Nyctipithecus vociferans*, 2. *Brachyurus rubicundus*.

LEMURIDÆ.—*Lemur catta*, 3. *Galago alleni*, 3; *G. maholi*, 2. *Perodicticus potto*, 2. *Chirogale coquereli*. *Microcebus smithii*. *Hapalemur griseus*. In *Chiromys madagascariensis* it was present but very thin.

INSECTIVORA.—*Talpa europæa*, 3. *Erinaceus europæus*. *Tupaia penguana*, 2. *Centetes madagascariensis*. *Microgale longicauda*. *Sorex vulgaris*.

RODENTIA.—*Pteromys magnificus*. *Arctomys monax*. *Cynomys ludovicianus*, 3. *Castor canadensis*, 8. *Myoxus glis*; *M. dryas*. *Fiber zibethicus*. *Dipus ægyptius*; *D. hirtipes*. *Myopotamus coypus*, 6. *Hystrix cristata*. *Erithizon dorsatus*. *Sphingurus prehensilis*. *Cœlogenys paca*. *Dasyprocta aguti*. *Sciurus maximus*; *Sciurus hypopyrrhus*. *Xerus getulus*. *Sciuropterus fimbriatus*. *Gerbillus indicus*. *Cricetomys gambianus*. *Mus*

barbarus. *Rhizomys badius*. *Octodon cumingi*. *Cerodon rupestris*. *Arvicola amphibius*. *Mus musculus*; *Mus decumanus*. *Lepus cuniculus*.

In some rodents the ligament is very large, and occupies a groove in the cartilage covering the head of the humerus.

MARSUPIALIA.—*Belideus breviceps*. *Didelphys cancrivora*; *D. virginiana*, 2; *D. opossum*; *D. philander*, 2; *D. viverrina*. *Phalangista vulpina*, 3. *Hypsiprymnus gaimardi*. *Phascolomys wombat*. *Cuscus maculatus*, 2.

EDENTATA.—*Chlamyphorus truncatus*.

The gleno-humeral ligament is absent in the mammals mentioned in the lists which follow, but in many a thickened band was detected in the capsule which may have represented it.

QUADRUMANA.—Gorilla, Chimpanzee (*Anthropopithecus troglodytes*), 3. Orang-outang (*Simia satyrus*), 2. Gibbon (*Hylobates leuciscus*) 2. *Macacus inuus* (in this form a thick band may be seen in the capsule).

CHIROPTERA.—*Pteropus poliocephalus*. *Desmodus rufus*. *Plecotus auritus*.

HYRACES.—*Hyrax capensis*, 2.

UNGULATA.—Rhinoceros (*Rhinoceros sumatrensis*). *Tapirus americanus*. *Cariacus virginianus*; *C. rufus*. *Pudua humilis*. *Tragulus meminna*. *Equus*. *Bos taurus*; *B. indicus*. *Oreas canna*. *Llama huanacos*; *L. peruana*. *Sus scrofa*. *Porcula salvania*. *Babirusa alfurus*. *Strepsiceros kudu*. *Capra hircus*. *Ovis aries*; *O. blandfordi*; *O. burrhel*. *Moschus moschiferus*. *Tragulus*, species incerta. *Hydropotes inermis*. *Muntjac sclateri*. *Hippopotamus amphibius*. *Oryx beisa*. *Cephalophus mergens*; *C. pygmaeus*.

CETACEA.—*Phocaena communis*.

CARNIVORA.—*Felis leo*; *F. tigris*. *Canis familiaris*. *Herpestes ichneumon*; *H. griseus*. *Lycaon pictus*. *Lutra vulgaris*. *Nasua rufa*; *N. narica*. *Phoca vitulina*. *Enhydra marina*, 2. The common cat. *Felis javanensis*, 2. *Paradoxurus typus*; *P. trivirgatus*. *Ursus syriacus*; *Ursus maritimus*.

Very many other species of Carnivora and Ungulata have been examined with a negative result, but at first I did not make notes of these cases, therefore, the species cannot be indicated individually.

Although in most of the Carnivora the gleno-humeral ligament is absent, yet it turns up in that singular form the Two-spotted Paradoxure* (*Nandinia binotata*); it is also present in the Himalayan Bear (*Ursus tibetanus*).

EDENTATA.—*Bradypus tridactylus*, 3. *Tatusia peba*; *T. hybrida*; *T. sexcinctus*. *Dasybus villosus*. *Myrmecophaga jubata*, 2. *Tamandua tetradactyla*, 2. *Manis didactyla*, 2. *Orycteropus capensis*.

MARSUPIALIA.—*Perameles lagotis*. *Phascolarctus cinereus*, 3. *Macropus rufus*; *M. giganteus*; *M. melanops*. *Halmaturus bennetti*; *H. ualabatus*; *H. derbianus*.

MONOTREMATA.—*Echidna hystrix*. *Ornithorhynchus paradoxus*.

* It was absent in a specimen subsequently dissected.

CHAPTER IX.

THE LIGAMENTS OF THE HIP JOINT AND PELVIS.

As in the case of the shoulder girdle, so with regard to the pelvis, a study of the hard parts is not sufficient to enable us to comprehend, in its fulness, their morphology. The various ligaments in connection therewith must be considered; for this purpose the ancestry of the following structures will be detailed.

1. The pectineus and the ligamentum teres.
2. The gluteus quartus and the ilio-femoral band.
3. The pyramidalis and the marsupial bone.
4. The biceps and the great sacro-sciatic ligament.
5. The coccygeus and the lesser sacro-sciatic ligament.

1. **The pectineus and the ligamentum teres.**—

The round ligament of the hip joint has long been an anatomical puzzle and many opinions have been held concerning it. Arguments will be raised here to show that in all probability it belonged to the pectineus but has become separated from it in consequence of skeletal modifications. The ligament is fairly constant in mammals, but it is absent in the seal, elephant, rhinoceros, walrus, ornithorhynchus, echidna, sea otter, sloth, orang, hyrax and pangolin.

In birds the ligament is said to be present with only one exception—the cassowary,—but in a specimen of *Casuarinus appendiculatus* dissected by me, the ligamentum teres was present in both hip joints.

In reptiles possessing limbs, and in amphibians, a band representing the round ligament is universally present.

It is in the horse that we first get the glimpse of the true nature of the ligament, for in this animal it consists of two parts, one hidden within the joint termed the cotyloid portion, the other passes out of the cavity to join the *linea alba* at its junction with the pubes, hence it is termed the pubio-femoral portion. From this band the pectineus takes origin.

The comparative anatomy of this ligament has been reinvestigated by Parsons. He finds in the goat the same arrangement of the ligament as in the horse. In the hyrax the only representative of the ligament is the pubio-femoral portion, or as he prefers to name it the "abdomino-femoral band." This Parsons thinks supports the contention that the ligamentum teres is a continuation of some extra capsular structure.

Keith regards the ligamentum teres of man as part of the capsule of the hip joint cut off by the overgrowth of the articular head of the femur.

In the ostrich the ligamentum teres has a true tendinous structure. It is dense and strong, contains a large quantity of yellow elastic tissue arranged in fasciculi as in the tendon of a muscle. In this bird it may measure 2 cm. in transverse section.

Many birds possess in their thigh a very extraordinary muscle known as the **ambiens**, full of interest on account of its remarkable course, and variability, as well as for the taxonomic value it possessed for Garrod. When fully developed it has the following attachments; it arises from the tip of the short anteriorly directed spine which is situated just above the anterior border of the acetabulum and runs along the inner side of the thigh to the inner side of the knee, where it is covered by the sartorius, which is above it in the former part of its course. Its thin tendon then crosses the knee, in front of the patella, to join the fibres of origin of the flexor perforatus digitorum.

In the adult ostrich a section carried through the ace-

tabulum so as to divide the ambiens at its point of origin, and the ligamentum teres, will show that the two latter are connected by fibrous tissue.

In the winter of 1883, I was fortunate enough to obtain an ostrich chick, and a dissection of its hip joint showed clearly enough the ligament and a small muscular slip, parallel with the ambiens, in direct continuity, as shown in figure 20. The actual specimen is preserved in the museum of Middlesex Hospital. The ambiens and the muscular slips mentioned above, are the representatives in birds of the mammalian pectineus.

The hip joint of a *sphenodon* was then examined. In this very curious lizard, as in *lacertilia* generally, the hip joint is of very simple character, and the muscle corresponding to the ambiens of birds and the pectineus of mammals arises by two heads, one from the lateral spine of the pubes, the other lies inside the capsule and gains an attachment to the head of the femur, thus corresponding in its relation with the joint, to the ligamentum teres of mammals and birds.

The varying relation of muscle and ligament may be arranged in a tabular form thus :—

<i>Sphenodon</i>	{ Tendon of ambiens* (pectineus) passes inside the capsule to the head of the femur.
<i>Struthio</i> .	{ Ligamentum teres and ambiens muscle directly continuous.
<i>Equus</i> .	{ Ligament in two parts, one continuous with the pectineus outside the joint.
<i>Homo</i> .	{ Ligamentum teres, a fibrous band carrying blood vessels to the head of the femur.

There is no ligament in the body which can boast such an extensive literature, or has exercised more the ingenuity

* For all that relates to this strange muscle consult Garrod's remarkable paper in *Proc. Zool. Soc.*, 1873, p. 626. "On certain Muscles in the Thigh of Birds, &c."

of physiologists and surgeons than the one we have been considering.

Teleologists like Paley* have been enraptured with this structure, and anatomists have ascribed to it wonderful mechanical resistance and uses. Alas! in this, as in so many like cases, morphology demands for it a low level and determines it to be a vestigial and practically useless ligament. In this sense teleology is as poetry, but morphology as plain history.

2. **The gluteus quartus (scansorius).**—In 1818 Dr. Traill,† in a paper entitled “Observations on the



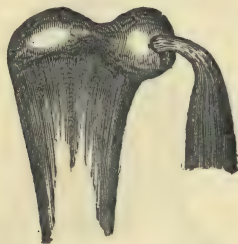

FIG. 20.—The femur of an ostrich chick with the pectineus muscle and ligamentum teres in continuity.

Anatomy of the Chimpanzee,” makes the following remarks in his description of the myology of this mammal:—

“The most remarkable muscle about the top of the thigh has not been noticed by Tyson, Camper, Cuvier, or the older anatomists. It is a flat triangular muscle arising from the whole anterior edge of the ilium to within half an inch of the acetabulum, and is inserted to just below the fore part of the great trochanter, between the head of the cruralis and the vastus externus, a little below the origin of the former; it is thin and fleshy throughout its whole extent, except where it is inserted by a very short, flat-

* See especially his “Natural Theology.”

† *Wernerian Transactions*, vol. iii. It was really an Orang.

tened tendon. At its upper part it is united by cellular substance to the iliacus internus. The action of the muscle, which appears to be peculiar to this animal, is to draw the thigh upwards towards the body; and it seems especially intended to assist in climbing. On this account we propose to call it the *scandens* or *musculus scansorius*, and we are disposed to regard this as one of the principal peculiarities of the muscle."

Gruber* under the name of *Gluteus quartus* has described two occurrences of the *scansorius* in man.

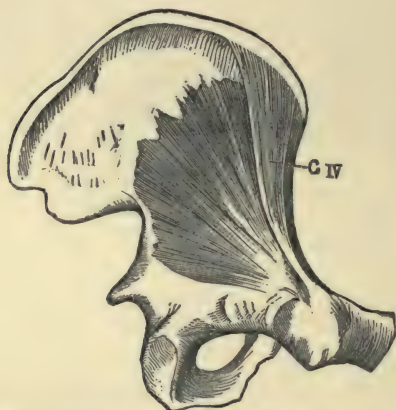

FIG. 21.—The Gluteus quartus (scansorius) in man (after Gruber).

The muscle arose from the ilium near the anterior superior spine, in close relation with the gluteus minimus, but was quite distinct from it, and passed to the outer surface of the great trochanter, slightly posterior to the tendon of insertion of the gluteus minimus (fig. 21). In both cases Gruber states precisely that it was an independent muscle, and not a detached portion of the gluteus minimus or medius. Gruber further refers to his examina-

* Virchow's *Archiv*, Bd. cvii., S. 480. See also Testut, *Les Anomalies musculaires*.

tion of some fifty mammals, with regard to the existence, degree of development, and homology of this muscle.

A comparison of the hip joint in man and *Quadrumana* brings out one point very strongly. The various bands known as accessory ligaments of the capsule seem to be peculiarly human, and the reflected tendon of the rectus which, in man, lies between the layers of the capsule, in mammals is quite outside this structure.

In mammals possessing a gluteus quartus, the muscle fibres, which arise from the ilium near the anterior inferior spine, overlap the reflected tendon of the rectus femoris, and bear precisely the same relation to it as the fibrous expansion in the capsule of man's hip-joint. The limb of the ilio-femoral band, which is associated with the great trochanter and anterior inferior spine of the ilium, corresponds in its attachments and relations to the gluteus minimus and the reflected tendon of the rectus, to the origin and insertion of the gluteus quartus.

Further, the ilio-femoral band is by no means a constant structure. When fully developed it is rounded and tendon-like, at other times it simply appears as a slight thickening in the capsule; or it may be unrepresented. Its attachments are shown in figure 22.

The gluteus quartus presents itself in a variety of forms. In many mammals it lies between the gluteus medius and minimus. In others the muscle is in actual contact with the capsule of the hip joint. It also appears to be correlated with the degree of development of the gluteus minimus. When this muscle is large, the gluteus quartus is merely a narrow muscular slip. In some cases, when the gluteus minimus is relatively small, the gluteus quartus may nearly equal it in size. In all cases in which I have been able to determine the nerve supply, it was derived from the superior gluteal.

In *Cercocebus collaris* I found the gluteus quartus absent, but its place was occupied by a well-developed band of

ligamentous tissue resting upon the capsule of the joint, covering the reflected tendon of the rectus femoris, and attached below to the great trochanter.

A full consideration of these facts induces me to venture the opinion that *the outer limb of the ilio-femoral band is the fibrous representative of the gluteus quartus (scansorius) muscle.*

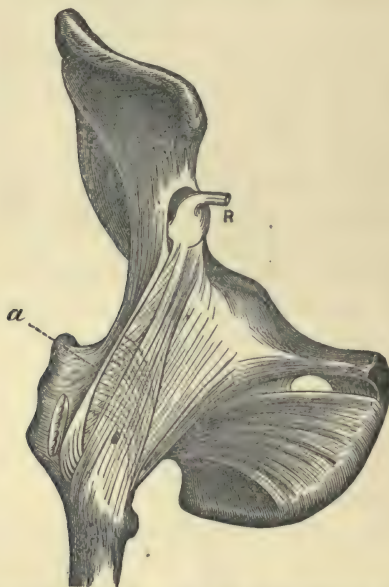

FIG. 22.—The hip joint of man, showing (a) the ilio-femoral band. R. Tendon of the rectus (after Henry Morris).

The argument may be arranged in a convenient form:—

1. The ilio-femoral ligament corresponds in its attachments to the gluteus quartus muscle.
2. The relation of the ligament to the reflected tendon of the rectus femoris muscle is precisely that exhibited by the gluteus quartus in most mammals.
3. In at least one monkey, *Cercopithecus collaris*, the ilio-femoral band is present, but no gluteus quartus.

4. In other monkeys possessing a functional gluteus quartus, the ilio-femoral band is unrepresented.

3. **The pyramidalis muscle.**—No scientific anatomist will deny that the pyramidalis is a vestigial muscle. When developed to its fullest condition in man, it may reach to the umbilicus; this is, however, very exceptional. Usually it is a small muscle, in front of the lower part of the rectus. It arises from the front of the pubes and the ligaments of the symphysis; assuming a pointed shape, it passes upwards to be inserted into the linea alba, midway between the symphysis and umbilicus. Most anatomists will agree with Testut in considering the pyramidalis as one of the most inconstant muscles in man. This inconstancy is sufficient to show that it is of secondary importance. One or both muscles may be absent, or represented by fibrous tissue. Occasionally the muscles may be scarcely a centimetre in length. In rare cases two pyramidales have been seen on each side. Malkmus* has endeavoured to demonstrate that the retractor and protractor of the prepuce in the sheep represents the pyramidalis in man.

Among mammals the pyramidalis attains its greatest proportions among Marsupials, it is exceptionally developed in *Ornithorhynchus*. In the kangaroos this muscle arises from the ventral aspect of the symphysis pubis, and from the contiguous surface of the pubic ramus as far outward as the pectineal process; it also has a large and important origin from the median border of the epi-pubic (marsupial) bones. The fibres of the muscle are closely connected with the ventral wall of the marsupium, and pass forwards immediately in contact with the rectus muscle, to be inserted into dense tissue over the costal cartilages of the most posterior ribs and the xiphi-sternum. On its way along the abdomen we find it blending with its fellow, to form with the rectus the linea alba.

* *Archiv für Theirheilkunde*, Bd. xiv., 1888.

If the connections of the epi-pubic bones be closely examined, it will be seen that each bone is firmly bound to the horizontal ramus of the pubes by a very strong and dense fascia (fig. 23). This fascia is attached to the ilio-pectineal line, and closely associated with Poupart's

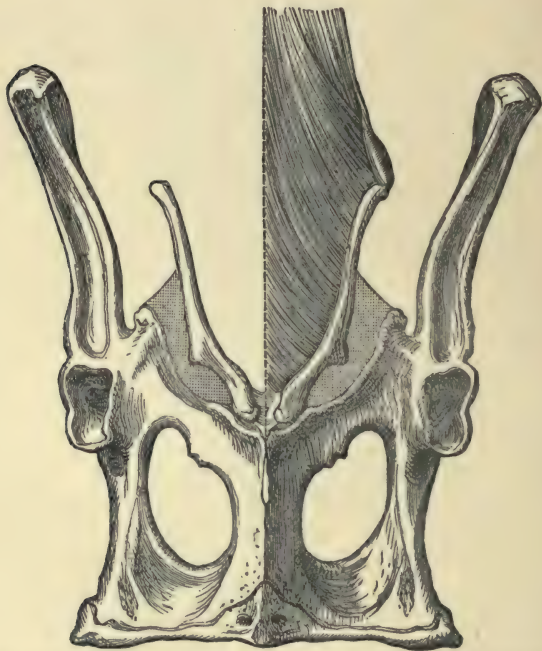

FIG. 23.—Pelvis of *Macropus rufus*. Ventral view to show the pyramidalis arising from the epi-pubic bone.

ligament, whilst above it is inserted to the whole length of the outer border of the epi-pubic bone.

If we compare the corresponding parts of man's pubic region with that of the kangaroo, we find the internal pillar of the external abdominal ring representing the epi-pubic bone, and two well marked fibrous structures

known as *Gimbernats ligament* and the *triangular fascia*. These two structures are not only directly continuous with each other, but are intimately related to the internal pillar of the abdominal ring. Some careful dissections of these fasciæ, compared with dissections of the corresponding parts in the marsupials, make me bold enough to state that *Gimbernats ligament* and the triangular fascia are remnants of the very stout ligament which, in marsupials, anchors the epi-pubic bone firmly to ilio-pectineal line. Whether this fascia was muscular or not in the ancestors of the kangaroos it is difficult to decide, but, judging from the anatomy of the superficial rectus abdominis in the salamander, most probably it was. In *Ornithorhynchus* the ligament is very small, and the epi-pubic bone extends as far outward as the ileo-pectineal eminence. There need be little hesitation in accepting this interpretation of the nature of the triangular fascia and *Gimbernats ligament*, when we remember that there is a consensus of opinion among anatomists in regarding the internal pillar of the abdominal ring as the homologue of the epi-pubic bone.

It is also a point of considerable interest to find in man this relation of fascia, ligament, and internal pillar to each other, for the regression of the large metatherial pyramidalis muscle stands in close relation to the degeneration of the marsupial bones and disappearance of the marsupium. Neither must the comparatively large development of the ilio-pectineal process in the kangaroos, especially in embryos, be forgotten.

To many it may seem strange to associate these parts of most mammals with those of marsupials now practically confined to the Australian continent. But we must remember that, in former periods of this planet's history, our own island was inhabited by marsupial forms of large size and in goodly numbers, judging from the fossil remains which from time to time have come to light. Their former wide dissemination is a point not to be forgotten.

4. **The biceps and the great sacro-sciatic ligament.**—When the tendons of origin of the hamstring muscles are traced to the tuberosity of the ischium, they may by a very little dissection be seen to pass onwards into the great sacro-sciatic ligament, and by pulling on the muscles the ligament is tightened. When traction is made on the biceps the coccyx can be made to move on the sacrum. In fact the ligament may not unfairly be described as a tendinous expansion of these muscles. This relation of the ligament to the hamstring muscles was first pointed out by Mr. Morris, but he failed to grasp its morphological significance. Webber found in a subject dissected at Guy's Hospital a sesamoid in the tendon of the biceps, so that this tendon which was directly continuous with the great sacro-sciatic ligament glided over but had no attachment to the ischial tuberosity. The anomaly was bilateral.

The conclusion is irresistible that the great sacro-sciatic ligament is the divorced tendon of the biceps muscle.

5. **The coccygeus and the lesser sacro-sciatic ligament.**—The coccygeus is in man a vestigial muscle, and a superficial examination is sufficient to show that it contains a large amount of fibrous tissue, and a study of the comparative anatomy of the muscle demonstrates satisfactorily that the lesser sacro-sciatic ligament results from the regression of a large tract of the coccygeus. The anatomy of the coccygeus and levator ani muscles has been investigated by Kollmann in "Tailed and Tailless Monkeys," and he carefully describes the very great degenerate changes which the loss of the caudal appendage entails on the muscles of the pelvis. It seems clear that the stout and complicated pelvic fascia of man arises from the regression of the levator ani group of muscles due to the suppression of the caudal vertebræ. This subject has also been very carefully investigated by Peter Thompson.

In the first edition of this book I regarded the lesser

sacro-sciatic ligament as the fibrous representative of the long ischial spine which in armadillos, sloths, and other edentata, recent and extinct, reaches to the sides of the pseudo-sacral vertebræ. The view that the coccygeus is responsible for it is simpler and more probable. There



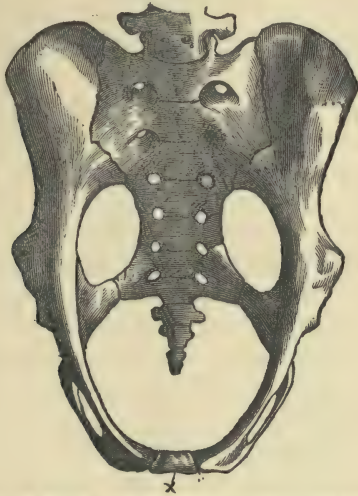

FIG. 24.—The pelvis of a sloth to show the pubic ossicle *x* and the long ischial spines reaching to the sides of the pseudo-sacral vertebræ (after Albrecht).

are other fibrous structures about the pelvis, such as the sub-pubic and triangular ligaments whose morphology would well repay investigation, and especially the nature of the pubic ossicle in the pelvis of sloths, armadillos, and other mammals (see fig. 24 *x*).

CHAPTER X.

THE LIGAMENTS OF THE LARYNX.

AN extraordinary feature of specialised organs is the abundance of vestigial structures directly and indirectly associated with them; the organs of sight and hearing, the brain, and the reproductive organs afford many striking examples. It is the object of this chapter to show that the organ of speech—the larynx—is no exception.

In order to study in their full meaning the vestigial and specialised parts of the vocal organs it is convenient to compare the larynx of man with that of a whale.

The False Vocal Cords.—These are described in Quain's *Anatomy*, thus:—

The superior thyro-arytenoid ligaments consist of a few slight fibrous fasciculi, contained within the folds of mucous membrane forming the false vocal cords, and are fixed in front to the angle between the alæ of the thyroid cartilage, somewhat above its middle, and close to the attachment of the epiglottis; behind they are connected to the tubercles on the rough anterior surface of the arytenoid cartilages.

Critical dissections of these ligaments show that, instead of being attached exclusively to the thyroid cartilage, they become connected with the pedicle or base of the epiglottis; embedded in these ligaments we find the cuneiform cartilages (Wrisberg's), and on tracing them backwards the fibrous bands will be found to send, from their points of attachment to the arytenoids, accessory slips to the cornicula laryngis (Santorini's) (fig. 25).

When the corresponding parts are examined in a foetal porpoise (fig. 26) the epiglottis is easily recognised, whilst the long cartilages parallel with it are as Howes* pointed out, enormously elongated cornicula laryngis. The epiglottis in the young as in the adult porpoise is azygous. The cornicula remain separate throughout life, but are united by means of dense fibrous tissue. The extremities of the epiglottis and the cornicula are swollen so as to enable the larynx to be "buttoned" into the soft palate,

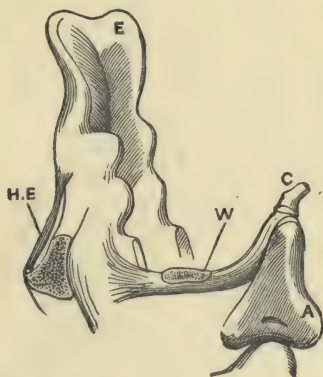

FIG. 25.—The human epiglottis, E; the false cord with Wrisberg's cartilage, W; the corniculum, C; arytenoid cartilage, A; the hyo-epiglottideus, HE (diagrammatic).

thus allowing it to project into the posterior narial orifice. The cornicula are separated from the cricoid by means of cartilages representing the arytenoids. On examining the base of each corniculum a style-like process projects between the arytenoid and epiglottis to become connected by means of fibrous tissue with a piece of cartilage projecting from the base of the epiglottis. Some nodules of cartilage lie in this fibrous tissue.

* *Journal of Anatomy and Physiology*, vol. xiv., p. 467.

The larynx of the great ant eater, *Myrmecophaga jubata*, has a well marked intra-narial epiglottis; from each side of the base of the epiglottis a rounded piece of cartilage passes backwards and terminates in a pointed extremity overtopping the arytenoid cartilage (fig. 27). These parallel cartilaginous bars cause projections of the mucous membrane and constitute the false vocal cords, the rods

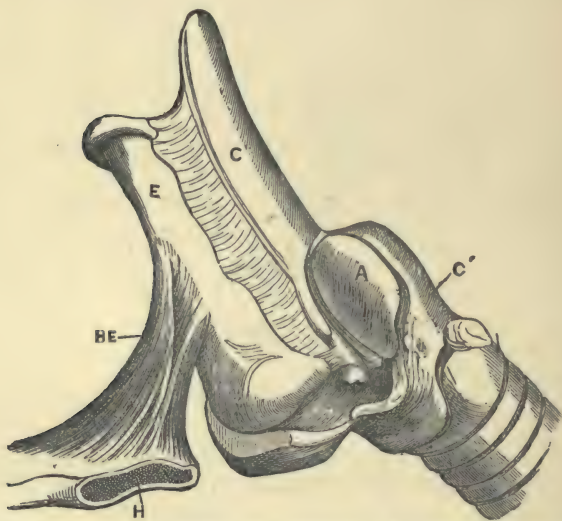

FIG. 26.—The larynx of a porpoise. E, epiglottis; C, corniculum; A, arytenoid; C', cricoid; HE, hyo-epiglottideus muscle; H, hyoid bone in section.

of cartilage representing in man the thyro-arytenoid ligaments, the cuneiform cartilages and the cornicula laryngis.

In the horse the base of the epiglottis is furnished with a pair of processes which project into the false vocal cords.

Then, so far as Man is concerned, *the false vocal cords, with the cuneiform cartilages, are the degenerate representatives of the bar of cartilage by means of which the epiglottis and cornicula*

were originally united, and with the cornicula laryngis must be regarded as vestigial structures.

The true vocal cords.—These, often called the inferior thyro-arytenoid ligaments, consist of closely arranged elastic fibres attached anteriorly to the middle of the receding angle of the thyroid cartilage, and behind to the base of the arytenoid cartilages. On close dissection they will be found intimately connected with the thyro-arytenoid muscle; indeed, many fibres of this muscle

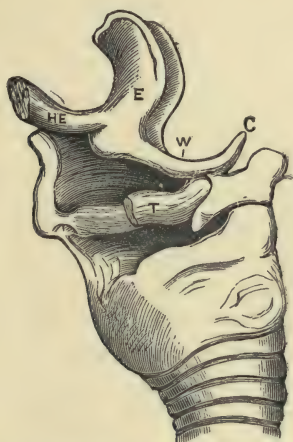

FIG. 27.—EWC, the epiglottis in the great ant eater, with the cartilage representing the false cord, Wrisberg's cartilage, and the corniculum: HE, the hyo-epiglottic muscle; T, the thyro-arytenoideus muscle.

are directly continuous with the cords. This relation suggests, that the cords have been derived from the thyro-arytenoid muscles, the more so as the true vocal cords are structurally tendon. This view is confirmed by an examination of the larynx in *Myrmecophaga*. In this mammal the cords are broad bands, lacking the sharp definite edges seen in *Primates*; the thyro-arytenoid muscle too is round and compact in appearance; when this muscle

is dissected away the true cords also disappear. The muscle is devoid of tendon, except that aspect of it which is immediately subjacent to the laryngeal mucous membrane; here the surface of the muscle presents a glistening tract of fine, thin, delicate tendons, constituting the true vocal cord.

In the horse a similar disposition of muscle may be seen, and after dissecting away the thyro-arytenoideus and examining the vocal cords, we shall find them to contain tracts of muscular tissue.

These facts indicate that the true vocal cords *arise from the tendinous metamorphosis of those fibres of the thyro-arytenoideus muscle subjacent to the laryngeal mucous membrane.*

It has been urged as unlikely that muscle tissue should metamorphose into such highly elastic tissue as that composing the vocal cords. A parallel example is the *tensor patagii* in the wings of birds, which is occasionally entirely replaced by exceedingly elastic tendon, perhaps even more elastic than the vocal cords of man.

The Hyo-epiglottidean Muscle.—In the horse this muscle is situated beneath the mucous membrane which constitutes the glosso-epiglottic fold. The muscle fibres, somewhat pale, are embedded in the fatty tissue at the root of the tongue, immediately adjacent to the base of the epiglottis. The muscle is fusiform in shape, and arises from the lingual aspect of the epiglottis, and passes to an insertion in the hollow of the glosso-hyal; near its insertion the muscle sends off two lateral portions to be attached to the cerato-hyal (lesser cornu of man) on each side.

In the porpoise the hyo-epiglottideus arises from the dorsal aspect of the basi-hyal as two distinct muscles, but they soon fuse into a single mass of some size, and gain an insertion into the median ridge on the lingual aspect of the epiglottis by means of a distinct tendon. In some Cetaceans (*Globiocephalus*) it has been seen double.

In man, a stout band of fibrous tissue passes from the

lingual aspect of the epiglottis, and is attached to the upper and anterior aspect of the basi-hyal (fig. 28), this, the hyo-epiglottic ligament, is the degenerate representative of the muscle of that name, as seen in the whale and horse; it is well developed in *Myrmecophaga*, in *Ateles*, and very many mammals. In man the hyo-epiglottic ligament is occasionally replaced by muscular tissue.

In the horse a stout process projects from the middle of the basi-hyal, and is known as the glosso-hyal; it is into this process that the hyo-epiglottideus is inserted, as well as into the basi-hyal. In man the glosso-hyal is indicated

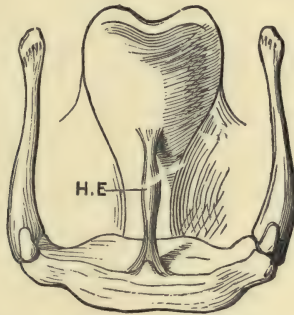

FIG. 28.—The hyoid bone and epiglottis of man, showing the hyo-epiglottideus muscle, H.E. Semi-diagrammatic.

by a small tubercle in the centre of the basi-hyal. There is in the Museum of the Royal College of Surgeons a hyoid bone in which the glosso-hyal is indicated by a rounded process of bone two millimetres in length.

The subjects discussed in this chapter may be summarised thus:—

1. The true vocal cords, or the inferior thyro-arytenoid ligaments, arise from the tendinous metamorphosis of those fibres of the thyro-arytenoid muscle subjacent to the laryngeal mucous membrane.

2. The false vocal cords, or the superior thyro-arytenoid

ligaments, represent, with the cuneiform cartilages, an old communication between the epiglottis and the cornicula laryngis; the cornicula are vestigial structures in most mammals.

3. The hyo-epiglottidean ligament in the human subject is the fibrous representative of a well formed muscle in many mammals.

The student interested in the hypo-epiglottic muscle would do well to consult Professor Howes' papers on "The Intra-narial Epiglottis," *Journal of Anatomy and Physiology*, vol. xxiii., pp. 263 and 587.

CHAPTER XI.

THE LIGAMENTS OF THE VERTEBRAL COLUMN.

THE ligaments which bind the vertebræ together may be arranged in two groups:—

- I. *Ligaments common to all vertebræ.*
 1. The anterior common ligament.
 2. The posterior common ligament.
 3. The supra-spinous ligament.
- II. *Ligaments confined to two vertebræ.*
 1. The intervertebral discs.
 2. The conjugal ligaments.
 3. The interspinous ligaments.
 4. The intertransverse ligaments.
 5. The ligamenta subflavâ.

GROUP I.—**The anterior common ligament.**—

This consists of a longitudinal band of dense fibres placed on the anterior aspect (ventral) of the vertebral column, extending from the under surface of the basi-occipital bone, with a slight break at the atlas, to near the middle of the sacrum; here it becomes scarcely distinguishable from the periosteum, but as it nears the coccygeal vertebræ it again becomes prominent, and ends at the tip of the coccyx. The superficial fibres extend over several vertebræ (four or five), the intermediate pass over two, whilst the deepest fibres only connect adjacent vertebræ.

The posterior common ligament.—Lying on the dorsal surfaces of the centra of the vertebræ, and extending from the upper surface of the basi-occipital bone to the lower end of the sacrum, is a fairly broad fibrous band.

The upper part of the ligament, that which lies between the occipital bone and the axis, is often designated the posterior occipito-axoid ligament. The more important features of the posterior common ligament are these:— In the neck it extends quite across the bodies of the vertebræ, in the thoracic and lumbar regions it is broader opposite the intervertebral discs than at the middle of the bodies of the vertebræ; between these narrower portions and the vertebral centra there is loose connective tissue containing a venous plexus; the ligament is only connected with the spine at the intervertebral discs and the corresponding margins of the vertebræ, presenting throughout its course a series of attached and unattached segments.

The supra-spinous ligament.—This consists of bundles of longitudinal fibres which form a continuous cord from the seventh cervical vertebra to the sacrum. It serves to connect the tips of the spinous processes together.

GROUP II.—**The intervertebral discs.**—These are plates composed of fibrous tissue arranged in laminae externally, with a pulpy nucleus internally. They are situated between the centra of the vertebræ beginning at the axis and ending in the adult at the sacrum, but in the young child they extend even to the coccyx. The outer or circumferential portion of each disc is composed of laminae of white fibro-cartilage arranged concentrically, which run obliquely between the vertebræ and are firmly attached to both. The centre of the disc is made up of pulpy substance which when examined microscopically is seen to be composed of fine fibrous tissue containing cells. The anterior edge of each disc is firmly attached to the anterior common, and the posterior edge to the posterior common ligament. In many animals notably the seal, a very strong band glides across the dorsal aspect of the disc, this is the **conjugal ligament** (fig. 29); it connects the heads of the corresponding ribs, and the ligament is pro-

vided with a synovial membrane. A band also passes along the anterior face of the disc, and may be named the anterior conjugal ligament. In the human foetus similar bands can be dissected from the dorsal and ventral aspect

FIG. 29.—The intervertebral disc of a seal with the anterior and posterior conjugal ligaments, X' and X''.

of the discs. The posterior band is continuous with the interosseous ligament of the rib-head, whilst the anterior becomes later the middle fasciculus of the well-known stellate ligament of the costo-vertebral articulation. After

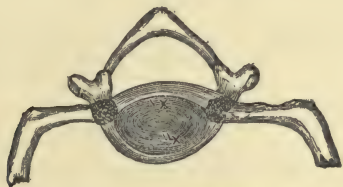

FIG. 30.—The anterior and posterior conjugal ligaments of a foetus at the seventh month.

birth the intermediate portion of these ligaments become incorporated with the intervertebral discs. The accompanying figures represent the ligaments in a foetus at the seventh month and their fate in the adult (figs. 30 and 31).

The ligamentum conjugale costarum was first described by Mayer* of Bonn, in 1834, in various mammals. It has escaped the attention of most anatomists. Prof. Humphry in his well known work on the skeleton merely refers to Mayer's observation in a foot note; Cleland unaware of Mayer's paper described the ligament in a seal in the *Edinburgh New Philosophical Journal*, 1858. These researches were unknown to me, when in 1882 I noticed the ligament whilst dissecting a seal. Later I examined the

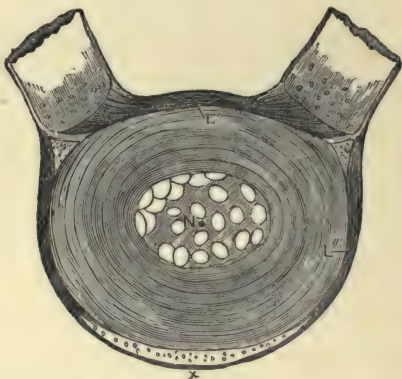

FIG. 31.—An intervertebral disc of an adult shewing the posterior conjugal ligament L' incorporated with the disc. It ends as the interosseous ligament of the ribs. The anterior conjugal ligament L'' is represented by the middle fasciculus of the stellate ligament; N. remains of the notocord.

condition of this structure in a large number of mammals, including the horse, lion, otter, fox, dog, weasel, squirrel, rabbit, calf, sheep, badger, pig, ape, &c.

John Hunter knew this ligament for there is in the Museum of the Royal College of Surgeons a specimen labelled *Hunterian*, consisting of two thoracic vertebræ of a horse so arranged as to display it.

The ligament is best developed in that part of the tho-

* Meckel's *Archiv*.

racic region of the spine where the ribs articulate with two vertebral centra.*

The interspinous and intertransverse ligaments.—These are fibrous cords resulting from the regression of muscles of the same name, occupying the spaces their names indicate, but best studied as muscles in the cervical region.

The ligamenta subflava.—Called also ligamenta intercruralia, they are plates of yellow elastic tissue alternating with the laminæ of the vertebræ from the axis to the middle of the sacrum.

A great deal of light seems to be shed on the nature of

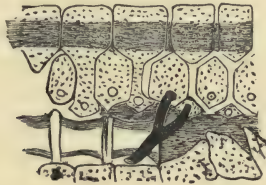

FIG. 32.—A portion of the vertebral column of a skate shewing the interneural plates.

the ligamenta subflava by studying the vertebral column of a cartilaginous fish. In the skate these ligaments are represented by pieces of cartilage hexagonal in shape, known as the interneural plates (fig. 32). The laminæ are represented by a cartilaginous pedicle known as the neural processes, these only exceptionally join the neural spines.

In the skate the ventral root of a spinal nerve leaves by a foramen in the neural process, whilst the dorsal root traverses the interneural plate.

The elementary nature of the present book prevents me

* For further details the student may consult the *Journal of Anatomy and Physiology*, vol. xviii., p. 225.

pursuing the argument to the fullest extent, but it may be mentioned that in man we have no alternation of the roots of the spinal nerves as in some of the cartilaginous fishes, nevertheless, as in them, man's spine consists of segments composite in character, thus:—

A centrum, with pedicles, laminæ and a spinous process, succeeded by a disc composed of notochordal remains, and two plates of yellow elastic cartilage—the ligamenta subflava.

The researches of American paleontologists, especially Cope's, go to support the view that the intervertebral disc may with good reason be regarded as representing a suppressed segment. In many of the remarkable batrachian forms, now extinct, unearthed in the Permian formation of Texas, the vertebral column possessed intercentra rivalling in size the true vertebral centra, and helping to form part of the bony boundaries of the neural canal.

The first real attempt to attach a morphological value to a spinal ligament was that of Rathke, in his famous *Entwicklung der Schildkröten*, 1848, where, in a masterly piece of anatomical reasoning, he shows, most conclusively that the os odontoideum of the turtle is really the representative of the body of the atlas, and that the ligamentum suspensorium, a thin fibrous band passing from that process to the margin of the foramen magnum, is the remains of the notochordal sheath.

Rathke had previously promulgated this doctrine in his *Entwicklungsgeschichte der Natter*, so far as the odontoid process is concerned. Cuvier, in his *Recherches sur les ossémens fossiles*, had previously identified the true homology of this bone by a study of its condition in the turtle and in the Matamata terrapin. Bergmann confirmed the statements of Rathke, and now the matter rests beyond dispute, after the investigations made into the subject as regards mammals, by J. Müller, Robin, and Hasse. Then, the fact that the nucleus pulposus in the middle of the interver-

tebral discs is the remains, in part, of the notochord, lends additional interest to the matter. For this last satisfactory advance we are indebted to Luschka. Although in adult mammals we find a definite ligamentum suspensorium attached only to the odontoid process, yet in birds, as Jäger* has shown in *Das Wirbelkörpergelenk der Vögel*, we find a suspensory ligament in many other parts of the column. In its most typical form the arrangement may be thus described:—

Between the centra of contiguous vertebræ is a fibro-cartilaginous ring, which is continued inwards in the form of a disc which has free anterior and posterior faces, this portion is called the meniscus; this thins towards the centre, which is always perforated. The meniscus, when perfect, divides the space between the centra of the opposed vertebra into two synovial cavities. The central perforation in the meniscus is traversed by a ligament, which in the chick contains the remains of the intervertebral portion of the notochord. In some instances the meniscus is reduced to a mere rudiment, in other cases it is united with the vertebral bodies, whilst in the caudal region, in its relation to the bodies of the vertebræ, it resembles an ordinary intervertebral disc.

There seems to be no rule by which one could predict the presence or absence of this disc. In two specimens of Rhea (*Rhea americana*) dissected by me, the discs and suspensory ligaments were absent, the vertebral centra coming into direct apposition. In the emu the meniscus is alone represented, whilst in the pigeon, fowl, and similar birds the meniscus and suspensory ligaments are present in a perfect condition; when carefully dissected, the cervical vertebræ and the discs, alternating and threaded as it were by the suspensory ligaments, present a striking appearance.

If the cervical vertebræ of a child be macerated until

* *Sitzungsberichte der Wiener Akademie*, 1858.

the intervertebral discs drop away, it will be found that the vertebral bodies will in many cases remain attached to each other by the thickened sheath surrounding the remains of the notochord; in this way it strikingly resembles the avian suspensory ligament.

In the skeleton of a modern bird not the least among the many peculiarities of its bones is the heterocœlous character of the pre-sacral vertebræ. Choosing a typical one from the middle of the cervical series, we find that the posterior articular surface of the centrum is slightly excavated from above downwards and convex from side to side; the anterior is the reverse of this, being convex from above downwards and concave from side to side. The anterior aspect resembles the curious surface on the trapezium for the metacarpal bone of man's pollex.

The origin of this curious mode of articulation among the vertebræ of birds has long been a mystery, especially as whole series of extinct avian forms from the tertiary deposits present the same peculiarity.

Prof. O. C. Marsh* has, however, described a remarkable small Cretaceous bird named *Ichthyornis*, which probably had great powers of flight and bi-concave vertebræ as in fish (hence its name), amphibians and a few reptiles. It has been suggested that in life the concavities in the vertebræ of *Ichthyornis* were occupied by plugs of cartilage or they may have been filled as in fishes with copious remnants of the notochord. The third cervical vertebra of *Ichthyornis* when viewed in vertical section is, in its anterior articulation moderately convex, transversely it is strongly concave, thus presenting a near approach to the saddle-like articulation. No other vertebræ in *Ichthyornis* present this character. The specialisation occurs at the bend of the neck and greatly facilitates motion in the vertical plane. This is the dominant movement in the neck

* "The Vertebræ of Recent Birds." *The American Journal of Science and Arts*, vol. xvii., p. 266.

of the modern bird; anything that facilitates this motion would itself tend directly to produce the modification.

Such modification of the vertebræ would naturally appear first where the neck had most motion, viz., in the anterior cervical region and would gradually extend down the neck, and so on to the sacrum if the flexion continued.

In modern birds behind the axis we find no exception to the saddle-shaped articulation in the whole cervical series. In a few birds especially that remarkable parrot, *Stringops*, the penguins, the terns, and a few others, one or more vertebræ are opisthocœlian, or imperfectly bi-concave. In the caudal series of recent birds the vertebræ preserve their original bi-concave structure.

CHAPTER XII.

THE LIGAMENTS OF THE VERTEBRAL COLUMN (*continued*).

THE ATLAS AND AXIS.

THE ligaments in connection with the first two cervical vertebræ are of sufficient importance to demand separate mention, especially as they require to be taken into consideration in questions connected with the morphology of these two extraordinary elements of the vertebral column.

The ligaments to be studied are :—

1. The transverse.
2. The check ligaments.
3. The suspensory ligament.
4. The lateral occipito-atlantal ligaments.
5. The intervertebral disc between the odontoid process and the body of the atlas.

The transverse and check ligaments.—The transverse ligament divides the ring of the atlas into two unequal parts. The anterior space lodges the odontoid process, whilst the posterior serves for the transmission of the spinal cord. The ligament, which is dense and strong, derives firm attachments from the tubercle on the inner aspect of each lateral mass of the atlas. Where it glides around the constricted portion of the neck of the odontoid process it has a synovial covering.

The check ligaments arise from the tubercles on the inner margin of the ex-occipitals, and passing transversely, meet together at the tip of the odontoid process into which they are inserted. Many textbooks of anatomy figure

them as though passing obliquely to the odontoid process from above downwards, but they maintain a direction strictly parallel with that of the transverse ligament. In two instances I have seen the check ligaments form a continuous band so that it seemed as if there were two transverse ligaments.

There can be little doubt that these two bands are repetitions of the posterior conjugal ligament. This view of the matter also occurred to Cleland. To enter into a full discussion of the relationship would be to enter step by step into the question of the morphology of the atlas and axis, and is beyond the scope of this treatise.

The suspensory ligament.—This passes from the summit of the odontoid process and joins, at the margin of the foramen magnum, the basi-occipital bone. Its nature was detected by Rathke when he showed that it was derived from the sheath of the notochord as it passed onwards to the base of the skull.

The lateral occipital-atlantal ligaments are bands of fibrous tissue passing from the lateral mass of the atlas to the jugular process of the occipital bone. Each runs parallel with the corresponding rectus capitis lateralis muscle: this muscle is simply a continuation of the inter-transversales series, and the lateral occipito-atlantal ligament results from the conversion of a posterior rectus capitis lateralis muscle into fibrous tissue, thus becoming homologous with an inter-transverse ligament.

The intervertebral disc between the odontoid process and the body of the axis.—Cunningham has shown that if, in the adult, an axis be bisected, a lenticular disc of cartilage of the shape and situation shown in fig. 33 will be exposed. It is on all sides surrounded by bone so as only to be brought into view by means of sections. It is best marked in young subjects and gradually becomes smaller as life advances, disappearing in extreme old age.

The odontoid process.—The discussion of the morphology of the atlo-axoid and occipito-axoid ligaments would be incomplete without a summary of the facts supporting the view that the odontoid process is the dissociated body of the atlas.

This evidence may be arranged in a table for convenience:—

1. The notochord passes through the process on its way from the axis to the base of the skull.
2. Between the odontoid process and axis there is a “swelling” of the notochord in the early embryo as in other intervertebral regions.



FIG. 33.—Transverse section of the body of the axis of a youth, to show the intervertebral disc between the odontoid process and the body of the axis.

3. This “swelling” is later indicated by an intervertebral disc hidden in the bone.
4. The odontoid process has independent centres.
5. It persists as an independent ossicle in chelonians, lizards, and crocodiles. In *Ornithorhynchus* it remains distinct for a very long time.
6. An epiphysial plate develops between it and the body of the axis in man and many mammals.
7. The neck of the odontoid process is embraced by a “conjugal” ligament—the transverse.

The bilateral ossific nuclei for the main portion of the mammalian odontoid process has given rise to a great

deal of speculation among morphologists. Cope* has found, in an extinct batrachian exhumed from the Permian formation of Texas, the vertebral bodies composed of two lateral pieces. The skeleton belonged to an animal named *Eryops megalcephala* of the order *Ganocephala*. This seems to indicate that in the possession of two lateral nuclei, the odontoid process retains a primitive character.

The anterior arch of the atlas.—In the previous editions of this work I expressed the view that the anterior arch of the atlas represented an ossified anterior conjugal ligament. The nature and relations of these ligaments to the intervertebral discs are considered on p. 86.

Lying between the vertebræ in the lumbar region of a mole on the ventral aspect, are some small ossicles known as hypapophyses, sub-vertebral wedge-bones or intercentra. In the remarkable lizard, *sphenodon*, the intercentra form a continuous chain in the cervical, thoracic and lumbar regions of the spine. A careful examination of these bones in the mole, convinced me that they are ossifications in the anterior conjugal ligament.

Froriep, however, describes the morphology of the anterior arch of the atlas somewhat differently. In the embryo when the cartilaginous vertebræ surround the notochord the part below this structure is known as the hypochordal clasp (spange). This hypochordal part in other regions becomes incorporated with the corresponding intervertebral disc, but in the case of the atlas it ossifies to form the ventral part of its ring. This does not seriously invalidate my view of the morphology of this element, because the part representing the ventral rim of the intervertebral disc, which is the permanent representative of the hypochordal clasp, likewise represents the anterior conjugal ligament.†

* *Proc. American Philosoph. Soc.*, vol. xix., p. 51, 1880-82.

† Gadow, "On the Evolution of the Vertebral Column of Amphibia and Amniota," *Phil. Trans.*, 1895.

CHAPTER XIII.

EXAMPLES OF METAMORPHOSIS AND REGRESSION OF
MUSCLES FROM LOWER VERTEBRATES.

INSTANCES of the transformation of muscles into ligaments are almost as frequent in the lower vertebrates as in man. It may not be uninteresting to devote a chapter to the consideration of some striking examples chosen from the horse, whales, and birds.

William Percivall in his excellent work on the "Anatomy of the Horse," 1858, adds a footnote to his account of the suspensory ligament of the fetlock, stating that Bourgelat regarded it as a tendon, but Girard as a muscle.

Percivall describes it thus:—"The suspensory ligament, so-called, I imagine, because the sesamoid bones seem to be *suspended* by it, is, perhaps, the strongest in the whole body, and is remarkable for its high degree of elastic property. It takes root, superiorly, in a projection at the upper and back part of the cannon, whence it passes, enclosed within a cellular sheath, between the splint bones, filling up their interspace. Opposite to about the terminations of these small bones, it splits into two divisions, which, diverging in their descent, become implanted into the lateral and posterior parts of the sesamoid bones, and into the fibro-cartilaginous substance uniting them. From the places of implantation, two lateral slips are continued from it downward and forward to join the extensor tendon. Between the suspensory ligament and the joint, enveloped in adipose membrane, are some large *bursæ mucosæ*. In composition and texture, this *ligament* possesses peculiari-

ties; it has a sanguineous tinge interiorly, which is not perceptible in other ligaments or in tendons; and its fibres, which are very coarse, are disposed in layers. But its chief peculiarity consists in its exhibiting an intertexture of delicate, pinky fleshy fibres which appear to be the uniting medium of the ligamentous fasciculi."

Cunningham* has studied the development of this ligament in the horse, ox, roe deer, and sambre deer, and conclusively proved that it is formed in the horse by the metamorphosis of the short flexor muscle of the middle digit into fibrous tissue. The corresponding structure in the ox, sheep, and camel, arises from the coalescence and fibrous regression of the short flexor muscles of the middle and fourth digits.

The muscles of the fore limbs of whales.—

Cetaceans abound in vestigial structures, and the forelimbs of these huge mammals which are used as fins, possess representatives of the various long flexors and extensors of the fingers, but in the majority of whales they are mainly ligamentous, and in some species the muscles are ligamentous throughout. The fore limbs of the porpoise are easily obtainable and furnish good examples of the extreme regression these muscles have undergone. Professor Struthers gives a detailed account, with exquisite drawings, of the finger muscles in whales, as well as a summary of the literature of the subject, in his "Memoir of the Anatomy of the Humpback Whale," Edinburgh, 1889, p. 46.

THE WING OF A BIRD.

A bird's wing abounds in examples of the conversion of muscular tissue into tendon. In this place we cannot do more than notice a few of the more important.

* *Journal of Anatomy and Physiology*, vol. xviii., p. 1.

In most birds the flexor carpi ulnaris is a fairly well developed muscle, but in the vulture and in the rail, *Rallus aquaticus*, razor bill, *Alca torda*, and others, this muscle is replaced by a strong thick and elastic tendon.

Mr. D'Arcy Thompson,* in a paper "On the Nature and Action of Certain Ligaments," which is worthy of careful perusal, points out that ligaments of this kind, though degenerate muscles, continue to perform the function of the muscles they represent. Tendons of this kind are developed from muscles which pass over two joints and which have a more or less ligamentous action.† This is well seen in the case of the bird's flexor carpi ulnaris, for when the elbow is flexed the tendon serves automatically to flex the wrist joint. Mr. Thompson writes that he "knows of no case in which the muscles have become purely ligamentous, it is indisputable that the stronger the wing the weaker these muscles, and the longer are their tendons in proportion to the fleshy bellies."

As a matter of fact the flexor carpi ulnaris is purely ligamentous in many birds (fig. 34).

Every student of human anatomy must have experienced a certain amount of curiosity when he dissected for the first time the plantaris muscle; this strange structure sinks into insignificance when compared with the celebrated ambiens of the bird's leg, or the tendon of the femoro-caudal in the lacertilia. Of all strange muscles, the one known as the *expansor secundariorum* (Garrod) in the bird's wing stands pre-eminent. It is a small triangular muscle arising from the quills of the last few secondary remiges at the elbow. Its remarkably long and slender tendon, which frequently traverses a fibrous pulley on the axillary margin of the *teres* muscle, runs up the arm side by side with the axillary vessels and nerves, to be inserted in the thorax into the middle of a tendon which runs from

* *Journal of Anatomy and Physiology*, vol. xviii., p. 406.

† See especially Cleland, *Ibid.*, vol. i., p. 85.

the inner side of the middle of the scapular element of the scapulo-coracoid articulation, to near the middle of the thoracic border of the sterno-coracoid articulation, at right angles to it when the fore limb is extended (fig. 34).

In the ducks and geese, among the Anseres, the tendons under consideration, when they enter the thorax, run to-

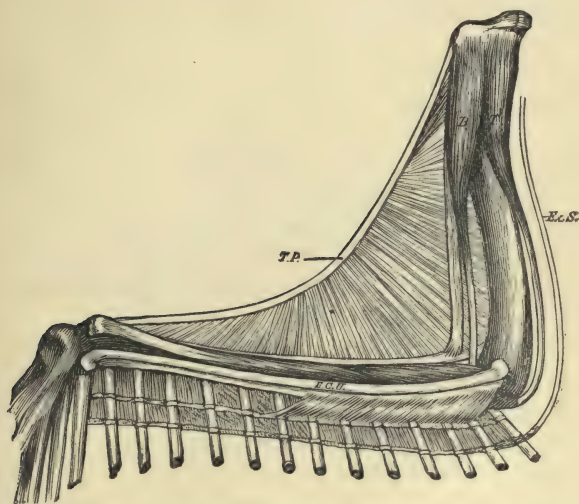

FIG. 34.—Wing of a vulture dissected to show the insertion of the expansor secundariorum and the ligamentous flexor carpi ulnaris. T. P. Tensor patagii. B. Biceps. T. Triceps. F.C.U. Flexor carpi ulnaris. Ex.S. Expansor secundariorum.

wards one another and join (after having expanded out) in the middle line in front of the œsophagus, and behind the trachea.

The taxonomic value which Garrod placed upon the *ambiens* (p. 67) and the *expansor secundariorum* will render these muscles always interesting to those ornithologists who study the anatomy of birds.

The Penguin's wing.—I know of no more instructive exercise in comparative anatomy than the dissection of the wing of a pigeon and the wing of a penguin, and the comparison of the muscles, tendons and ligaments in each. The transformation of a wing into a paddle is accompanied by very striking modifications of muscles. The wing of the penguin among bird's limbs resembles, so far as vestigial muscles are concerned, the paddle of whales among mammalian limbs.*

THE BICIPITAL LOOP IN THE THIGH OF BIRDS.

Let anyone take the trouble to dissect the thigh of a fowl from the outer side, then a most interesting arrangement of myological structures will reward his labour, but the one to which especial attention is invited, is the singular loop which transmits the tendon of the biceps muscle and a branch of the great sciatic nerve.

The great point of interest in connection with the bicipital loop is the fact that it is an exclusively avian character, at least so far as recent forms are concerned, and that with very few exceptions, among them a *Steganopod* (*Phætho*), no known bird lacks this sling.

On reflecting the skin, the most superficial muscle is the *tensor fasciæ* or *gluteus primus* as it is termed by some. If this muscle be turned up, or removed, the deep structures will be exposed; the most conspicuous is the biceps, which has the following attachments:—It arises from the upper three-fourths of the post acetabular ridge (a slight bony elevation which separates the post acetabular area from the external lateral surface of the ischium). Just in front of the *tensor fasciæ* the fibres converge to form a rounded

* Watson, "Report on the Spheniscidæ," *Zoology of the Voyage of H.M.S. "Challenger,"* and Smith, *The Owens College Reports*, vol. i., p. 239.

tendon, which on the outer side of the popliteal region is bent sharply downwards by passing through a tendinous sling or loop; it is inserted nearly half way down the fibula to a bony prominence on its outer side. The loop in question is attached to the lower end of the femur; the outer limb is slightly connected with the head of the gastrocnemius, which is situated to its outer side. A nerve to the leg and foot, derived from the great sciatic, accompanies the tendon through this sling (fig. 35). This tendinous loop, studied in the fowl and similar birds, is curious and puzzling, and evidence will be adduced in

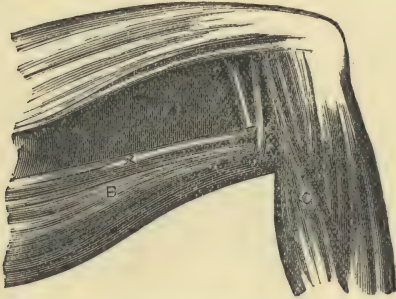

FIG. 35.—Thigh of a bird (Tinamou) dissected from the outer side to show the tendinous loop which transmits the tendon of the biceps and a nerve, the latter is represented by a \times . B. Biceps. G. Gastrocnemius.

support of this view, that it is derived from the metamorphosis of the muscular fibres of the outer head of the gastrocnemius muscle. Before doing so, however, it will be necessary to state that the muscle, here termed biceps, has not the same anatomical relationship as the muscle so named in the leg of mammals, indeed, to my mind it is certainly not homologous with that structure, and there is little utility in discussing the morphology of muscles in so highly specialised a form as that of the fowl as compared with man. In the thigh of the rhea (*Rhea americana*), the

emu (*Dromæus Novæ-hollandiæ*), *Ramphastos loco*, and many other avian forms, the loop through which the biceps tendon passes is modified in this way:—The inner limb is a tendon of great strength and of considerable thickness, but the outer limb of the loop is constituted by the muscular and tendinous fibres of that head of the gastrocnemius muscle which is attached to the external femoral condyle; hence one half of the loop is tendinous, the other muscular (fig. 36). This arrangement clearly affords the clue by which we may seek to interpret the origin of so singular a pulley, for clearly it is the result of the metamorphosis of muscle fibres.

FIG. 36.—The bicipital loop in the thigh of an emu. One half is formed by the gastrocnemius, the other half is tendinous, the nerve is represented by x. B. The Biceps.

In the lizard, *Iguana tuberculata*, if the dissection be commenced from the outer side, as in the bird, a prominent muscle, referred to by Mivart as the *ilio-peroneal*, is easily recognised. It has the following attachments and relations:—It arises from the posterior part of the outer side of the ilium, covered by the posterior portion of the tendinous origin of the gluteus maximus, and even a little overlapped by the gluteus medius. It is inserted by a strong tendon, which dips between a muscle called *peroneus primus* by Mivart, and the external head of the

gastrocnemius, into the outer side of the fibula near its summit.*

It will be necessary, before discussing the ilio-peroneal muscle, to take into consideration the muscles named *peroneus primus* and the gastrocnemius. The first muscle arises by a strong tendon from the summit of the outer side of the external condyle of the femur. It becomes tendinous below the outer malleolus; a portion of this expansion gains an insertion into the peroneal border of the fifth metatarsal bone, a little above its middle. On the posterior aspect of the ankle joint it forms a broad aponeurosis, and joins with the expansion of the gastrocnemius.

The gastrocnemius consists of two distinct parts; one arises from the internal condyle of the femur, with a slight attachment to the head of the tibia near the insertion of the semi-membranosus and semi-tendinosus. Passing downwards it becomes aponeurotic near the ankle joint, and blends with a broad tract of tissue—the plantar fascia. The second portion arises from the femur, just above the external condyle; passing down the leg it becomes aponeurotic near the ankle joint, and blends with the plantar fascia.

In very many birds the gastrocnemius arises by three heads, an inner one from the tendon of the rectus, and cnemial crest of the tibia; the middle head from between the condyles of the femur, and an outer one arising from the external condyle of that bone. Between these two heads—the middle and the external—passes the biceps tendon.

On comparing the fowl's leg muscles with those of the iguana, it becomes evident that the muscle marked peroneous primus in the iguana is really the equivalent of the

* Mivart's admirable account of the "*Myology of Iguana tuberculata*" (*Proc. Zool. Soc.*, 1867) has been to me of the utmost utility in my dissections.

outer head of the fowl's gastrocnemius, and that the bird's biceps cruris is really the representative of the ilio-peroneal of the iguana; they agree in position and especially in their relation to the great sciatic nerve.

Admitting this to be so, it will give us the steps or stages by which the bicipital sling has become fashioned. They may be briefly summarised as follows:—

1. In its original condition the so-called biceps passed between two muscles; one the third head of gastrocnemius or peroneus primus, and the other the outer head of the gastrocnemius.
2. The two muscles tend to fuse near the knee joint, and enclose the distal end of the biceps.
3. The leg becomes bent at a more or less acute angle with the thigh; this leads the biceps to drag on the muscle fibres of the gastrocnemius through which it passes. The muscular tissue in relation with the tendon of the biceps thus plays a passive part, and becomes metamorphosed into tendon.
4. The inner limb first separates from the parent muscle; the outer head may do so and form a complete tendinous sling; differentiation may not proceed so far, the outer head remaining in many birds permanently attached to the outer portion of the gastrocnemius.

The question at once arises, Have the facts any bearings on the myology of the mammalian limb? My answer is this. If the biceps femoris in man be carefully traced, the insertion is not by any means confined to the head of the fibula, but its fibres spread into a broad aponeurotic expansion covering the outer side of the leg. The relative size of the biceps in man, as Mivart points out, is much inferior to its possible development. In some forms, *e.g.*, the Agouti (*Dasyprocta aguti*), the muscle combines with the tensor fasciæ and gluteus maximus to form an almost continuous sheet of muscle, extending from the pelvis over

the outer side of the leg to the ankle joint. I was very much interested in the biceps of a rhinoceros, in whom the muscle, after being inserted into the fibula, was prolonged by means of an enormously thick and broad tendon to the ankle joint. This and similar facts induce me to venture the following explanation. The muscle in iguana called *peroneus primus*, that in birds known as outer or third head of *gastrocnemius*, the broad muscular expansion in

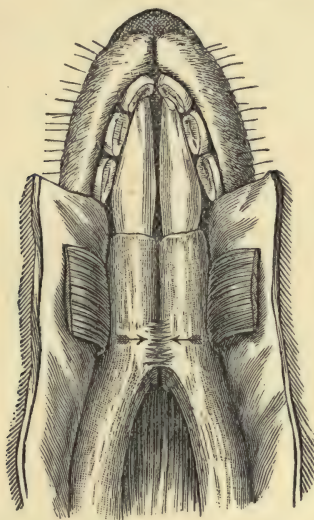

FIG. 37.—The under surface of the mandible of the kangaroo, showing the intermandibular ligament.

the Agouti, the enormous tendon of the biceps femoris in the rhinoceros, and its broad fibrous expansion in man, are morphologically identical.

The nerve which originally supplied this muscle, lies in part of its course beneath the fascia, and in part superficial to it, and is named *musculo-cutaneous*.

The inter-mandibular ligament of the kangaroo.—The mandible of *Macropus* differs from that of

Eutherians in the fact that the halves of the mandible remain movable in the situation of the symphysis throughout life. Immediately in the angle formed by the opposition of the two bones there is a well-marked transverse highly elastic ligament (fig. 37). When the mandible is deprived of soft parts with the exception of this ligament, and the rami of the mandible are separated, its elasticity is sufficient to restore them to their original position. A careful study of the ligament induces me to believe that it arises from the metamorphosis of the fibres of the mylohyoid muscle.

INDEX TO NAMES.

Albinus, 11
Albrecht, 77

Barclay-Smith, 47
Baur, 41
Bergmann, 90
Brodie, 6, 55
Brooks, 28

Camper, 69
Carwardine, 52
Cleland, 88, 95
Cope, 90, 97
Cunningham, 95, 99
Cuvier, 69, 90

Flower, 12
Freeman, 6
Froriep, 97

Gadow, 32, 95
Galton, 10, 16
Garrod, 67, 100
Gegenbaur, 40
Golgi, 4
Gruber, 10, 12, 70

Hasse, 90
Henle, 13
Howes, 7, 53, 79, 84

Humphry, 83
Hunter, 88
Hyrtl, 11

Jæger, 91
Johnson, 41

Keith, 35, 67
Kollmann, 76

Ledwich, 2
Luschka, 91

Marsh, 92
Mayer, 88
Mivart, 58, 103
Morris, 70, 76
Morse, 44
Murie, 12

Ogle, 3

Paley, 69
Parker, 45
Parsons, 15, 66, 67
Percivall, 98

Rathke, 90, 95
Retzius, 47
Robin, 90

Rolleston, 59
Rosenberg, 41
Ruge, 25, 29

Smith, 102
Struthers, 15, 99

Testut, 12, 70
Thompson, 100
Thompson, P., 76

Turner, 12
Tyson, 69

Walsham, 60
Watson, M., 11, 102
Webber, 76
Wood, 11
Wyman, 44

Young, 12

INDEX.

Bones.

Atlas, 94
 Axis, 94
 Clavicle, 51
 Epipubes, 73
 Episternal, 52
 Fibula, 41
 Intermedium, 44
 Marsupial, 73
 Odontoid, 96
 Scapula, 52
 Subvertebral, 97
 Tibia, 41
 Tibio-tarsus, 39
 Vertebrae, 92

Fasciae.

Lata, 19
 Lumbar, 20
 Palmar, 16
 Plantar, 16
 Temporal, 8
 Triangular, 75

Fibro-cartilages.

Acromio-clavicular, 51, 54
 Meniscus of birds, 91
 Meso-tarsal of birds, 47
 Sterno-clavicular, 54
 of the knee, 31

Laryngeal Cartilages, 78

Ligaments.

Alar, 35
 Annular of ankle, 38
 Anterior, of spine, 85
 Atlantal, 95
 Calcaneo-cuboid, 28
 Check, 94
 Conjugal, 86
 Coraco-acromial, 54
 Coraco-clavicular, 56
 Coraco-humeral, 57, 61
 Coraco-scapular, 7
 Costo-coracoid, 54
 Crucial, 34
 Fundiforme tarsi, 47
 Gimbernat's, 75
 Gleno-humeral, 56
 Hyo-epiglottic, 82
 Ilio-femoral, 72
 Inter-clavicular, 48, 53
 Inter-mandibular, 107
 Internal brachial, 15
 Interspinous, 89
 Intertransverse, 89
 Intervertebral, 86
 Lateral, of knee, 25
 Mucous, of knee, 35
 Occipito-atlantal, 95
 Plantar, 28
 Posterior, spinal, 85
 Rhomboid, 56
 Sacro-coccygeal, 11
 Sacro-sciatic (great), 76

Ligaments (*continued*).

- Sacro-sciatic (small), 76
- Sling, 47
- Spheno-mandibular, 7
- Stylo-hyoid, 7
- Spinal, 85
- Subflava, 89
- Supra-spinous, 86
- Supra-sternal, 52
- Suspensory of axis, 95
 - fetlock, 98
- Teres, 66
- Thyro-arytenoid (inferior), 81
- Thyro-arytenoid (superior), 78
- Transverse (atlas), 94
 - (humeral), 6
 - (scapular), 7

Muscles.

- Adductor magnus, 24
 - metatarsi, 11
- Ambiens, 67
- Azygos pharyngis, 12
- Biceps, femoris, 76, 102
- Coccygeus, 76
- Coraco-brachialis, 13
- Curvator coccygis, 11
- Dorso-epitrochlearis, 15
- Epicoraco-humeral, 59
- Epitrocheo-anconeus, 10
- Expansor secundariorum, 100
- Extensor annularis, 27
 - carpi ulnaris, 12
 - coccygis, 11
 - digitorum (brevis), 25
 - digitorum (longus), 25
 - indicis, 27
 - minimus, 27

Muscles (*continued*).

- Extensor secundus, 27
- Femoro-caudal, 33
- Flexor brevis pollicis, 13
- Flexor carpi radialis brevis, 12
 - ulnaris (birds), 100
- Gastrocnemius, 28
- Gluteus maximus, 20
 - primus, 102
 - quartus, 69
- Hyo-epiglottideus, 82
- Ilio-peroneal, 104
- Interossei, 29
- Interosseous primus volaris, 13
- Latissimo-condyloideus, 15
- Latissimus dorsi, 21
- Levator costæ, 21
- Levator humeri, 59
- Palmaris longus, 16
- Pectineus, 66
- Pectoralis minor, 62
- Peroneo-tibialis, 18
- Peroneus longus, 24
 - primus, 105
 - quartus, 25
 - quintus, 25
 - tertius, 25
- Plantaris, 17
- Pyramidalis, 73
- Radio-carpal, 12
- Rotator humeri, 14
- Scansorius, 69
- Subclavius, 57
- Tensor fascia femoris, 19
- Thyro-arytenoideus, 81
- Transversalis, 22
- Triangularis sterni, 22

CATALOGUE OF WORKS

PUBLISHED BY

H. K. LEWIS,

136 GOWER STREET, LONDON, W.C.

ESTABLISHED 1844.

Telegrams: PUBLICAVIT, LONDON.

Telephone: 10721 CENTRAL.

A. C. ABBOTT, M.D.

Professor of Hygiene and Bacteriology, and Director of the Laboratory of Hygiene, University of Pennsylvania.

THE PRINCIPLES OF BACTERIOLOGY: A Practical Manual
for Students and Physicians. Seventh Edition, with 100 Illustrations, 24 being
coloured, post 8vo, 12s. 6d. *nett.* [Just published.]

H. ALDERSMITH, M.B. LOND., F.R.C.S.

Medical Officer, Christ's Hospital, West Horsham.

RINGWORM AND ALOPECIA AREATA: Their Pathology,
Diagnosis, and Treatment. Fourth Edition, enlarged, with new Illustrations,
demy 8vo, 10s. 6d.

W. H. ALLCHIN, M.D. LOND., F.R.C.P.

University Scholar in Medicine; Member of the Senate and late Examiner in Medicine in the University; Life Governor of University College; Senior Physician to the Westminster Hospital.

AN ACCOUNT OF THE RECONSTRUCTION OF THE UNIVERSITY OF LONDON. PART I.—From the Foundation of the University to the Appointment of the First Royal Commission, 1825 to 1888. Imperial 8vo, 2s. 6d. *net.*

IZETT ANDERSON, M.D. EDIN.

Extraordinary Member of the Royal Medical Society of Edinburgh; Honorary Member of the Institute of Jamaica.

YELLOW FEVER IN THE WEST INDIES. Crown 8vo, 3s. 6d.

JAMES ANDERSON, M.D., F.R.C.P.

Late Assistant Physician to the London Hospital, &c.

NOTES ON MEDICAL NURSING from the Lectures given to the Probationers at the London Hospital. Edited by E. F. LAMPORT, Associate of the Royal Sanitary Institute. With an Introductory Biographical Notice by the late SIR ANDREW CLARK, BART. Third Edition, with Glossary, crown 8vo, 2s. 6d.

March, 1906.

G. GRANVILLE BANTOCK, M.D., F.R.C.S. EDIN.

Surgeon to the Samaritan Free Hospital for Women and Children.

ON THE TREATMENT OF RUPTURE OF THE FEMALE
Perineum Immediate and Remote. Second Edition, with Illustrations, 8vo,
3s. 6d.

FANCOURT BARNES, M.D., M.R.C.P.

Physician to the Chelsea Hospital for Women; Obstetric Physician to the Great Northern Hospital, &c

A GERMAN-ENGLISH DICTIONARY OF WORDS AND
Terms used in Medicine and its Cognate Sciences. Square 12mo, Roxburgh
binding, 9s.

Sir JAMES BARR, M.D.

Physician to the Northern Hospital, Liverpool; Medical Officer of Her Majesty's Prison, Kirkdale, &c.

THE TREATMENT OF TYPHOID FEVER, and reports of
fifty-five consecutive cases with only one death. With Introduction by Sir
W. T. GAIRDNER, M.D., LL.D., Professor of Medicine in the University of
Glasgow. With Illustrations, demy 8vo, 6s.

ASHLEY W. BARRETT, M.B. LOND., M.R.C.S., L.D.S.E.

*Consulting Dental Surgeon to the London Hospital, and late Lecturer on Dental Surgery in the Medical
School; Examiner in Dental Surgery to the Royal College of Surgeons, England.*

DENTAL SURGERY FOR MEDICAL PRACTITIONERS AND
Students of Medicine. Fourth Edition, with Illustrations, crown 8vo, 3s. 6d.
[LEWIS'S PRACTICAL SERIES].

G. A. H. BARTON, M.D.

Anæsthetist to the North-West London Hospital, &c.

A GUIDE TO THE ADMINISTRATION OF ETHYL CHLO-
ride. With Frontispiece, demy 8vo, 1s. 6d.

H. CHARLTON BASTIAN, M.A., M.D., F.R.S., F.R.C.P.

*Emeritus Professor of the Principles and Practice of Medicine in University College, London; Consulting
Physician to University College Hospital, &c.*

I.
A TREATISE ON APHASIA AND OTHER SPEECH DEFECTS.
With illustrations, medium 8vo, 15s.

II.
PARALYSES: CEREBRAL, BULBAR, AND SPINAL. A
Manual of Diagnosis for Students and Practitioners. With numerous Illustrations, 8vo, 12s. 6d.

III.
VARIOUS FORMS OF HYSTERICAL OR FUNCTIONAL
Paralysis. Demy 8vo, 7s. 6d.

W. BATESON, M.A., F.R.S.

MENDEL'S PRINCIPLES OF HEREDITY. A Defence, with
a Translation of Mendel's original Paper on Hybridisation. Crown 8vo, 4s. nett.

W. M. BEAUMONT.

Surgeon to the Bath Eye Infirmary.

THE SHADOW-TEST IN THE DIAGNOSIS AND ESTI-
mation of Ametropia. Post 8vo, 2s. 6d.

F. E. BEDDARD, M.A., F.R.S.

[See Cambridge Biological Series, page 5.]

CHARLES E. BEEVOR, M.D. LOND., F.R.C.P.

*Physician to the National Hospital for the Paralysed and Epileptic, the Great Northern Central
Hospital, and the National Orthopædic Hospital.*

DISEASES OF THE NERVOUS SYSTEM. A Handbook for
Students and Practitioners. With Illustrations, crown 8vo, 10s. 6d.
[LEWIS'S PRACTICAL SERIES].

HORATIO R. BIGELOW, M.D.

Permanent Member of the American Medical Association, &c.

PLAIN TALKS ON ELECTRICITY AND BATTERIES, WITH
Therapeutic Index. With Illustrations, crown 8vo, 4s. 6d.

JOHN FAIRBAIRN BINNIE, A.M., C.M. ABERD.

Professor of Surgery, Kansas City Medical College, &c.

MANUAL OF OPERATIVE SURGERY.

Second Edition, fully Illustrated, post 8vo, bound leather, gilt edges, 12s. 6d. net.
[Just published.]

DRS. BOURNEVILLE AND BRICON.

MANUAL OF HYPODERMIC MEDICATION.

Translated from the Second Edition, and Edited, with Therapeutic Index of Dis-
eases, by ANDREW S. CURRIE, M.D. Edin., &c. With Illustrations, crown
8vo, 3s. 6d.

RUBERT BOYCE, F.R.S., M.B., M.R.C.S.

Professor of Pathology in University College, Liverpool.

A TEXT-BOOK OF MORBID HISTOLOGY for Students and
Practitioners, With 130 coloured Illustrations, royal 8vo, 31s. 6d.

A. BROCA, M.D.

Chirurgien des Hôpitaux de Paris, &c.

AND

F. LUBET-BARBON, M.D.

Ancien interne des Hôpitaux de Paris.

MASTOID ABSCESSSES AND THEIR TREATMENT.

Translated and edited by HENRY J. CURTIS, B.S. and M.D. (Lond.), F.R.C.S. (Eng.), formerly Assistant to the Professor of Pathology, University College, London, &c. With coloured Illustrations, cr. 8vo, 6s.

MARY BULLAR & J. F. BULLAR, M.B. CANTAB., F.R.C.S.

RECEIPTS FOR FLUID FOODS. 16mo, 1s.

DUDLEY W. BUXTON, M.D., B.S., M.R.C.P.

Administrator of Anæsthetics and Lecturer in University College Hospital; Consulting Anæsthetist to the National Hospital for Paralysis and Epilepsy, Queen's Square, &c.

ANÆSTHETICS: THEIR USES AND ADMINISTRATION.

Fourth Edition, with Illustrations, crown 8vo. [LEWIS'S PRACTICAL SERIES].
[Nearly ready.]

JAMES CALVERT, B.A., B.SC., M.D. LOND.

Fellow of the Royal College of Physicians; Lecturer on Materia Medica, Pharmacology, and Therapeutics to St. Bartholomew's Hospital.

PRACTICAL PHARMACY AND PRESCRIBING FOR STUDENTS OF MEDICINE.

Being the Course in Use at St. Bartholomew's Hospital. Second Edition, crown 8vo, interleaved, 4s. 6d.

HARRY CAMPBELL, M.D., B.S. LOND., F.R.C.P.

Physician to the North-West London Hospital.

I.

THE CAUSATION OF DISEASE: An Exposition of the ultimate factors which induce it. Demy 8vo, 12s. 6d.

II.

FLUSHING AND MORBID BLUSHING: Their Pathology and Treatment. With plates and wood engravings, royal 8vo, 10s. 6d.

III.

DIFFERENCES IN THE NERVOUS ORGANISATION OF Man and Woman, Physiological and Pathological. Royal 8vo, 15s.

IV.

HEADACHE AND OTHER MORBID CEPHALIC SENSATIONS. Royal 8vo, 12s. 6d.

CAMBRIDGE BIOLOGICAL SERIES.

(General Editor: A. E. SHIPLEY, M.A., Fellow and Tutor of Christ's College).

THE VERTEBRATE SKELETON. By S. H. REYNOLDS, M.A. Trinity College, Cambridge; Lecturer and Demonstrator in Geology and Zoology at University College, Bristol. With numerous Illustrations, crown 8vo, 12s. 6d.

PRACTICAL MORBID ANATOMY. By H. D. ROLLESTON, M.D., F.R.C.P., Fellow of St. John's College, Cambridge; Assistant Physician and Lecturer on Pathology, St. George's Hospital, London; and A. A. KANTHACK, M.D., M.R.C.P., Lecturer on Pathology, St. Bartholomew's Hospital, London. Crown 8vo, 6s.

ZOOGEOGRAPHY. By F. E. BEDDARD, M.A., F.R.S. With Maps, crown 8vo, 6s.

PRACTICAL PHYSIOLOGY OF PLANTS. By F. DARWIN, M.A., F.R.S., and E. H. ACTON, M.A. Third Edition, with Illustrations, crown 8vo, 4s. 6d.

ELEMENTS OF BOTANY. By F. DARWIN, M.A., F.R.S. Second Edition, with numerous Illustrations, crown 8vo, 4s. 6d.

A MANUAL AND DICTIONARY OF THE FLOWERING PLANTS AND Ferns: Morphology, Natural History and Classification. Alphabetically arranged by J. C. WILLIS, M.A., Director of the Royal Botanic Gardens, Ceylon, &c. Second edition, 10s. 6d.

FOSSIL PLANTS, a Manual for Students of Botany and Geology. By A. C. SEWARD, M.A., F.R.S., St. John's College. In two volumes, demy 8vo. Vol. I., with Illustrations, 12s. [Vol. II. just ready.]

PALÆONTOLOGY—INVERTEBRATE. By HENRY WOODS, M.A., F.G.S., University Lecturer in Palæo-zoology, Cambridge. Third Edition, revised and enlarged, with additional Illustrations, crown 8vo, 6s.

OUTLINES OF VERTEBRATE PALÆONTOLOGY FOR STUDENTS OF Zoology. By A. S. WOODWARD, M.A. With Illustrations, demy 8vo, 14s.

THE SOLUBLE FERMENTS AND FERMENTATION. By J. REYNOLDS GREEN, Sc.D., F.R.S., Professor of Botany to the Pharmaceutical Society of Great Britain, &c. Second Edition, 8vo, 12s.

ZOOLOGY, an Elementary Textbook. By A. E. SHIPLEY, M.A., Fellow and Tutor of Christ's College, Cambridge, and E. W. MACBRIDE, M.A. (Cantab.), D.Sc. (Lond.). With numerous Illustrations, 8vo, 10s. 6d. *net*.

GRASSES: a Handbook for use in the Field and Laboratory. By H. MARSHALL WARD, Sc.D., F.R.S., Crown 8vo, 6s.

LECTURES ON THE HISTORY OF PHYSIOLOGY DURING THE SIXTEENTH, SEVENTEENTH, and EIGHTEENTH CENTURIES. By Sir M. FOSTER, K.C.B., M.P., M.D., &c., Professor of Physiology in the University of Cambridge, &c. 8vo, 9s.

THE NATURAL HISTORY OF SOME COMMON ANIMALS. By O. H. LATTEr, M.A., Science Master at Charterhouse School. Crown 8vo, 5s. *net*.

THE CLASSIFICATION OF FLOWERING PLANTS. By A. B. RENDLE, M.A. (Cantab.), D.Sc. (Lond.), Assistant in Botany, British Museum. Vol. I., Introduction, Gymnosperms, Monocotyledons. 8vo, 10s. 6d. *net*.

TREES. By H. M. WARD, Sc.D., F.R.S., Professor of Botany in the University of Cambridge, &c. Vol. I., Buds and Twigs. Vol. II., Leaves; Vol. III., Flowers. Crown 8vo, 4s. 6d. *net. each*.

MORPHOLOGY AND ANTHROPOLOGY. By W. L. H. DUCKWORTH, M.A., Fellow of Jesus College; University Lecturer in Physical Anthropology, &c. 8vo, 15s. *net*.

STUDIES FROM THE ANTHROPOLOGICAL LABORATORY. The Anatomy School, Cambridge. By the same Author. 8vo, 10s. *net*. [Just published.]

THE ORIGIN AND INFLUENCE OF THE THOROUGHBRED HORSE. By W. RIDGEWAY, M.A., &c. 8vo, 12. 6d. *net*. [Just published.]

THE MORPHOLOGY OF PLANTS. By J. C. WILLIS, M.A. [In the press.]

CAMBRIDGE GEOLOGICAL SERIES.

HANDBOOK TO THE GEOLOGY OF CAMBRIDGESHIRE. For the use of Students. By F. R. COWPER REED, M.A., F.G.S., Assistant to the Woodwardian Professor of Geology. Crown 8vo, 7s. 6d.

PETROLOGY FOR STUDENTS: An Introduction to the Study of Rocks under the Microscope. By A. HARKER, M.A., F.G.S., Fellow of St. John's College; Demonstrator in Geology (Petrology) in the University of Cambridge. Third Edition, revised, cr. 8vo, 7s. 6d.

THE PRINCIPLES OF STRATIGRAPHICAL GEOLOGY. By J. E. MARR, M.A., F.R.S., Fellow and Lecturer of St. John's College, Cambridge, cr. 8vo, 6s.

A TREATISE ON CRYSTALLOGRAPHY. By W. J. LEWIS, M.A. Professor of Mineralogy in the University of Cambridge. 8vo, 14s. *net*.

CAMBRIDGE PHYSICAL SERIES.

(General Editor: R. T. GLAZEBROOK, M.A., F.R.S., Fellow of Trinity College; Assistant Director of the Cavendish Laboratory).

HEAT AND LIGHT. By R. T. GLAZEBROOK, M.A. Crown 8vo, 5s.
The two Parts are also published separately. HEAT, 3s. LIGHT, 3s.

MECHANICS AND HYDROSTATICS. By the same Author. Crown 8vo, 8s. 6d. Also in separate Parts. Part I.—DYNAMICS, 4s. Part II.—STATICS, 3s. Part III.—HYDROSTATICS, 3s.

A TREATISE ON THE THEORY OF SOLUTION, INCLUDING PHENOMENA OF ELECTROLYSIS. By W. C. D. WHETHAM, M.A., F.R.S., Fellow of Trinity College. 8vo, 10s. *net*.

MECHANICS. By J. COX, M.A., F.R.S.C. 8vo, 9s. *net*.

ELECTRICITY AND MAGNETISM. By R. T. GLAZEBROOK, M.A., F.R.S. Crown 8vo, 7s. 6d.

CONDUCTION OF ELECTRICITY THROUGH GASES. By J. J. THOMSON, D.Sc., LL.D., F.R.S., Fellow of Trinity College, Cambridge. 8vo, 16s.

RADIO-ACTIVITY. By E. RUTHERFORD, Trinity College, Cambridge, Professor of Physics at McGill University, Montreal. Second Edition, 8vo, 12s. 6d. *net*. [Just published.]

TREATISE ON THE THEORY OF ALTERNATING CURRENTS. By A. RUSSELL, M.A., M.I.E.E., late Scholar and Assistant Lecturer, Gonville and Caius College, Cambridge. Vol I., 8vo, 12s. [Just published.]

THE STUDY OF CHEMICAL COMPOSITION, an Account of its Method and Historical Development. By IDA FREUND, Staff Lecturer and Associate, Newnham College, 8vo, 18s. *net*. [Just published.]

SOUND. By J. W. CAPSTICK, M.A., Fellow of Trinity College. [In preparation.]

J. W. CAPSTICK, M.A.

[See Cambridge Physical Series, page 6.]

ALFRED H. CARTER, M.D., M.SC. LOND.

Fellow of the Royal College of Physicians; Professor of Medicine, University of Birmingham; Senior Physician to the Queen's Hospital, Birmingham, &c.

ELEMENTS OF PRACTICAL MEDICINE.

Ninth Edition, crown 8vo.

[In the press.]

F. H. CHAMPNEYS, M.A., M.D. OXON., F.R.C.P.

Physician-Accoucheur and Lecturer on Obstetric Medicine at St. Bartholomew's Hospital: Examiner in Obstetric Medicine in the University of Oxford, &c.

I.

LECTURES ON PAINFUL MENSTRUATION. The Harveian Lectures, 1890. Roy. 8vo, 7s. 6d.

II.

EXPERIMENTAL RESEARCHES IN ARTIFICIAL RESPIRATION in Stillborn Children, and Allied Subjects. Crown 8vo, 3s. 6d.

ALEXANDER COLLIE, M.D. ABERD., M.R.C.P. LOND.

Secretary of the Epidemiological Society for Germany and Russia, &c.

ON FEVERS: THEIR HISTORY, ETIOLOGY, DIAGNOSIS, Prognosis, and Treatment. Illustrated with Coloured Plates, crown 8vo, 8s. 6d.
[LEWIS'S PRACTICAL SERIES].

E. TREACHER COLLINS, F.R.C.S.

Assistant Surgeon to the Royal London Ophthalmic Hospital, Moorfields; Hunterian Professor, Royal College of Surgeons, England, 1893-94.

RESEARCHES INTO THE ANATOMY AND PATHOLOGY OF the Eye. With 10 Plates and 28 Figures in the Text, demy 8vo, 6s.

WALTER S. COLMAN, M.D., F.R.C.P. LOND.

Assistant Physician to the National Hospital for the Paralysed and Epileptic, &c.

SECTION CUTTING AND STAINING: A Practical Introduction to Histological Methods for Students and Practitioners. Second Edition, with Illustrations, crown 8vo, 3s. 6d.

W. H. CORFIELD, M.A., M.D. OXON., F.R.C.P. LOND.

Consulting Sanitary Adviser to H. M. Office of Works; Hon. Sanitary Adviser to University College Hospital; Professor of Hygiene and Public Health in University College, London; Medical Officer of Health for St. George's, Hanover Square, &c.

I.

DWELLING HOUSES: their Sanitary Construction and Arrangements. Fourth Edition, with Illustrations, crown 8vo, 3s. 6d.

II.

DISEASE AND DEFECTIVE HOUSE SANITATION: Being Two Lectures delivered before the Harveian Society of London. With Illustrations, crown 8vo, 2s.

III.

THE ETIOLOGY OF TYPHOID FEVER AND ITS PREVENTION. Being the Milroy Lectures delivered at the Royal College of Physicians, 1902. Demy 8vo, 2s. 6d.

J. COX, M.A., F.R.S.C.

[See Cambridge Physical Series, page 6.]

CHARLES CREIGHTON, M.A., M.D.

Formerly Demonstrator of Anatomy in the University of Cambridge.

I.

A HISTORY OF EPIDEMICS IN BRITAIN. Vol. I., From A.D. 664 to the Extinction of the Plague. Demy 8vo, 18s. Vol. II., From the Extinction of the Plague to the Present Time. Demy 8vo, 20s.

II.

ILLUSTRATIONS OF UNCONSCIOUS MEMORY IN DISEASE, including a Theory of Alteratives. Post 8vo, 6s.

H. RADCLIFFE-CROCKER, M.D. LOND., F.R.C.P.

Physician for Diseases of the Skin in University College Hospital, &c.

I.

DISEASES OF THE SKIN; THEIR DESCRIPTION, PATHOLOGY, Diagnosis, and Treatment. With special Reference to the Skin Eruptions of Children, and an Analysis of Fifteen Thousand Cases of Skin Disease. Third Edition, with 76 Plates and 112 Illustrations, 2 vols., med. 8vo, 30s. *nett*.

II.

THE CONDITIONS WHICH MODIFY THE CHARACTERS of Inflammations of the Skin, and their Influence on Treatment. Being the Lettsomian Lectures at the Medical Society of London, 1903. 8vo, 2s. 6d.

J. SADLER CURGENVEN, M.R.C.S., L.R.C.P.

THE CHILD'S DIET, crown 8vo, 1s. 6d. *nett*.

F. DARWIN, M.A., F.R.S.

[See Cambridge Biological Series, page 5.]

ROBERT W. DOYNE, F.R.C.S.

Surgeon to the Oxford Eye Hospital; Ophthalmic Surgeon to St. John's Hospital, Cowley, and to the Bourton on Water Cottage Hospital.

NOTES ON THE MORE COMMON DISEASES OF THE EYE.
With Test Types, crown 8vo, 2s.

W. L. H. DUCKWORTH, M.A.

[See Cambridge Biological Series, page 5.]

PROF. A. DÜHRSEN, M.D.

Professor in Midwifery and Gynæcology in the University of Berlin.

I.

A MANUAL OF GYNÆCOLOGICAL PRACTICE FOR STUDENTS and Practitioners. Second English, translated and edited from the Sixth German edition, by JOHN W. TAYLOR, F.R.C.S., Professor of Gynæcology, the University of Birmingham, and FREDERICK EDGE, M.D. LOND., M.R.C.P., F.R.C.S., Surgeon to the Wolverhampton and District Hospital for Women. With 125 Illustrations, crown 8vo, 3s. 6d. *nett*.

II.

A MANUAL OF OBSTETRIC PRACTICE FOR STUDENTS and Practitioners. Translated and edited from the Sixth German Edition, by JOHN W. TAYLOR and FREDERICK EDGE. With Illustrations, crown 8vo, 3s. 6d. *nett*.

EDWARD J. EDWARDES, M.D. LOND.

Member of the Royal College of Physicians, London.

A CONCISE HISTORY OF SMALL-POX AND VACCINATION
in Europe. Crown 8vo, 2s. 6d. *nett*.

W. ELDER, M.D., F.R.C.P. EDIN.

Physician to Leith Hospital.

APHASIA AND THE CEREBRAL SPEECH MECHANISM.
With Illustrations, demy 8vo, 10s. 6d.

W. D'ESTE EMERY, M.D., B.SC. LOND.

Assistant Bacteriologist to the Laboratories of the Royal Colleges of Physicians and Surgeons, London; formerly Lecturer on Pathology and Bacteriology in the University of Birmingham, &c.

A HANDBOOK OF BACTERIOLOGICAL DIAGNOSIS FOR
Practitioners (including Instructions for the Clinical Examination of the Blood).
With 2 Coloured Plates and 33 Illustrations, crown 8vo, 5s. 6d.

[LEWIS'S PRACTICAL SERIES].

W. SOLTAU FENWICK, M.D., B.S. LOND., M.R.C.P.

Physician to Out-patients at the Evelina Hospital for Sick Children; Senior Physician to the London Temperance Hospital.

I.
DISORDERS OF DIGESTION IN INFANCY AND CHILD-
hood. With Illustrations, demy 8vo, 10s. 6d.

II.
THE DYSPEPSIA OF PHTHISIS: Its Varieties and Treat-
ment, including a Description of Certain Forms of Dyspepsia associated with
the Tubercular Diathesis. Demy 8vo, 6s.

G. H. FINK, M.R.C.S., L.S.A. LOND.

Major, Indian Medical Service (Retired).

CANCER, AND PRECANCEROUS CHANGES, their Origin and
Treatment. 8vo, 5s.

W. H. RUSSELL FORSBROOK, M.D. LOND., M.R.C.S.

Consulting Medical Officer to the Government of the Cape of Good Hope; formerly Surgical Registrar to Westminster Hospital.

A DISSERTATION ON OSTEO-ARTHRITIS. Demy 8vo, 5s.

SIR M. FOSTER, K.C.B., M.D., ETC.

[See Cambridge Biological Series, page 5.]

J. MILNER FOTHERGILL, M.D., M.R.C.P.

Late Physician to the City of London Hospital for Diseases of the Chest, Victoria Park, &c.

I.
INDIGESTION AND BILIOUSNESS. Second Edition, post 8vo, 7s. 6d.

II.
GOUT IN ITS PROTEAN ASPECTS. Post 8vo, 7s. 6d.

III.
THE TOWN DWELLER: His Needs and His Wants. With an
Introduction by SIR B. W. RICHARDSON, M.D., LL.D., F.R.S. Post 8vo, 3s. 6d.

R. HINGSTON FOX, M.D. BRUX., M.R.C.P. LOND.

WILLIAM HUNTER: Anatomist, Physician, Obstetrician,
(1718-1783). With notices of his friends CULLEN, SMELLIE, FOTHERGILL and
BAILLIE. With seven Portrait-Prints, Chronological Chart of Life and Times,
and View of Hunter's Birthplace, 8vo, 4s. 6d. *nett.*

IDA FREUND.

[See Cambridge Physical Series, page 6.]

PROFESSOR DR. PAUL FÜRBRINGER.

Director of the Friedrichshain Hospital, Berlin, &c.

TEXT-BOOK OF DISEASES OF THE KIDNEYS AND
Genito-Urinary Organs. Translated by W. H. GILBERT, M.D., Physician in
Baden-Baden, &c. Vol. I., demy 8vo, 7s. 6d. Vol. II., demy 8vo, 10s. 6d.

SIR DOUGLAS GALTON.

*Late Royal Engineers, K.C.B., Hon. D.C.L., LL.D., F.R.S., Assoc. Inst. C.E., M.I.Mech.E., F.S.A.,
F.G.S., F.L.S., F.C.S., F.R.G.S., &c.*

HEALTHY HOSPITALS. Observations on some points con-
nected with Hospital Construction. With Illustrations, 8vo, 10s. 6d.

JOHN HENRY GARRETT, M.D.

*Licentiate in Sanitary Science and Diplome in Public Health, Universities of Durham and
Cambridge, &c.*

THE ACTION OF WATER ON LEAD; being an inquiry into the
Cause and Mode of the Action and its Prevention. Crown 8vo, 4s. 6d.

R. T. GLAZEBROOK, M.A., F.R.S.

[See Cambridge Physical Series, page 6.]

E. W. GOODALL, M.D. LOND.

*Medical Superintendent of the Eastern Hospital of the Metropolitan Asylums Board, formerly
Medical Registrar to Guy's Hospital,*

AND

J. W. WASHBOURN, C.M.G., M.D. LOND.

*Fellow of the Royal College of Physicians; Physician to the London Fever Hospital; Assistant
Physician to Guy's Hospital, and Lecturer in the Medical School.*

A MANUAL OF INFECTIOUS DISEASES. Illustrated with Plates,
Diagrams, and Charts, demy 8vo, 15s.

JAMES F. GOODHART, M.D. ABERD., F.R.C.P.

Physician to Guy's Hospital, and Consulting Physician to the Evelina Hospital for Sick Children.

ON COMMON NEUROSES: or the Neurotic Element in Disease
and its Rational Treatment. Second Edition, crown 8vo, 3s. 6d.

GEORGE M. GOULD, A.M., M.D.

Ophthalmic Surgeon to the Philadelphia Hospital, &c.

I.

THE STUDENT'S MEDICAL DICTIONARY: including all the
words and phrases generally used in Medicine, with their proper pronunciation
and definitions, based on recent medical literature. Eleventh Edition, with
elaborate Tables and many Illustrations, 8vo, 14s. *nett*.

II.

A POCKET MEDICAL DICTIONARY, Giving the Pronuncia-
tion and Definition of 30,000 of the Principal Words used in Medicine and the
Collateral Sciences. Fourth Edition, bound limp, 32mo, 5s. *nett*.

WILLIAM GRAY, M.D., C.M. (EDIN.).

INFLUENZA, with Special Reference to some Peculiar Symptoms. 8vo, 3s. 6d.

J. REYNOLDS GREEN, SC.D., F.R.S.

[See Cambridge Biological Series, page 5.]

DR. JOSEF GRUBER.

Professor of Otology in the University of Vienna, Etc.

A TEXT-BOOK OF THE DISEASES OF THE EAR.

Translated from the Second German edition, and Edited, with additions, by EDWARD LAW, M.D., C.M. EDIN., M.R.C.S. ENG., Surgeon to the London Throat Hospital for Diseases of the Throat, Nose and Ear; and COLEMAN JEWELL, M.B. LOND., M.R.C.S. ENG., late Surgeon and Pathologist to the London Throat Hospital. Second English Edition, with 165 Illustrations, and 70 coloured figures on 2 lithographic plates, royal 8vo, 28s.

F. DE HAVILLAND HALL, M.D., F.R.C.P. LOND.

Physician to the Westminster Hospital; President of the Laryngological Society of London,
AND

HERBERT TILLEY, M.D., B.S. LOND., F.R.C.S. ENG.

Surgeon to the Throat Hospital, Golden Square; Lecturer on Diseases of the Nose and Throat, London Post-Graduate College and Polyclinic.

DISEASES OF THE NOSE AND THROAT. Second edition, thoroughly revised, with 2 coloured Plates and 80 Illustrations, crown 8vo, 10s. 6d.

[LEWIS'S PRACTICAL SERIES].

H. J. HANSEN.

AND

W. SORENSEN.

Fellow Royal Danish Academy, Copenhagen.

ON TWO ORDERS OF ARACHNIDA OPILIONES. Especially the Sub-order, Cyphophthalmi and Ricinulei, namely the Cryptostemmatoidae. With 9 plates, 4to, 15s. nett.

[Just published.]

A. HARKER, M.A., F.G.S.

[See Cambridge Geological Series, page 6.]

VINCENT DORMER HARRIS, M.D. LOND., F.R.C.P.

Physician to the City of London Hospital for Diseases of the Chest, Victoria Park; Examining Physician to the Royal National Hospital for Consumption and Diseases of the Chest, Ventnor, &c.,
AND

EDWIN CLIFFORD BEALE, M.A., M.B. CANTAB., F.R.C.P.

Physician to the City of London Hospital for Diseases of the Chest, Victoria Park, and to the Great Northern Central Hospital, &c.

THE TREATMENT OF PULMONARY CONSUMPTION.

A Practical Manual. Crown 8vo, 10s. 6d.

[LEWIS'S PRACTICAL SERIES].

Drs. HARVEY and DAVIDSON'S

SYLLABUS OF MATERIA MEDICA. Revised in accordance with the "British Pharmacopœia," 1898, by WILLIAM MARTINDALE, F.L.S., F.C.S., Member of Council of Pharmaceutical Society, and late Examiner; Joint Author of "The Extra Pharmacopœia." Tenth Edition, foolscap 16mo, 1s. *nett*.

W. S. HEDLEY, M.D.

Medical Officer in charge of the Electro-Therapeutic Department of the London Hospital.

I.

THE HYDRO-ELECTRIC METHODS IN MEDICINE.

Second Edition, with Illustrations, demy 8vo, 4s. 6d.

II.

CURRENT FROM THE MAIN: The Medical Employment of Electric Lighting Currents. With Illustrations, demy 8vo, 2s. 6d.

III.

PRACTICAL MUSCLE-TESTING; AND, THE TREATMENT of Muscular Atrophies. With Illustrations, demy 8vo, 3s. 6d.

H. HELBING, F.C.S.

MODERN MATERIA MEDICA: For Medical Men, Pharmacists, and Students. Fourth Edition, 8vo, 8s. *nett*.

HERBERT T. HERRING, M.B., B.S. (DURH.), M.R.C.S.

THE STERILISATION OF URETHRAL INSTRUMENTS, and their Use in some Urinary Complaints. With Illustrations, demy 8vo, 5s.

C. HIGGENS, F.R.C.S.

Ophthalmic Surgeon to Guy's Hospital; Lecturer on Ophthalmology at Guy's Hospital Medical School.

A MANUAL OF OPHTHALMIC PRACTICE.

Second Edition, revised and edited by A. W. ORMOND, F.R.C.S.E., Assistant Surgeon, Royal Eye Hospital, Southwark, &c. With 66 Illustrations, crown 8vo, 7s. 6d. [LEWIS'S PRACTICAL SERIES].

BERKELEY HILL, M.B. LOND., F.R.C.S.

Professor of Clinical Surgery in University College; Surgeon to University College Hospital and to the Lock Hospital;

AND

ARTHUR COOPER, L.R.C.P., M.R.C.S.

Surgeon to the Westminster General Dispensary.

SYPHILIS AND LOCAL CONTAGIOUS DISORDERS.

Second Edition, entirely re-written, royal 8vo, 18s.

JAMES HINSHELWOOD, M.A., M.D., F.F.P.S. GLAS.

Surgeon to the Glasgow Eye Infirmary.

LETTER-, WORD- AND MIND-BLINDNESS.

Crown 8vo, 3s.

H. LEWIS JONES, M.A., M.D., F.R.C.P.

Medical Officer in charge of the Electrical Department in St. Bartholomew's Hospital; President of the British Electro-Therapeutic Society, &c.

MEDICAL ELECTRICITY. A Practical Handbook for Students and Practitioners. Fourth Edition, thoroughly revised and enlarged, with 12 plates and 168 Illustrations, demy 8vo, 12s. 6d. *nett*.

[LEWIS'S PRACTICAL SERIES].

L. VERNON JONES, M.D.

GONORRHOËAL ARTHRITIS, its Pathology, Symptoms, and Treatment. With Illustrations, crown 8vo, 2s. 6d.

T. N. KELYNACK, M.D.

Pathologist to the Manchester Royal Infirmary; Demonstrator and Lecturer on Pathology in the Owens College.

A CONTRIBUTION TO THE PATHOLOGY OF THE VER-
iform Appendix. With Illustrations, large 8vo, 10s. 6d.

HENRY R. KENWOOD, M.B., D.P.H., F.C.S.

Professor of Hygiene and Public Health at University College, London, and Medical Officer of Health and Public Analyst for Stoke Newington and Finchley.

PUBLIC HEALTH LABORATORY WORK. The part on Public Health Bacteriological Work contributed by W. G. SAVAGE, M.D., B.Sc., D.P.H., Medical Officer of Health, Colchester, formerly Assistant to the Professor of Pathology, with Charge of the Bacteriological Department, University College, London, &c. Third Edition, with Illustrations, cr. 8vo, 10s. 6d.

[LEWIS'S PRACTICAL SERIES].

NORMAN KERR, M.D., F.L.S.

President of the Society for the Study of Inebriety; Consulting Physician, Dalrymple Home for Inebriates, &c.

INEBRIETY OR NARCOMANIA: its Etiology, Pathology, Treatment, and Jurisprudence. Third Edition, 8vo, 7s. 6d. *nett*.

DR. PHILALETES KUHN.

Staff Surgeon to the Imperial Troops of the South West African Protectorate.

INOCULATION AGAINST MALARIA.

Translated by H. A. NESBIT, M.A., with a Table of Curves. 8vo, 2s. *nett*.

F. CHARLES LARKIN, F.R.C.S. ENG.

Surgeon to the Stanley Hospital; late Assistant Lecturer in Physiology in University College, Liverpool,

AND

RANDLE LEIGH, M.B., B.SC. LOND.

Senior Demonstrator of Physiology in University College, Liverpool.

OUTLINES OF PRACTICAL PHYSIOLOGICAL CHEMISTRY.

Second Edition, with Illustrations, crown 8vo, paper 2s. 6d. *nett*, or cloth 3s. *nett*.

O. H. LATTER, M.A.

[See Cambridge Biological Series, page 5.]

J. WICKHAM LEGG, F.R.C.P.

Formerly Assistant Physician to Saint Bartholomew's Hospital, and Lecturer on Pathological Anatomy in the Medical School.

I.

ON THE BILE, JAUNDICE, AND BILIOUS DISEASES.

With Illustrations in chromo-lithography, roy. 8vo, 25s.

II.

A GUIDE TO THE EXAMINATION OF THE URINE.

Seventh Edition, edited and revised, by H. LEWIS JONES, M.D., M.A., F.R.C.P., Medical Officer in charge of the Electrical Department in St. Bartholomew's Hospital. With Illustrations, fcap. 8vo, 3s. 6d.

ARTHUR H. N. LEWERS, M.D. LOND., F.R.C.P. LOND.

Senior Obstetric Physician to the London Hospital, and Lecturer on Midwifery, London Hospital Medical School; Examiner in Midwifery and Diseases of Women at the Conjoint Board of the Royal College of Physicians of London, and of the Royal College of Surgeons of England; late Examiner in Obstetric Medicine to the University of London, &c.

I.

CANCER OF THE UTERUS: A Clinical Monograph on its Diagnosis and Treatment. With the After Results in Seventy-Three Cases Treated by Radical Operation. With 3 coloured Plates and 51 original Illustrations, 8vo, 10s. 6d. *nett*.

II.

A PRACTICAL TEXTBOOK OF THE DISEASES OF WOMEN.

Sixth Edition, with 166 Illustrations and 4 coloured Plates, crown 8vo, 10s. 6d.

[LEWIS'S PRACTICAL SERIES].

PROF. W. J. LEWIS, M.A.

[See Cambridge Geological Series, page 6.]

ROBERT LINDSAY, A.M., M.B., F.R.C.S.E.

Retired Surgeon, Army Medical Department.

AN ESSAY ON MALARIA AND ITS CONSEQUENCES.

Crown 8vo, 4s.

WILLIAM A. M'KEOWN, M.D., M.CH.

Surgeon to the Ulster Eye, Ear, and Throat Hospital, Belfast; Member of the Senate of the Royal University of Ireland; Lecturer on Ophthalmology and Otology, Queen's College, Belfast.

A TREATISE ON "UNRIPE" CATARACT, and its Successful Treatment by Operation, with Tables comprising 151 Cases. With Illustrations. royal 8vo, 12s. 6d. *nett*.

DONALD J. MACKINTOSH, M.B., M.V.O.

Medical Superintendent, Western Infirmary, Glasgow.

SKIAGRAPHIC ATLAS OF FRACTURES AND DISLOCATIONS, with Notes on Treatment, for the use of Students. With 80 plates, demy 4to, 12s. 6d. *nett*.

J. M. H. MACLEOD, M.A., M.D., M.R.C.P.

Assistant Physician for Diseases of the Skin, Charing Cross Hospital; Physician for Diseases of the Skin, Victoria Hospital for Children; Lecturer on Skin Diseases, London School of Tropical Medicine.

PRACTICAL HANDBOOK OF THE PATHOLOGY OF THE Skin. An Introduction to the Histology, Pathology, and Bacteriology of the Skin, with Special Reference to Technique. With 40 Plates, 8 being in Colours, from original Drawings, demy 8vo, 15s. *nett*.

J. E. MARR, M.A.

[See Cambridge Geological Series, page 6.]

JEFFERY A. MARSTON, M.D., C.B., F.R.C.S., M.R.C.P. LOND.

Surgeon General Medical Staff (Retired).

NOTES ON TYPHOID FEVER: Tropical Life and its Sequelæ. Crown 8vo, 3s. 6d.

WILLIAM MARTINDALE, F.L.S., F.C.S.

Late President and Examiner of the Pharmaceutical Society,

AND

W. WYNN WESTCOTT, M.B. LOND., D.P.H.

H.M.'s Coroner for North-East London.

THE EXTRA PHARMACOPŒIA. Eleventh Edition, revised by W. HARRISON MARTINDALE, PH.D., F.C.S., and W. WYNN WESTCOTT, M.B., &c., limp roan, med. 24mo, 9s. 6d. *nett*.

W. HARRISON MARTINDALE, PH.D., F.C.S.

A SYNOPSIS OF THE PRINCIPAL CHANGES IN THE United States Pharmacopœia, effected by the eighth decennial revision, 1900, Official from Sept. 1, 1905, compared with that of 1890, and the British Pharmacopœia 1898, post 8vo, 2s. *nett*.

[Presented with each copy of the "Extra Pharmacopœia."]

WILLIAM MARTINDALE, F.C.S.*Late Examiner of the Pharmaceutical Society, &c.***I.****COCA, AND COCAINE:** their History, Medical and Economic Uses, and Medicinal Preparations. Fourth Edition, fcap. 8vo, 2s.**II.****ANALYSES OF TWELVE THOUSAND PRESCRIPTIONS:** being Statistics of the Frequency of Use therein of all Official and Unofficial Preparations. Fcap. 4to, 2s. 6d. *nett*.

MATERIA MEDICA LABELS.

Adapted for Public and Private Collections. Compiled from the British Pharmacopœia of 1898 and other sources. The Labels are arranged in Two Divisions:—

Division I.—Comprises Chemical Materia Medica, including Alcohols, Alkaloids, Sugars, and Neutral Bodies.**Division II.**—Comprises, with few exceptions, Substances of Organized Structure, obtained from the Vegetable and Animal Kingdoms.On gummed paper, 12s. 6d. *nett*.

** Specimens of the Labels, of which there are about 500, will be sent on application

C. W. MANSELL MOULLIN, M.D. OXON., F.R.C.S.*Surgeon to and Lecturer on Surgery at the London Hospital; Examiner in Surgery at the University of Oxford, &c.***I.****INFLAMMATION OF THE BLADDER AND URINARY** Fever. 8vo, 5s.**II.****ENLARGEMENT OF THE PROSTATE:** its Treatment and Radical Cure. Third edition, with plates, 8vo, 6s. [*Just published.*]**III.****SPRAINS; THEIR CONSEQUENCES AND TREATMENT.** Second Edition, crown 8vo, 4s. 6d.

GEORGE R. MURRAY, M.A., M.D. CAMB., F.R.C.P.*Heath Professor of Comparative Pathology in the University of Durham; Physician to the Royal Infirmary, Newcastle.***DISEASES OF THE THYROID GLAND.** Part I., MYXŒDEMA AND CRETINISM. With 25 Illustrations, demy 8vo, 7s. 6d.

WILLIAM MURRAY, M.D., F.R.C.P. LOND.**I.****ROUGH NOTES ON REMEDIES.** Fourth Edition, with additional Chapter on Rothbury as a Health Resort. Crown 8vo, 4s. *nett*.**II.****ILLUSTRATIONS OF THE INDUCTIVE METHOD IN MEDICINE.** Crown 8vo, 3s. 6d.

WILLIAM MURRELL, M.D., F.R.C.P.

Physician to, and Lecturer on Clinical Medicine and Joint Lecturer on the Principles and Practice of Medicine at, the Westminster Hospital; Examiner in Materia Medica in the University of Glasgow.

WHAT TO DO IN CASES OF POISONING. Ninth Edition,
royal 32mo, 3s. 6d.

GEORGE OLIVER, M.D. LOND., F.R.C.P. LOND.

I.

BLOOD-PRESSURE AND TISSUE-LYMPH CIRCULATION:
The Oliver-Sharpey Lectures, 1904, with addenda. [Preparing.]

II.

A CONTRIBUTION TO THE STUDY OF THE BLOOD AND BLOOD-PRESSURE; founded on Portions of the Croonian Lectures delivered before the Royal College of Physicians, London, 1896, with Considerable Extensions. With Illustrations, demy 8vo, 7s. 6d.

III.

HARROGATE AND ITS WATERS: Notes on the Climate of Harrogate, and on the Chemistry of the Mineral Spring. With Map of the Wells, crown 8vo, 2s. 6d.

IV.

ON BEDSIDE URINE TESTING: a Clinical Guide to the Observation of Urine in the course of Work. Fourth Edition, fcap. 8vo, 3s. 6d.

DR. A. ONODI.

Lecturer on Rhino-Laryngology in the University of Budapest.

THE ANATOMY OF THE NASAL CAVITY, AND ITS ACCESSORY SINUSES. An Atlas for Practitioners and Students. Translated by ST CLAIR THOMSON, M.D. LOND., F.R.C.S. ENG., M.R.C.P. LOND. With plates, small 4to, 6s. nett.

SAML. OSBORN, F.R.C.S.

Knight of Grace of the Order of St. John of Jerusalem; Lecturer and Examiner to the St. John Ambulance Association; Surgeon to the Hospital for Women, Soho Square, &c.

I.

AMBULANCE LECTURES: FIRST AID TO THE INJURED.
Fourth Edition, with Illustrations, fcap. 8vo, 2s.

II.

AMBULANCE LECTURES: HOME NURSING AND HYGIENE. Third Edition, with Illustrations, fcap. 8vo, 2s.

WILLIAM OSLER, M.D., F.R.C.P. LOND., F.R.S.

Regius Professor of Medicine, University of Oxford; President of the Association of American Physicians; late Professor of Medicine, Johns Hopkins University, and Physician-in-Chief Johns Hopkins Hospital, Baltimore.

I.

ÆQUANIMITAS. With other Addresses to Medical Students, Nurses, and Practitioners of Medicine, Third impression, post 8vo, 7s. 6d.

II.

ON CHOREA AND CHOREIFORM AFFECTIONS. Large 8vo, 5s.

III.

THE CEREBRAL PALSIES OF CHILDREN. A Clinical Study from the Infirmary for Nervous Diseases, Philadelphia. Demy 8vo, 5s.

WILLIAM OSLER, M.D., F.R.S., F.R.C.P. LOND.

AND

THOMAS McCRAE, M.B. TOR., L.R.C.P. LOND.

Of the Johns Hopkins Hospital, Baltimore.

CANCER OF THE STOMACH; a Clinical Study. With Illustrations, med. 8vo, 6s.

KURRE W. OSTROM.

Instructor in Massage and Swedish Movements in the Philadelphia Polyclinic and College for Graduates in Medicine.

MASSAGE AND THE ORIGINAL SWEDISH MOVEMENTS; their application to various diseases of the body. Sixth Edition, with 115 Illustrations, crown 8vo, 3s. 6d. *nett.* [Just published.]

CHARLES A. PARKER. F.R.C.S. EDIN.

Assistant Surgeon to the Hospital for Diseases of the Throat, Golden Square, London.

POST-NASAL GROWTHS. Demy 8vo, 4s. 6d.

ROBERT W. PARKER.

Senior Surgeon to the East London Hospital for Children; Surgeon to the German Hospital.

DIPHTHERIA: ITS NATURE AND TREATMENT, WITH Special Reference to the Operation, After-Treatment, and Complications of Tracheotomy. Third Edition, with Illustrations, 8vo, 6s.

LOUIS PARKES, M.D., D.P.H. LOND. UNIV.

Fellow of the Royal Sanitary Institute; Lecturer on Public Health at St. George's Hospital Medical School; Medical Officer of Health for Chelsea,

AND

HENRY R. KENWOOD, M.B., D.P.H., F.C.S.

Fellow of the Royal Sanitary Institute and Member of the Board of Examiners; Professor of Hygiene and Public Health at University College, London, &c.

HYGIENE AND PUBLIC HEALTH. Second edit., with 88 Illustrations,
crown 8vo, 12s. [LEWIS'S PRACTICAL SERIES].

LOUIS PARKES, M.D., D.P.H. LOND. UNIV.

INFECTIOUS DISEASES, NOTIFICATION AND PREVENTION. Fcap. 8vo, cloth, 2s. 6d.

LESLIE PHILLIPS, M.D.

Surgeon to the Birmingham and Midland Skin and Lock Hospital.

MEDICATED BATHS IN THE TREATMENT OF SKIN DISEASES. Crown 8vo, 4s. 6d.

J. E. PLATT, M.S. LOND., F.R.C.S.

Honorary Surgeon to the Hulme Dispensary; Surgical Officer to the Cancer Hospital, Manchester, &c.

A CONTRIBUTION TO THE SURGERY OF FRACTURES
and Dislocations of the Upper Extremity, based upon an analysis of about 700
Consecutive Cases observed at the Manchester Royal Infirmary. With Illustrations, royal 8vo, 10s.

G. V. POORE, M.D., F.R.C.P.

Professor of Medical Jurisprudence, University College; Assistant Physician to, and Physician in charge of the Throat Department of, University College Hospital.

LECTURES ON THE PHYSICAL EXAMINATION OF THE
Mouth and Throat. With an Appendix of Cases. 8vo, 3s. 6d.

SIR RICHARD DOUGLAS POWELL, Bart., M.D. LOND., F.R.C.P.

Physician Extra-ordinary to His Majesty the King; Physician to the Middlesex Hospital; Consulting Physician to the Brompton Hospital, &c.

THE LUMLEIAN LECTURES ON THE PRINCIPLES WHICH
Govern Treatment in Diseases and Disorders of the Heart. With coloured
Diagrams, demy 8vo, 6s.

BY THE SAME AUTHOR

DISEASES OF THE LUNGS AND PLEURÆ, INCLUDING
Consumption. Fourth Edition, with coloured plates and wood engravings,
8vo, 18s.

TABLE OF PHYSICAL EXAMINATION OF THE LUNGS:
with Note on International Nomenclature of Physical Signs (reprinted from
SIR R. D. POWELL'S "Diseases of the Lungs"). On one sheet, 6d.

D'ARCY POWER, M.A., M.B. OXON., F.R.C.S. ENG.

Surgeon to St. Bartholomew's Hospital; Senior Surgeon to the Victoria Hospital for Children, Chelsea; Examiner in the University of Durham; Member of the Conjoint Examining Board of the Royal College of Physicians (Lond.) and of Surgeons (Eng.).

THE SURGICAL DISEASES OF CHILDREN AND THEIR
Treatment by Modern Methods. With Illustrations, crown 8vo, 10s. 6d.
[LEWIS'S PRACTICAL SERIES].

URBAN PRITCHARD, M.D. EDIN., F.R.C.S. ENG.

Professor of Aural Surgery at King's College, London; Aural Surgeon to King's College Hospital; Senior Surgeon to the Royal Ear Hospital.

HANDBOOK OF DISEASES OF THE EAR FOR THE USE
of Students and Practitioners. Fourth Edition, with Illustrations, crown 8vo.
[LEWIS'S PRACTICAL SERIES].
[In preparation.]

DR. THEODOR PUSCHMANN.

Public Professor in Ordinary at the University of Vienna.

A HISTORY OF MEDICAL EDUCATION FROM THE MOST
Remote to the Most Recent Times. Translated and edited by EVAN H. HARE,
M.A. OXON., F.R.C.S. ENG., L.S.A. Demy 8vo, 21s.

C. H. RALFE, M.A., M.D. CANTAB., F.R.C.P. LOND.

Assistant Physician to the London Hospital; Examiner in Medicine to the University of Durham, &c., &c.

A PRACTICAL TREATISE ON DISEASES OF THE KID-
neys and Urinary Derangements. With Illustrations, crown 8vo, 10s. 6d.
[LEWIS'S PRACTICAL SERIES].

LOUIS BATHE RAWLING, M.B., B.C. (CANT.), F.R.C.S. (ENG.).

Assistant Surgeon, Senior Demonstrator of Anatomy, and Demonstrator of Practical Surgery, St. Bartholomew's Hospital; Assistant Surgeon to the German Hospital, Dalston; late Hunterian Professor, Royal College of Surgeons, England.

LANDMARKS AND SURFACE MARKINGS OF THE HUMAN
Body. Second Edition, demy 8vo, 25 plates (3 in colour) 5s. nett. [Just published.]

F. R. COWPER REED, M.A., F.G.S.

[See Cambridge Geological Series, page 6.]

H. A. REEVES, F.R.C.S. EDIN.

*Senior Assistant Surgeon and Teacher of Practical Surgery at the London Hospital;
Surgeon to the Royal Orthopædic Hospital.*

BODILY DEFORMITIES AND THEIR TREATMENT: A
Handbook of Practical Orthopædics. With Illustrations, crown 8vo, 8s. 6d.
[LEWIS'S PRACTICAL SERIES].

A. B. RENDLE, M.A. (CANTAB.), B.SC. (LOND.).

[See Cambridge Biological Series, page 5.]

SIDNEY H. REYNOLDS, M.A.

[See Cambridge Biological Series, page 5.]

SAMUEL RIDEAL, D.SC. LOND., F.I.C., F.C.S.

Fellow of University College, London

I.

PRACTICAL ORGANIC CHEMISTRY; The Detection and
Properties of some of the more important Organic Compounds. Second edition,
12mo, 2s. 6d.

II.

PRACTICAL CHEMISTRY FOR MEDICAL STUDENTS, re-
quired at the First Examination of the Conjoint Examining Board in England.
Fcap 8vo, 2s.

J. JAMES RIDGE, M.D.

Medical Officer of Health, Enfield.

ALCOHOL AND PUBLIC HEALTH. Second Edition, crown 8vo, 2s.

W. RIDGEWAY, M.A., &c.

[See Cambridge Biological Series, page 5.]

E. A. RIDSDALE.

Associate of the Royal School of Mines.

COSMIC EVOLUTION; being Speculations on the Origin of our
Environment. Fcap. 8vo, 3s.

SYDNEY RINGER, M.D., F.R.S.

Holme Professor of Clinical Medicine in University College; Physician to University College Hospital,

AND

HARRINGTON SAINSBURY, M.D., F.R.C.P.

Physician to the Royal Free Hospital and the City of London Hospital for Diseases of the Chest, Victoria Park.

A HANDBOOK OF THERAPEUTICS. Thirteenth Edition, thoroughly revised, 8vo, 16s.

SYDNEY RINGER, M.D., F.R.S.

ON THE TEMPERATURE OF THE BODY AS A MEANS
of Diagnosis and Prognosis in Phthisis. Second Edition, small 8vo, 2s. 6d.

FREDERICK T. ROBERTS, M.D., B.SC., F.R.C.P.

Fellow of University College; Emeritus Professor of Medicine and Clinical Medicine at University College; Consulting Physician to University College Hospital; Consulting Physician to Brompton Consumption Hospital, &c.

THE THEORY AND PRACTICE OF MEDICINE. Tenth Edition,
with Illustrations, 2 vols., large 8vo, 26s. nett. [Just published.]

R. LAWTON ROBERTS, M.D. LOND., D.P.H. CAMB., M.R.C.S. ENG.

Honorary Life Member of, and Lecturer and Examiner to, the St. John Ambulance Association; J.P. for County of Denbigh.

I.

ILLUSTRATED LECTURES ON AMBULANCE WORK.

Fifth Edition, copiously Illustrated, crown 8vo, 2s. 6d.

II.

ILLUSTRATED LECTURES ON NURSING AND HYGIENE.

Third Edition, with Illustrations, crown 8vo, 2s. 6d.

H. D. ROLLESTON, M.D., F.R.C.P.

[See Cambridge Biological Series, page 5.]

WILLIAM ROSE, M.B., B.S. LOND., F.R.C.S.

Professor of Surgery in King's College, London, and Surgeon to King's College Hospital.

HARELIP AND CLEFT PALATE. With Illustrations, demy 8vo, 6s.

BERNARD ROTH, F.R.C.S.

Orthopædic Surgeon to the Royal Alexandra Children's Hospital, Brighton, &c.

THE TREATMENT OF LATERAL CURVATURE OF THE
Spine: with Appendix giving an Analysis of 1000 Consecutive Cases treated by
"Posture and Exercise" exclusively (without Mechanical Support). Second
edition, with Photographic and other Illustrations, royal 8vo, 10s. 6d.

A. RUSSELL, M.A., M.I.E.E.

[See Cambridge Physical Series, page 6.]

PROF. E. RUTHERFORD.

[See Cambridge Physical Series, page 6.]

JOHN SAVORY.

Member of the Society of Apothecaries, London.

A COMPENDIUM OF DOMESTIC MEDICINE AND COM-
panion to the Medicine Chest: Intended as a source of easy reference for
Clergymen, Master Mariners, and Travellers; and for Families resident at a
distance from professional assistance. Tenth Edition, sm. 8vo, 5s.

A. C. SEWARD, M.A., F.G.S.

[See Cambridge Biological Series, page 5.]

A. E. SHIPLEY, M.A.,

AND

E. W. MACBRIDE, M.A.

[See Cambridge Biological Series, page 5.]

G. E. SHUTTLEWORTH, B.A., M.D.

Formerly Medical Examiner of Defective Children, School Board for London; late Medical Superintendent, Royal Albert Asylum for Idiots and Imbeciles of the Northern Counties, Lancaster, &c.

MENTALLY-DEFICIENT CHILDREN: THEIR TREATMENT
and Training. Second edition, with Illustrations, crown 8vo, 5s. *nett.*

DAVID SIME, M.D.

RABIES: Its Place Amongst Germ Diseases, and its Origin in the Animal Kingdom. Royal 8vo, 10s. 6d. *nett*.

FRANCIS W. SMITH, M.B., B.S.

THE SALINE WATERS OF LEAMINGTON. Second Edition, with Illustrations, crown 8vo, 1s. *nett*.

E. HUGH SNELL, M.D., B.SC. LOND.

Diplomate in Public Health of the University of Cambridge; Medical Officer of Health to the City of Coventry; late London County Council Medical Officer to the Blackwall Tunnel.

COMPRESSED AIR ILLNESS, OR SO-CALLED CAISSON Disease. With Illustrations, demy 8vo, 10s. 6d.

JOHN KENT SPENDER, M.D. LOND.

Physician to the Royal Mineral Water Hospital, Bath.

THE EARLY SYMPTOMS AND THE EARLY TREATMENT of OSTEO-ARTHRITIS, commonly called Rheumatoid Arthritis, with special reference to the Bath Thermal Waters. Sm. 8vo, 2s. 6d.

LOUIS STARR, M.D.

Physician to the Children's Hospital, Philadelphia, &c.

HYGIENE OF THE NURSERY. Including the General Regimen and Feeding of Infants and Children; Massage, and the Domestic Management of the Ordinary Emergencies of Early Life. Seventh Edition, with Illustrations crown 8vo, 3s. 6d. *[Just ready.]*

JOHN LINDSAY STEVEN, M.D.

Assistant Physician and Pathologist, Glasgow Royal Infirmary; Physician for Out-patients, Royal Hospital for Sick Children, Glasgow, &c.

THE PATHOLOGY OF MEDIASTINAL TUMOURS. With special reference to Diagnosis. With Plates, 8vo, 4s. 6d.

JUKES DE STYRAP, M.R.C.P.I., ETC.

Physician-Extraordinary, late Physician in Ordinary, to the Salop Infirmary; Consulting Physician to the South Salop and Montgomeryshire Infirmaries, etc.

I.

THE YOUNG PRACTITIONER: WITH PRACTICAL HINTS
and Instructive Suggestions, as Subsidiary Aids, for his Guidance on Entering
into Private Practice. Demy 8vo, 7s. 6d. *nett*.

II.

A CODE OF MEDICAL ETHICS: WITH GENERAL AND
Special Rules for the Guidance of the Faculty and the Public in the Complex
Relations of Professional Life. Fourth Edition, demy 8vo, 3s. 6d. *nett*.

III.

MEDICO-CHIRURGICAL TARIFFS. Fifth Edition, revised and en-
larged, fcap. 4to, 2s. *nett*.

IV.

THE YOUNG PRACTITIONER: HIS CODE AND TARIFF.
Being the above three works in one volume. Demy 8vo, 10s. 6d. *nett*.

C. W. SUCKLING, M.D. LOND., M.R.C.P.

*Professor of Materia Medica and Therapeutics at the Queen's College, Physician to the Queen's
Hospital, Birmingham, etc.*

I.

MOVABLE KIDNEY: A CAUSE OF INSANITY, HEADACHE,
Neurasthenia, Insomnia, Mental Failure, and other Disorders of the Nervous
System. A cause also of Dilatation of the Stomach. With Illustrations in Half-
Tone, &c., demy 8vo, cloth, 10s. 6d. *net*.

II.

ON THE DIAGNOSIS OF DISEASES OF THE BRAIN
Spinal Cord, and Nerves. With Illustrations, crown 8vo, 8s. 6d.

III.

ON THE TREATMENT OF DISEASES OF THE NERVOUS
System. Crown 8vo, 7s. 6d.

J. BLAND-SUTTON, F.R.C.S.

*Assistant Surgeon to the Middlesex Hospital; Examiner in Anatomy for the Fellowship to the Royal
College of Surgeons, England.*

LIGAMENTS: THEIR NATURE AND MORPHOLOGY.
Third Edition, with numerous Illustrations, post 8vo, 4s. 6d.

HENRY R. SWANZY, A.M., M.B., F.R.C.S.I.

*Surgeon to the Royal Victoria Eye and Ear Hospital, and Ophthalmic Surgeon to the Adelaide
Hospital, Dublin; Ex-President of the Ophthalmological Society of the United Kingdom.*

A HANDBOOK OF THE DISEASES OF THE EYE AND
their Treatment. Eighth Edition, illustrated with 168 wood-engravings, colour
tests, &c., small 8vo, 12s. 6d.

ALBERT TAYLOR.

Member Royal Sanitary Institute; late Demonstrator to the Students of the Sanitary Institute; Sanitary Inspector, City of Westminster; Late Chief Sanitary Inspector to the Vestry of St. George, Hanover Square, &c.

THE SANITARY INSPECTOR'S HANDBOOK. Fourth Edition, with Illustrations, crown 8vo, 6s.

H. COUPLAND TAYLOR, M.D.

Fellow of the Royal Meteorological Society.

WANDERINGS IN SEARCH OF HEALTH, OR MEDICAL
and Meteorological Notes on Various Foreign Health Resorts. With Illustrations, crown 8vo, 6s.

JOHN W. TAYLOR, F.R.C.S. ENG.

Professor of Gynæcology in the University of Birmingham; Senior In-patient Surgeon to the Birmingham and Midland Hospital for Women; Consulting Surgeon to the Wolverhampton Hospital for Women; Consulting Gynæcological Surgeon to the Birmingham Skin and Lock Hospital, &c.

EXTRA-UTERINE PREGNANCY. A Clinical and Operative Study. With Illustrations, demy 8vo, 7s. 6d.

J. J. THOMSON, D.SC., LL.D., F.R.S.

[See Cambridge Physical Series, page 6.]

HERBERT TILLEY, M.D., B.S. LOND., F.R.C.S. ENG.

Surgeon to the Throat Hospital, Golden Square; Lecturer on Diseases of the Nose and Throat, London Post-Graduate College and Polyclinic.

PURULENT NASAL DISCHARGES, their Diagnosis and Treatment. Second Edition, with Illustrations, crown 8vo, 4s. *nett*.

M. TUCHMANN, M.R.C.S. ENG., M.D. WURZBURG.

Formerly Surgeon to Out-Patients, German Hospital, Dalston.

THE EXPLORATION OF THE URETHRA AND BLADDER.
With 26 Illustrations, demy 8vo, 5s.

A. DUNBAR WALKER, M.D., C.M.

THE PARENT'S MEDICAL NOTE BOOK. Oblong post 8vo, cloth, 1s. 6d.

E. W. AINLEY WALKER, M.A., D.M. (OXON.).

Fellow and Praelector of University College, Oxford; Late Gordon Lecturer in Experimental Pathology at Guy's Hospital; formerly Radcliffe Travelling Fellow in the University of Oxford, &c.

THE GENERAL PATHOLOGY OF INFLAMMATION, INfection, and Fever, being the Gordon Lectures for 1902. Crown 8vo, 4s. 6d. *nett.*

H. MARSHALL WARD, SC.D., F.R.S.

[See Cambridge Biological Series, page 5.]

W. WYNN WESTCOTT, M.B.

H.M.'s Coroner for North-East London.

SUICIDE; its History, Literature, Jurisprudence, and Prevention. Crown 8vo, 6s.

FRANK J. WETHERED, M.D.

Medical Registrar to the Middlesex Hospital, and Demonstrator of Practical Medicine in the Middlesex Hospital Medical School; late Assistant Physician to the City of London Chest Hospital, Victoria Park.

MEDICAL MICROSCOPY. A Guide to the Use of the Microscope in Medical Practice. With Illustrations, crown 8vo, 9s.
[LEWIS'S PRACTICAL SERIES].

W. C. D. WHETHAM, M.A.

[See Cambridge Physical Series, page 6.]

L. R. WILBERFORCE, M.A.

AND

T. C. FITZPATRICK, M.A.

Demonstrators at the Cavendish Laboratory, Cambridge.

A LABORATORY NOTE-BOOK OF ELEMENTARY PRACTICAL Physics. I. MECHANICS AND HYDROSTATICS. II. HEAT AND OPTICS. III. MAGNETISM AND ELECTRICITY. Quarto, paper covers, 1s. *each.*

SIR JOHN WILLIAMS, BART., M.D., F.R.C.P.

Consulting Physician to University College Hospital; Physician Accoucheur to H.R.H. Princess Beatrice, &c.

CANCER OF THE UTERUS: Being the Harveian Lectures for 1886. Illustrated with Lithographic Plates, royal 8vo, 10s. 6d.

W. WILLIAMS, M.A., M.D., D.P.H. (OXON.).

Medical Officer of Health to the Glamorgan County Council; Lecturer in Public Health to the University College of South Wales and Monmouthshire, Cardiff; Examiner in State Medicine to the University of London, &c.

DEATHS IN CHILDBED: A Preventable Mortality, being the Milroy Lectures for 1904. Demy 8vo, 2s. 6d. *nett.*

J. C. WILLIS, M.A.

[See Cambridge Biological Series, page 5.]

E. T. WILSON, M.B. OXON., F.R.C.P. LOND.

Physician to the Cheltenham General Hospital; Associate Metropolitan Association of Medical Officers of Health.

DISINFECTANTS AND ANTISEPTICS: HOW TO USE THEM.
40th Thousand. In Packets of one doz. price 1s., by post 1s. 1d.
[Thoroughly revised.]

BERTRAM C. A. WINDLE, F.R.S., SC.D., M.D., M.A. DUBL.

President, Queen's College, Cork; Examiner in Anatomy, Royal College of Physicians, London; formerly Professor of Anatomy in the University of Birmingham; sometime Examiner in Anatomy in the Universities of Cambridge, Aberdeen, and Durham.

A HANDBOOK OF SURFACE ANATOMY AND LANDMARKS.
Third Edition, Illustrated with plain and coloured figures, post 8vo, 4s. *nett.*

EDWARD WOAKES, M.D. LOND.

Senior Aural Surgeon, London Hospital; Lecturer on Diseases of the Ear, London Hospital Medical College.

ON DEAFNESS, GIDDINESS AND NOISES IN THE HEAD.
Fourth Edition, Part i., with Illustrations, 8vo, 10s. 6d.

HENRY WOODS, B.A., F.G.S.

[See Cambridge Biological Series, page 5.]

A. S. WOODWARD, M.A.

[See Cambridge Biological Series, page 5.]

Lewis's Diet Charts.

Price 5s. per packet of 100 charts (assorted) post free.

A suggestive set of Diet Tables for the use of Physicians, for handing to patients after consultation, modified to suit individual requirements, for Albuminuria, Anæmia and Debility, Constipation, Diabetes, Diarrhœa, Dyspepsia, Eczema, Fevers, Gall Stones, Gout and Gravel, Heart Disease (chronic), Nervous Diseases, Obesity, Phthisis, Rheumatism (chronic), and Blank Chart for other diseases.

A special leaflet on the Diet and Management of Infants is sold separately, price 7s. 6d. per 100, or 1s. per dozen, post free.

Lewis's Handy Temperature Chart.

25s. per 1000, 14s. per 500, 3s. 6d. per 100, 2s. per 50, 1s. per 20, carriage free.

Arranged for three weeks, and specially ruled on back for recording observations on Urine.

Lewis's Four-Hour Temperature Chart.

25s. per 1000, 14s. per 500, 3s. 6d. per 100, 2s. per 50, 1s. per 20, carriage free.

This form has been drawn up to meet the requirements of a chart on which the temperature and other observations can be recorded at intervals of four hours. They will be found most convenient in hospital and private practice. Each chart will last a week.

Lewis's Blood Pressure and Pulse Chart.

25s. per 1000; 14s. per 500; 3s. 6d. per 100; 2s. per 50; 1s. per 20, carriage free.

Lewis's Hæmatological Chart.

A new Chart designed for use in Clinical Research, by E. R. TURTON, M.D.
50s. per 1000, 28s. per 500, 15s. per 250, 7s. per 100, or 1s. per dozen, carriage free.

Clinical Chart for Temperature Observations, etc.

Arranged by W. RIGDEN, M.R.C.S. 50s. per 1000, 28s. per 500, 15s. per 250, 7s. per 100, or 1s. per dozen, carriage free.

Each Chart is arranged for four weeks, and is ruled at the back for making notes of Cases. They are convenient in size, and are suitable both for hospital and private practice.

Lewis's Nursing Chart.

25s. per 1000, 14s. per 500, 3s. 6d. per 100, 2s. per 50, or 1s. per 20, post free.

This Chart affords a ready method of recording the progress of the case from day to day. Printed on both sides.

* * Boards to hold any of the above Charts, price 1s.

Lewis's Clinical Chart, specially designed for use with the Visiting

List. This Temperature Chart is arranged for four weeks and measures 6 X 3 inches. 20s. per 1000, 11s. 6d. per 500, 2s. 6d. per 100, 6d. per dozen, post free.

Chart for Recording the Examination of Urine.

40s. per 1000; 25s. per 500; 15s. per 250; 7s. 6d. per 100; 1s. per 10.

This Chart is designed for the use of Medical Men, Analysts, and others making examinations of the Urine of patients and affords a very ready and convenient method of recording the results of the examination.

LEWIS'S PRACTICAL SERIES.

Under this title a Series of Monographs is published, embracing the various branches of Medicine and Surgery. The volumes are written by well known Hospital Physicians and Surgeons, recognised as authorities in the subjects of which they treat. The works are of a THOROUGHLY PRACTICAL nature, calculated to meet the requirements of the practitioner and student and to present the most recent information in a compact form.

A HANDBOOK OF BACTERIOLOGICAL DIAGNOSIS FOR PRACTITIONERS (including Instructions for the Clinical Examination of the Blood). By W. D'ESTE EMERY, M.D., B.Sc. Lond., Assistant Bacteriologist to the Laboratories of the Royal Colleges of Physicians and Surgeons, London, &c. With 2 Coloured Plates and 33 Illustrations, crown 8vo, 5s. 6d.

DISEASES OF THE NERVOUS SYSTEM: A Handbook for Students and Practitioners. By CHARLES E. BEEVOR, M.D., LOND., F.R.C.P., Physician to the National Hospital for the Paralysed and Epileptic, the Great Northern Central Hospital, and the National Orthopædic Hospital. With Illustrations, crown 8vo, 10s. 6d.

THE TREATMENT OF PULMONARY CONSUMPTION. By VINCENT D. HARRIS, M.D. LOND., F.R.C.P., Physician to the City of London Hospital for Diseases of the Chest, Victoria Park, &c., and E. CLIFFORD BEALE, M.A., M.B. CANTAB., F.R.C.P., Physician to the City of London Hospital for Diseases of the Chest, Victoria Park, &c. Crown 8vo, 10s. 6d.

THE SURGICAL DISEASES OF CHILDREN AND THEIR TREATMENT BY Modern Methods. By D'ARCY POWER, M.A., M.B. Oxon., F.R.C.S. Eng., Surgeon to St. Bartholomew's Hospital, &c. With Illustrations, crown 8vo, 10s. 6d.

DISEASES OF THE NOSE AND THROAT. By F. de HAVILLAND HALL, M.D., F.R.C.P. Lond., Physician to the Westminster Hospital, and HERBERT TILLEY, M.D., B.S. Lond., F.R.C.S. Eng., Surgeon to the Throat Hospital, Golden Square, &c. Second edition, with two coloured plates and 80 illustrations, crown 8vo, 10s. 6d.

PUBLIC HEALTH LABORATORY WORK. By HENRY R. KENWOOD, M.B., D.P.H., F.C.S., Professor of Hygiene and Public Health, University College, &c. Third Edition. (Part VII. contributed by W. G. SAVAGE, M.D., &c.). With Illustrations, cr. 8vo, 10s. 6d.

MEDICAL MICROSCOPY: A Guide to the use of the Microscope in Medical Practice. By FRANK J. WETHERED, M.D., M.R.C.P., Demonstrator of Practical Medicine in the Middlesex Hospital Medical School, &c. With Illustrations, crown 8vo, 9s.

MEDICAL ELECTRICITY: A Practical Handbook for Students and Practitioners. By H. LEWIS JONES, M.A., M.D., F.R.C.P. Fourth edition, with 168 Illustrations, demy 8vo, 12s. 6d. nett.

HYGIENE AND PUBLIC HEALTH. By LOUIS PARKES, M.D., D.P.H. LOND. UNIV., Fellow of the Royal Sanitary Institute, and HENRY R. KENWOOD, M.B., D.P.H., F.C.S., Professor of Hygiene and Public Health, University College. Second Edition, with 88 Illustrations, cr. 8vo, 12s.

MANUAL OF OPHTHALMIC PRACTICE. By C. HIGGENS, F.R.C.S., Ophthalmic Surgeon to Guy's Hospital; Lecturer on Ophthalmology at Guy's Hospital Medical School. Second Edition, revised and edited by A. W. ORMOND, F.R.C.S.E., &c. With Illustrations, cr. 8vo, 7s. 6d.

A PRACTICAL TEXTBOOK OF THE DISEASES OF WOMEN. By ARTHUR H. N. LEWERS, M.D. Lond., F.R.C.P. Lond., Senior Obstetric Physician to the London Hospital, etc. Sixth Edition, with Illustrations, crown 8vo, 10s. 6d.

ANÆSTHETICS: Their Uses and Administration. By DUDLEY W. BUXTON, M.D., B.S., M.R.C.P., Administrator of Anæsthetics and Lecturer in University College Hospital, &c. Fourth Edition, with Illustrations, crown 8vo. [Nearly ready.]

ON FEVERS: Their History, Etiology, Diagnosis, Prognosis, and Treatment. By ALEXANDER COLLIE, M.D. Aberd., M.R.C.P. Illustrated with Coloured Plates, crown 8vo, 8s. 6d.

HANDBOOK OF DISEASES OF THE EAR: For the Use of Students and Practitioners. By URBAN PRITCHARD, M.D. Edin., F.R.C.S. Eng., Professor of Aural Surgery at King's College, London. Fourth Edition, with Illustrations, crown 8vo. [In preparation.]

A PRACTICAL TREATISE ON DISEASES OF THE KIDNEYS AND Urinary Derangements. By C. H. RALFE, M.A., M.D., F.R.C.P., Assistant Physician to the London Hospital, &c. With Illustrations, cr. 8vo, 10s. 6d.

DENTAL SURGERY FOR MEDICAL PRACTITIONERS AND STUDENTS of Medicine. By ASHLEY W. BARRETT, M.B. Lond., M.R.C.S., L.D.S., Consulting Dental Surgeon to the London Hospital. Fourth edition, with Illustrations, cr. 8vo, 3s. 6d.

PRACTICAL DEFORMITIES AND THEIR TREATMENT. A Handbook of Practical Orthopædics. By H. A. REEVES, F.R.C.S. Edin., Senior Assistant Surgeon at the London Hospital, etc. With Illustrations, cr. 8vo, 8s. 6d.

THE NEW SYDENHAM SOCIETY'S PUBLICATIONS.

President :—W. OSLER, M.D., LL.D., F.R.S.

Honorary Secretary :—JONATHAN HUTCHINSON, ESQ., F.R.S.

Treasurer :—HENRY POWER, ESQ., F.R.C.S.

Acting Secretary.—A. E. RUSSELL, M.D., 9 Wimpole Street, W.

ANNUAL SUBSCRIPTION, ONE GUINEA.

The Society is now issuing an important "Atlas of Clinical Medicine, Surgery, and Pathology," designed to form a pictorial guide to diagnosis. A volume of Selected Monographs, or a translation of some important Continental work, will be issued from time to time.

Amongst the works issued are Limbeck's "Pathology of the Blood," Helferich "On Fractures and Dislocations," Laveran's "Paludism," Pozzi's "Gynecology," Spiegelberg's "Midwifery," works by Charcot, Duchenne, Begbie, Billroth, Graves, Koch, Hebra, Guttman, and a valuable and exhaustive "Lexicon of Medicine and the Allied Sciences," just completed.

All further information will be sent on application to the Acting Secretary, or to the Agent,
Mr. Lewis.

PERIODICAL WORKS PUBLISHED BY H. K. LEWIS.

THE BRITISH JOURNAL OF DERMATOLOGY. Under the direction of H. G. Brooke, H. Radcliffe-Crocker, T. Colcott Fox, J. Galloway, E. Graham Little, Sir Stephen Mackenzie, Malcolm Morris, J. J. Pringle, J. H. Sequeira, A. Shillitoe, E. Stainer, J. Herbert Stowers, Arthur Whitfield; Edited by J. M. H. MacLeod. Published monthly, 1s. Annual Subscription, 12s. post free.

THE GLASGOW MEDICAL JOURNAL. Edited by John Lindsay Steven, M.D., and T. K. Monro, M.D. Published Monthly. Annual Subscription, 20s., post free. Single numbers, 2s. each.

LIVERPOOL MEDICO-CHIRURGICAL JOURNAL, including the Proceedings of the Liverpool Medical Institution. Published twice yearly, 3s. 6d. each number.

NORTH LONDON OR UNIVERSITY COLLEGE HOSPITAL REPORTS, SURGICAL CASES. 1901, 8vo, 3s. 6d. *nett*.

THE THERAPEUTIC GAZETTE. A Monthly Journal, devoted to the Science of Pharmacology, and to the introduction of New Therapeutic Agents. Edited by Dr. H. A. Hare and Dr. E. Martin. Annual Subscription, 10s., post free.

MIDDLESEX HOSPITAL, REPORTS OF THE MEDICAL, SURGICAL, AND PATHOLOGICAL REGISTRARS. Demy 8vo, 2s. 6d. *nett*. each volume.

* * Mr. LEWIS is in constant communication with the leading publishing firms in America, and has transactions with them for the sale of his publications in that country. Advantageous arrangements are made in the interests of Authors for the publishing of their works in the United States.

Mr. LEWIS's publications can be procured of all Booksellers in any part of the world.

